

Progressive Pulmonary Fibrosis: Where Are We Now?

<https://doi.org/10.4046/trd.2023.0119>
 ISSN: 1738-3536(Print)/
 2005-6184(Online)
 Tuberc Respir Dis 2024;87:123-133

Hyung Koo Kang, M.D.¹ and Jin Woo Song, M.D., Ph.D.²

¹Division of Pulmonary and Critical Care Medicine, Department of Internal Medicine, Inje University Ilsan Paik Hospital, Inje University College of Medicine, Goyang, ²Department of Pulmonology and Critical Care Medicine, Asan Medical Center, University of Ulsan College of Medicine, Seoul, Republic of Korea

Copyright © 2024 The Korean Academy of Tuberculosis and Respiratory Diseases

Address for correspondence
Jin Woo Song, M.D., Ph.D.
 Department of Pulmonology and Critical Care Medicine, Asan Medical Center, University of Ulsan College of Medicine, 88 Olympic-ro 43-gil, Songpa-gu, Seoul 05505, Republic of Korea
Phone 82-2-3010-3993
Fax 82-2-3010-6968
E-mail jwsongasan@gmail.com
Received Aug. 12, 2023
Revised Nov. 14, 2023
Accepted Dec. 4, 2023
Published online Dec. 18, 2023



© It is identical to the Creative Commons Attribution Non-Commercial License (<http://creativecommons.org/licenses/by-nc/4.0/>).



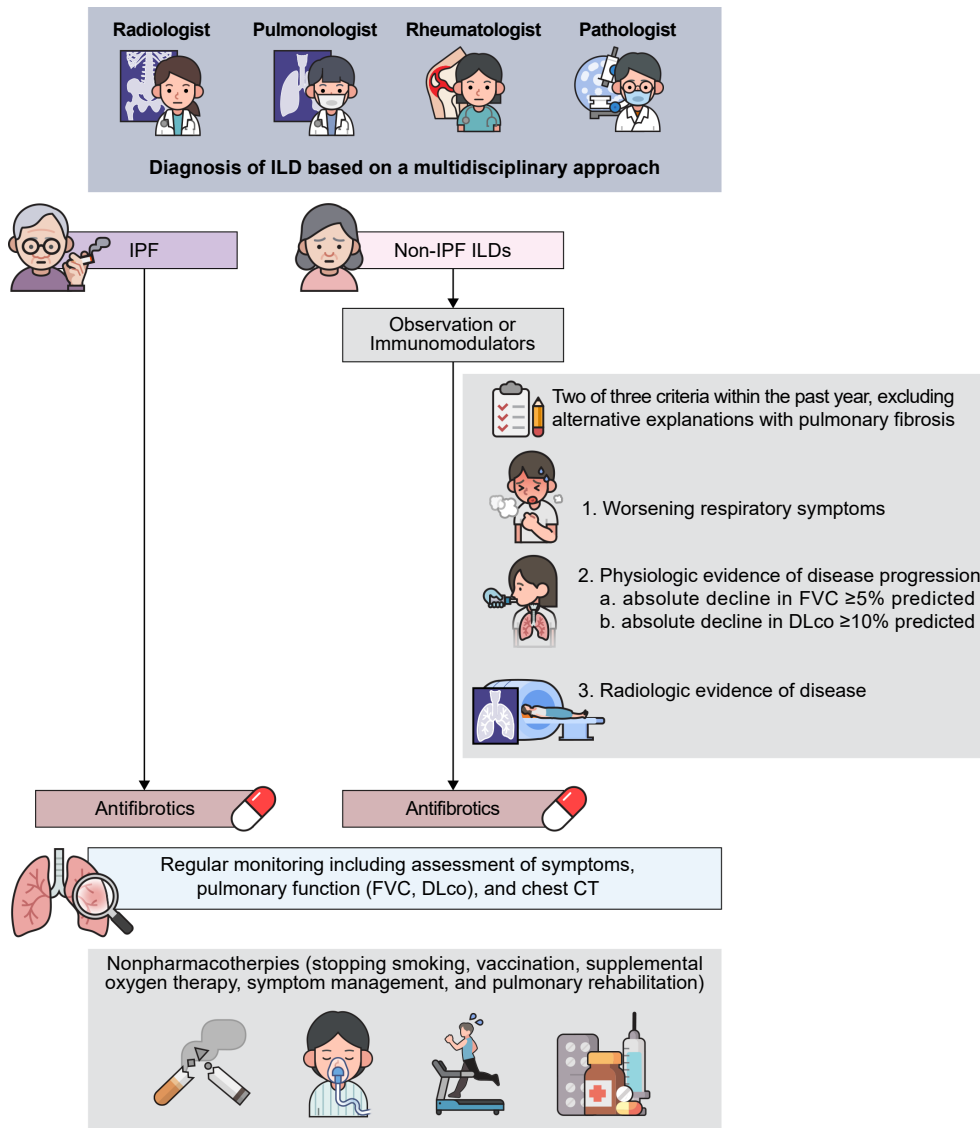

Abstract

Interstitial lung diseases (ILDs) are a diverse collection of lung disorders sharing similar features, such as inflammation and fibrosis. The diagnosis and management of ILD require a multidisciplinary approach using clinical, radiological, and pathological evaluation. Progressive pulmonary fibrosis (PPF) is a distinct form of progressive and fibrotic disease, occurring in ILD cases other than in idiopathic pulmonary fibrosis (IPF). It is defined based on clinical symptoms, lung function, and chest imaging, regardless of the underlying condition. The progression to PPF must be monitored through a combination of pulmonary function tests (forced vital capacity [FVC] and diffusing capacity of the lung for carbon monoxide), an assessment of symptoms, and computed tomography scans, with regular follow-up. Although the precise mechanisms of PPF remain unclear, there is evidence of shared pathogenetic mechanisms with IPF, contributing to similar disease behavior and worse prognosis compared to non-PPF ILD. Pharmacological treatment of PPF includes immunomodulatory agents to reduce inflammation and the use of antifibrotics to target progressive fibrosis. Nintedanib, a known antifibrotic agent, was found to be effective in slowing IPF progression and reducing the annual rate of decline in FVC among patients with PPF compared to placebos. Nonpharmacological treatment, including pulmonary rehabilitation, supplemental oxygen therapy, and vaccination, also play important roles in the management of PPF, leading to comprehensive care for patients with ILD. Although there is currently no cure for PPF, there are treatments that can help slow the progression of the disease and improve quality of life.

Keywords: Progressive Pulmonary Fibrosis; Interstitial Lung Disease; Diagnosis; Treatment

Introduction

Interstitial lung disease (ILD) is a group of >200 heterogeneous lung disorders that are classified together based on shared clinical, radiographic, and pathological features¹⁻³. Despite the heterogeneity of this group of diseases, they also show commonalities in terms of pathophysiology, including inflammation and fibrosis in the lung parenchyma⁴. These disorders typically present with progressive dyspnea, a restrictive abnormality with impaired diffusing capacity on physiologic testing, and diffuse bilateral infiltrates on chest imaging¹. The diagnostic and management decisions of ILD are based on a multidisciplinary approach that includes clinical, radiographical, and pathological findings^{2,5}.

Idiopathic pulmonary fibrosis (IPF) is a chronic progressive fibrosing ILD (PF-ILD) of unknown cause that occurs primarily in older adults⁶ and is characterized by a usual interstitial pneumonia (UIP) pattern on chest computed tomography (CT) or histopathology⁶. The natural history of IPF usually shows an insidious decline in lung function resulting in progression to respi-

ratory failure and death on average within approximately 3 to 5 years after the initial diagnosis⁷. Compared to IPF, some non-IPF ILDs are managed more effectively with immunosuppressive therapy and have relatively less severe outcomes^{5,6}. However, regardless of the initial diagnosis, a number of ILDs other than IPF manifest as progressive pulmonary fibrosis (PPF) with common pathogenetic mechanisms and disease behavior similar to IPF^{7,8}. In this review, we aim to summarize the current literature on PPF in various ILDs, with a focus on the diagnostic process, clinical significance, and managements.

Definitions of PPF

Fibrosing ILD refers to a group of lung disorders characterized by the presence of fibrosis or scarring within the lung parenchyma⁹. The diagnosis typically involves a combination of clinical evaluation, imaging tests, pulmonary function tests, and occasionally a lung biopsy⁷. Among ILDs other than IPF, PPF refers to an ILD that exhibits radiological signs of fibrosis and demonstrates

evidence of progression over time⁷. Approximately 13% to 40% of non-IPF fibrosing ILDs are expected to progress within 2 years, even if they are managed appropriately⁹.

According to the official American Thoracic Society (ATS)/European Respiratory Society (ERS)/Japan Respiratory Society (JRS)/Asociación Latinoamericana de Tórax (ALAT) clinical practice guideline⁷, PPF is defined as when at least two of the following three criteria have occurred within the past year with no alternative explanation in patients with ILD of known or unknown etiology other than IPF, which has radiological evidence of pulmonary fibrosis:

- (1) Worsening respiratory symptoms
- (2) Physiological evidence of disease progression within 1 year of follow-up (either of the following):
 - a. Absolute decline in forced vital capacity (FVC) $\geq 5\%$ predicted.
 - b. Absolute decline in diffusing capacity of lung for carbon monoxide (DLco) (corrected hemoglobin) $\geq 10\%$ predicted.
- (3) Radiological evidence of disease progression (one or more of the following):
 - a. Increased extent or severity of traction bronchiectasis and bronchiolectasis.
 - b. New ground-glass opacity with traction bronchiectasis.
 - c. New fine reticulation.
 - d. Increased extent or coarseness of reticular abnormality.
 - e. New or increased honeycombing.
 - f. Increased lobar volume loss.

Previous studies defined this progressive phenotype ILD using term “PF-ILD”¹⁰⁻¹². The criteria for assessing progression were not significantly different across studies, but they varied in the timeframe, ranging from 6 months to 2 years, and the evaluation methods also differed slightly, with some focusing solely on pulmonary function and others considering a combination of imaging and clinical symptoms¹⁰⁻¹². The guideline was based on previous studies to define PPF, and it used the term “PPF” instead of “PF-ILD” because disease progression is the result of PPF beyond the interstitial space in the lung parenchyma, resulting in a clinical course similar IPF⁷.

PPF is not a specific disease. Its definition is based on clinical symptoms, lung function, and chest imaging, regardless of the underlying condition. Therefore, when ILDs are diagnosed, the progression to PPF must be monitored through a combination of pulmonary function tests, including a consistent decline in FVC

and DLco, assessment of symptoms, and CT scans, with regular follow-up.

Pathogenesis of PPF

The pathogenetic mechanisms of PPF are not yet fully understood, but it has been suggested that some mechanisms involved in IPF could also play a role in the development of progressive fibrosis in non-IPF ILDs¹³. The combination of genetic, environmental, and host factors in IPF can initiate an immunoinflammatory response or lead to the hyperactivation of resident cells, such as epithelial or endothelial cells¹³. Following repetitive injury to alveolar or endothelial cells, as well as immune activation and inflammation, fibroblasts can be activated by profibrotic cytokines^{4,13}. This activation triggers their proliferation and differentiation into myofibroblasts, leading to the excessive secretion of extracellular matrix (ECM) proteins and lung remodeling^{6,13}. Consequently, antifibrotic drugs may be effective in slowing the decline of lung function in patients with IPF, but antiinflammatory drugs have not been shown to be effective^{14,15}.

In contrast to IPF, in some patients with non-IPF ILDs, the fibrotic response may be halted spontaneously through endogenous regulatory mechanisms after antigen removal or with immunomodulatory treatment^{4,13}. This is because fibrosis in these conditions can be driven by inflammation¹³. However, progressive fibrotic phenotypes are characterized by the accumulation of ECM and lung remodeling, which are maintained by self-progression and activation loops¹³. The UIP pattern can be seen in non-IPF ILDs, such as connective tissue disease (CTD)-associated ILD (CTD-ILD) and hypersensitivity pneumonitis (HP), and is associated with a progressive disease course similar to that of IPF¹⁶.

ILDs Associated with PPF

Table 1 summarizes ILDs that can manifest as PPF. Although IPF is a prototype of PF-ILD, it is excluded from the definition of PPF. The reported incidence of various ILD subtype exhibited significant heterogeneity¹⁷. In a nationwide epidemiologic study for 11,347 non-IPF ILDs demonstrated that 52% were unclassifiable idiopathic interstitial pneumonia (IIP) and 46% were autoimmune disease, with half of the latter having PPF¹⁸.

Idiopathic nonspecific interstitial pneumonia (iNSIP) presents with bilateral ground-glass and irregular reticular opacities with traction bronchiectasis on high-resolution CT⁵. In 32% of patients with iNSIP, this may progress to a UIP-like pattern with honeycomb-

Table 1. Interstitial lung diseases associated with progressive pulmonary fibrosis

Disease
Idiopathic interstitial pneumonia
Idiopathic nonspecific interstitial pneumonia
Fibrosing cryptogenic organizing pneumonia
Acute interstitial pneumonia
Idiopathic pleuroparenchymal fibroelastosis
Unclassifiable IIPs
Connective tissue disease-associated ILD
Systemic sclerosis-associated ILD
Rheumatoid arthritis-associated ILD
Myositis-associated ILD
Mixed connective tissue disease-associated ILD
Sjögren's syndrome-associated ILD
Systemic lupus erythematosus-associated ILD
Vasculitis-associated ILD
Exposure-related ILD
Hypersensitivity pneumonitis
Occupational ILD (asbestosis, silicosis, pneumoconiosis, or others)
Drug-induced ILD
Langerhans cell histiocytosis
Sarcoidosis

IIP: idiopathic interstitial pneumonia; ILD: interstitial lung disease.

ing on chest CT^{4,7,16}. Fibrosing cryptogenic organizing pneumonia (COP) is a rare entity with a similar clinical and histological appearance to COP but with variable amounts of fibrosis¹⁹. Acute interstitial pneumonia is characterized by diffuse interstitial fibrosis, and if it progresses, it can result in the distortion of bronchovascular bundles and traction bronchiectasis⁵. Idiopathic pleuroparenchymal fibroelastosis (iPPFE) is a rare condition that is characterized by fibrosis affecting the pleura and subpleural parenchyma, primarily in the upper lobes, with progression seen in 60% of patients^{5,20}. Unclassifiable IIPs, which represent combined or overlapping patterns of IIPs, were associated with disease progression in 40% of patients²¹.

ILD can be a feature of several vasculitides and CTDs, including systemic sclerosis (SSc), rheumatoid arthritis (RA), myositis, mixed connective tissue disease (MCTD), Sjögren's syndrome (SS), and systemic lupus erythematosus (SLE). ILD affects 40% to 50% of patients with CTD²², in whom the dysregulation of the

immune system leads to the release of profibrotic cytokines, chemokines, and growth factors by inflammatory cells. These factors then stimulate fibroblast proliferation and differentiation to myofibroblasts, leading to the formation of fibrosis¹³. The prevalence of PPF in CTD-ILDs was reported to be 32% in SSc-ILD, 40% in RA-ILD, 6% in myositis, 15% in MCTD, 24% in SS-ILD, and 24% in SLE-ILD^{4,22}. Pulmonary fibrosis with vasculitis was also reported to progress in 35% of cases²³.

HP is an immunologically mediated lung disease resulting from exposure, and persistent exposure plays a role in the development of fibrosis¹³. Fibrotic HP is known to progress in 21% of patients⁴. Occupational and drug-induced ILDs occur as a result of exposure to certain substances in the workplace or to drugs, leading to inflammation and eventual fibrosis of the lung interstitium^{24,25}. Advanced forms of occupational ILDs may have a similar clinical presentation to diffuse interstitial fibrosis²⁵. Although drug-induced ILD rarely has the UIP pattern, it may present with progressive fibrosis^{4,24}.

Langerhans cell histiocytosis (LCH) is a group of disorders characterized by the infiltration of tissues by large numbers of Langerhans cells. Overall, 30% to 40% of patients with LCH show persistent symptoms of variable severity with the conversion of radiological nodules into thick-walled and then thin-walled cysts that remain stable over time²⁶. End-stage fibrosis is an uncommon manifestation of LCH, and only a minority of patients with LCH progress to this stage²⁷. Sarcoidosis is a granulomatous inflammatory disorder of unknown etiology. Fibrosis can arise from chronic granulomatous inflammation, and there is an estimated occurrence of significant progressive fibrosis in approximately 5% of patients with pulmonary sarcoidosis^{7,27}.

Risk Factors and Outcomes

Several cohort studies investigating patients with fibrosing ILD have identified risk factors associated with PPF (Table 2)²⁸⁻³². A prospective cohort of 2,746 patients with fibrotic ILD revealed that 47% of 2,028 patients with non-IPF fibrosing ILDs experienced disease progression within 2 years²⁸. Age, male sex, current smoking, fibrotic HP, time to diagnosis ≥ 12 months, dyspnea at the onset of the disease, weight loss, velcro crackles, and lower lung functions (including FVC and DLco) were reported to be risk factors associated with PPF among non-IPF fibrosing ILDs^{28,31,32}.

Many serum biomarkers have been suggested for monitoring the early identification of PPF. A systematic review and meta-analysis of 43 studies showed that the

Table 2. Cohort studies of PPF

Study characteristic	Prospective cohort		Retrospective observational cohort		
	CARE-PF ²⁸	Japan ²⁹	PROGRESS study ³⁰	Korea ³¹	Eastern Siberia ³²
Total number of non-IPF ILDs	2,028	447	617	396	88
Progressive phenotype	948 (47)	119 (27)	168 (27)	135 (34)	46 (52)
Underlying clinical diagnosis					
CTD-ILD	902 (44)	178 (40)	77 (47)	268 (68)	32 (36)
Fibrotic HP	216 (11)	23 (5)	14 (8)	52 (13)	20 (23)
Unclassifiable IIP	550 (27)	214 (48)	52 (31)	NA	5 (6)
Idiopathic NSIP	22 (1)	20 (4)	12 (7)	76 (19)	15 (17)
Sarcoidosis	92 (5)	0	3 (2)	NA	6 (7)
Other	246 (12)	PPFE: 12 (3)	8 (5)	NA	10 (11)
Prevalence of PPF*					
CTD-ILD	402 (59)	48 (27)	NA	86 (32)	13 (41)
Fibrotic HP	125 (58)	8 (35)	NA	29 (21)	16 (80)
Unclassifiable ILD	281 (51)	52 (24)	NA	NA	3 (60)
Idiopathic NSIP	9 (41)	3 (15)	NA	20 (15)	5 (33)
Sarcoidosis	29 (32)	NA	NA	NA	3 (50)
Other	102 (41)	PPFE: 12 (67)	NA	NA	6 (60)
Risk factors of PPF	Increasing age, male sex, a history of GERD, baseline FVC <70% predicted, DLco <75% predicted	Age, male sex, FVC, DLco	NA	Fibrotic HP, lower FVC	Velcro crackles, time to diagnosis ≥12 mo, dyspnea at the onset of the disease, weight loss, age ≥65 yr, male sex, current smoking
Factors associated with mortality	NA	Age, male sex, FVC, DLco	Relative FVC decline ≥10% in the previous 24 mo, age ≥50 yr, unclassifiable ILD or IIP or HP	Age, UIP-like pattern, lower DLco	NA

Values are presented as number (%).

*Percentage was calculated based on the total number of each ILD.
 PPF: progressive pulmonary fibrosis; IPF: idiopathic pulmonary fibrosis; ILD: interstitial lung disease; CTD: connective tissue disease; HP: hypersensitivity pneumonitis; IIP: idiopathic interstitial pneumonia; NA: not available; NSIP: nonspecific interstitial pneumonia; PPFE: pleuroparenchymal fibroelastosis; GERD: gastroesophageal reflux disease; FVC: forced vital capacity; DLco: diffusing capacity of lung for carbon monoxide; UIP: usual interstitial pneumonia.

Krebs von den Lungen 6 levels in progressive ILD group was 325.98 U/mL higher than that in the non-progressive ILD group³³. Also, a separate systematic review that included 13 studies demonstrated a significant association between peripheral blood monocyte counts and disease progression in ILD patients (hazard ratio [HR], 1.83; 95% confidence interval [CI], 1.40 to 2.39; $p < 0.001$)³⁴. Moreover, recent investigations have demonstrated that many of the serum biomarkers, matrix metalloproteinase-7 (MMP-7), chemokine ligand-18 (CCL18), surfactant-protein A (SP-A), surfactant-protein D (SP-D), and interleukin-6 (IL-6), are associated with an increased risk of PPF³⁵. However, as validation in prospective studies has not been achieved, recommending these biomarkers for early identification of PPF remains challenging, and they may be recommended following further research in the future.

PPF has a worse prognosis, similar to IPF²⁹⁻³¹. A retrospective observational cohort study of 397 patients with IPF and 447 with non-IPF ILD showed that both IPF and PPF were independent predictors of transplant-free survival, and there was no difference in transplant-free survival between PPF and IPF (HR, 1.12; 95% CI, 0.85 to 1.48; $p = 0.42$)²⁹. Patients with PPF had a 91% and 68% transplant-free survival rate at 1 and 3 years, respectively, which was not significantly different compared with patients with IPF³⁶. Additionally, the rate of decline in FVC was similar in patients with PPF and IPF, with a mean annual decline of -192.9 mL/year in patients with PPF and -221.0 mL/year in patients with IPF³⁷. Cohort studies showed that older age, male sex, lung function (including FVC and DLco), and a UIP-like pattern on chest imaging were associated with mortality or transplant-free survival in patients with PPF²⁹⁻³¹.

Management

1. Pharmacotherapies

1) Antifibrotics

Antifibrotics have been shown to be beneficial in slowing IPF disease progression in numerous studies, and they have been used as the standard treatment of patients with IPF for several years³⁸. Based on the clinical and pathophysiological similarities between IPF and PPF, researchers have investigated the role of these antifibrotics in patients with PPF, which yielded meaningful results.

Nintedanib is a tyrosine kinase inhibitor that targets multiple growth factor receptors, including vascular endothelial growth factor, fibroblast growth factor, and platelet-derived growth factor receptor⁶. In a ran-

domized controlled trial (Nintedanib in Progressive Fibrosing Interstitial Lung Diseases [INBUILD]) involving patients with PPF ($n = 664$), nintedanib significantly reduced the annual rate of decline in FVC in the participants compared to the placebo, with a mean difference of -128.2 mL/year¹⁰. In the *post hoc* analysis using data from the whole study period of the INBUILD trial, nintedanib was associated with a reduction in ILD progression (HR, 0.66; 95% CI, 0.53 to 0.83; $p = 0.0003$ [predicted absolute decline in FVC $\geq 10\%$ or death]) (HR, 0.67; 95% CI, 0.46 to 0.98; $p = 0.04$ [acute exacerbation of ILD or death])³⁹. In addition, the effect of nintedanib on reducing the FVC decline rate was not influenced by immunomodulators, which are a mainstay of treatment for non-IPF ILD⁴⁰. Therefore, according to the ATS guideline, nintedanib is recommended for the treatment of PPF in patients who have failed standard management⁷.

Pirfenidone is an antifibrotic that exhibits various anti-inflammatory and antifibrotic effects, including inhibition of collagen synthesis, downregulation of transforming growth factor beta, and tumor necrosis factor alpha, and suppression of fibroblast proliferation⁶. In a randomized controlled phase 2 trial of pirfenidone in 253 patients with unclassifiable PPF, the planned statistical model could not be applied to the primary endpoint data, but results for key secondary endpoints showed that 24-week of pirfenidone treatment slows disease progression compared to the placebo in patients with unclassifiable PPF, with a mean difference of 95.3 mL¹¹. In a separate randomized controlled phase 2b trial (Restrictive versus Liberal Fluid Therapy for Major Abdominal Surgery [RELIEF]) of pirfenidone in 127 patients with PPF, there was no statistically significant difference in the decline of FVC between the pirfenidone and placebo groups due to the premature study termination¹². However, in a systematic review of two randomized phase 2 trials, pirfenidone was associated with a statistically significant reduction in the mean changes in FVC, with -100 mL/24 wk⁴¹. The ATS guideline recommended further research into the efficacy, effectiveness, and safety of pirfenidone in PPF⁷.

2) Immunomodulators

Immunomodulators are the cornerstone for treating patients with non-IPF ILDs due to the role of inflammation in the pathogenesis. Excess trigger in a predisposed host can lead to more and prolonged inflammation and abnormal repair response, which can lead to fibrosis⁴². Therefore, in contrast to IPF, immunomodulators may have a role by reducing inflammation and potentially slowing down the progression of the fibrotic response

in non-IPF ILD by modulating the immune response.

Classification of ILDs is still essential for guiding the decision of initial treatment. In non-IPF ILDs, immunomodulators such as corticosteroids, mycophenolate mofetil (MMF), azathioprine, methotrexate, cyclophosphamide, and rituximab are commonly used⁴³. Corticosteroids are often used as the first-line treatment for ILD because of their antiinflammatory and immunosuppressive effects. Sarcoidosis, COP, nonfibrotic HP, and eosinophilic pneumonia generally exhibit favorable responses to corticosteroid treatment⁴⁴⁻⁴⁶. A retrospective study of fibrotic HP in 144 patients with the majority of patients having ILD without extensive fibrosis demonstrated that corticosteroids improved survival and slowed fibrotic progression⁴⁷. Some studies have also shown that the combination of corticosteroids with other agents can lead to improvements in pulmonary functions among patients with SSc-ILD^{48,49}.

MMF is considered the most widely used first-line steroid-sparing agent for fibrosing ILD because it is generally effective, well-tolerated, and less toxic than cyclophosphamide. A cohort study of patients with CTD-ILD showed that MMF was associated with stable or improved lung function over a median follow-up period of 2.5 years⁵⁰. In patients with SSc-ILD, although both MMF and cyclophosphamide treatments resulted in significant improvements in lung function, MMF is preferred because of its better tolerability and lower toxicity⁵¹. In patients with fibrotic HP, patients treated with MMF or azathioprine also had a significant improvement in DLco and reduced prednisone requirement⁵².

Azathioprine has demonstrated effective stabilization or improvement in CTD-ILD, including SSc-ILD^{53,54}. Additionally, in sarcoidosis, azathioprine is often used as the second-line therapy⁴³. Furthermore, a retrospective study in patients treated with azathioprine showed significant improvement in FVC for fibrotic HP⁵⁵. Methotrexate is an effective second-line therapy as steroid-sparing agents in sarcoidosis⁵⁶. Cyclophosphamide may have a beneficial effect for patients who have rapidly progressive disease or have progressed despite corticosteroids. It is also considered a second-line immunomodulator in CTD-ILD and iNSIP^{51,57}. Rituximab has been shown to be effective in progressive CTD-ILD^{58,59}. A randomized controlled phase 3 trial (Rituximab and mycophenolate mofetil combination in patients with interstitial lung disease [EVER-ILD]) in patients with CTD-ILD or IIP and a nonspecific interstitial pneumonia (NSIP) pattern showed that combination of rituximab and MMF was superior to MMP alone⁶⁰. Moreover, rituximab is effective as a rescue therapy for

fibrosing ILD that is refractory to treatment, and ongoing trials are exploring its potential in severe and progressive NSIP^{43,61}.

The humanized monoclonal antibody tocilizumab, used for the treatment of early scleroderma, demonstrated a slower decline in FVC over 48 weeks compared to the control group in two randomized controlled trials^{62,63}. A retrospective study also demonstrated that tocilizumab has a potential positive effect on stabilizing lung involvement in patients with RA-ILD⁶⁴. In addition, other immunomodulators that may have biologic activity against ILDs include tofacitinib, leflunomide, abatacept, tacrolimus, and intravenous immunoglobulin⁶¹. Since there are currently no randomized trials on this, the data supporting the use of these immunomodulators for treating ILD is confined to case series, resulting in restricted confidence.

2. Nonpharmacotherapies

Symptom management, pulmonary rehabilitation, and preventive strategies are all essential aspects of care for patients with ILD. Although there have been recent advances in the pharmacotherapy of ILD, many patients still have limited treatment options⁷. Nonpharmacologic approaches are important for improving quality of life and reducing the symptoms of ILD⁶¹. Stopping smoking is essential for patients with PPF, as smoking is a risk factor for PPF³². Patients should receive influenzal, pneumococcal, and other age-appropriate vaccines.

Supplemental oxygen therapy should be recommended for patients with ILD who have resting or exercise-induced hypoxemia⁶⁵. Ambulatory oxygen therapy can improve quality of life, endurance, and exercise performance, and can also help reduce anxiety and depression, which are often associated with chronic lung disease^{61,66}. It can also improve the effectiveness of pulmonary rehabilitation by alleviating dyspnea on exertion and hypoxemia during the rehabilitation process⁶⁷.

Pulmonary rehabilitation may lead to significant benefits in patients with PPF. Pulmonary rehabilitation is a comprehensive intervention that includes education, exercise training, and behavior change, designed to improve the physical and psychological condition⁶⁸. A Cochrane review of patients with ILD showed that those who underwent pulmonary rehabilitation were able to walk further, improve their maximum exercise capacity, and report less shortness of breath and improved quality of life for 2 to 6 months, compared to those who did not⁶⁹. However, there were no significant differences in long-term effects, including survival⁶⁹. A recent retrospective international cohort study found

that patients with fibrosing ILD who demonstrated improvement in physical performance during pulmonary rehabilitation had better survival compared with those without improvement⁷⁰. Although pulmonary rehabilitation has implemented aerobic training combined with strength training as the main intervention in many studies⁷¹, further investigation is required to identify optimal exercise training regimens, educational topics, and intervention tailored to the complex needs of people with PPF.

Lung transplantation can be a life-extending treatment option for patients with advanced PPF⁷². The International Society of Heart and Lung Transplantation (ISHLT) guidelines recommended lung transplantation for patients with advanced lung disease that is not responding to medical therapy, who are at high (>50%) risk of death from lung disease, and who have a high (>80%) likelihood of surviving at least 5 years after lung transplantation⁷³. While IPF is the most common indication for lung transplantation, PPFs, such as NSIP, CTD-ILD, LCH, occupational ILD, iPPFE, fibrotic HP, and sarcoidosis, have also been considered for transplantation⁷². In patients who underwent transplantation for end-stage ILD, older age and fibrotic NSIP were associated with a less favorable posttransplant survival. CTD-ILD showed posttransplant survival similar to IPF^{74,75}. However, because these studies were retrospective and limited by selection bias, ISHLT considers CTD to be a risk factor for poorer outcomes and recommends screening for extrapulmonary disease in collaboration with a multidisciplinary team^{72,73}. A retrospective study also revealed that two out of 11 patients who underwent lung transplantation with CTD-ILD experienced possible CTD flares during the follow-up period⁷⁴. This is why the consideration of risk of flare-ups of underlying systemic inflammatory disease is also important in the context of lung transplantation in patients with CTD-ILD.

Conclusion

PPF is PF-ILDs other than IPF, with a poor prognosis (similar to IPF). As ILD can present as PPF, progression to PPF should be monitored through a combination of pulmonary function tests, symptom assessment, and CT scans, with regular follow-up. Although there is currently no known cure for PPF, there are treatments that can help slow the progression of the disease and improve quality of life. Continued research is needed to better understand PPF and develop more effective treatments.

Authors' Contributions

Conceptualization: Song JW. Methodology: all authors. Formal analysis: all authors. Software: all authors. Validation: all authors. Investigation: all authors. Writing - original draft preparation: Kang HK. Writing - review and editing: all authors. Approval of final manuscript: all authors.

Conflicts of Interest

No potential conflict of interest relevant to this article was reported.

Funding

This study was supported by grants from the Basic Science Research Program (NRF-2022R1A2B5B02001602) and the Bio & Medical Technology Development Program (NRF-2022M3A9E4082647) of the National Research Foundation of Korea (NRF) funded by the Ministry of Science & ICT, Republic of Korea, as well as by grants from the National Institute of Health research project (2021ER120701) and the Korea Environment Industry & Technology Institute through the Core Technology Development Project for Environmental Diseases Prevention and Management Program funded by the Korea Ministry of the Environment (RS-2022-KE002197), Republic of Korea.

References

1. American Thoracic Society; European Respiratory Society. American Thoracic Society/European Respiratory Society International Multidisciplinary Consensus Classification of the Idiopathic Interstitial Pneumonias: this joint statement of the American Thoracic Society (ATS), and the European Respiratory Society (ERS) was adopted by the ATS board of directors, June 2001 and by the ERS Executive Committee, June 2001. *Am J Respir Crit Care Med* 2002;165:277-304.
2. Bradley B, Branley HM, Egan JJ, Greaves MS, Hansell DM, Harrison NK, et al. Interstitial lung disease guideline: the British Thoracic Society in collaboration with the Thoracic Society of Australia and New Zealand and the Irish Thoracic Society. *Thorax* 2008;63 Suppl 5:v1-58.
3. Park SW, Baek AR, Lee HL, Jeong SW, Yang SH, Kim YH, et al. Korean guidelines for diagnosis and management of interstitial lung diseases: Part 1. Introduction. *Tuberc Respir Dis (Seoul)* 2019;82:269-76.
4. Wijsenbeek M, Cottin V. Spectrum of fibrotic lung diseases. *N Engl J Med* 2020;383:958-68.

5. Travis WD, Costabel U, Hansell DM, King TE Jr, Lynch DA, Nicholson AG, et al. An official American Thoracic Society/European Respiratory Society statement: update of the international multidisciplinary classification of the idiopathic interstitial pneumonias. *Am J Respir Crit Care Med* 2013;188:733-48.
6. Lederer DJ, Martinez FJ. Idiopathic pulmonary fibrosis. *N Engl J Med* 2018;378:1811-23.
7. Raghu G, Remy-Jardin M, Richeldi L, Thomson CC, Inoue Y, Johkoh T, et al. Idiopathic pulmonary fibrosis (an update) and progressive pulmonary fibrosis in adults: an official ATS/ERS/JRS/ALAT clinical practice guideline. *Am J Respir Crit Care Med* 2022;205:e18-47.
8. Wells AU, Brown KK, Flaherty KR, Kolb M, Thannickal VJ; IPF Consensus Working Group. What's in a name?: that which we call IPF, by any other name would act the same. *Eur Respir J* 2018;51:1800692.
9. Rajan SK, Cottin V, Dhar R, Danoff S, Flaherty KR, Brown KK, et al. Progressive pulmonary fibrosis: an expert group consensus statement. *Eur Respir J* 2023;61:2103187.
10. Flaherty KR, Wells AU, Cottin V, Devaraj A, Walsh SLF, Inoue Y, et al. Nintedanib in progressive fibrosing interstitial lung diseases. *N Engl J Med* 2019;381:1718-27.
11. Maher TM, Corte TJ, Fischer A, Kreuter M, Lederer DJ, Molina-Molina M, et al. Pirfenidone in patients with unclassifiable progressive fibrosing interstitial lung disease: a double-blind, randomised, placebo-controlled, phase 2 trial. *Lancet Respir Med* 2020;8:147-57.
12. Behr J, Prasse A, Kreuter M, Johow J, Rabe KF, Bonella F, et al. Pirfenidone in patients with progressive fibrotic interstitial lung diseases other than idiopathic pulmonary fibrosis (RELIEF): a double-blind, randomised, placebo-controlled, phase 2b trial. *Lancet Respir Med* 2021;9:476-86.
13. Selman M, Pardo A. When things go wrong: exploring possible mechanisms driving the progressive fibrosis phenotype in interstitial lung diseases. *Eur Respir J* 2021;58:2004507.
14. Richeldi L, Cottin V, du Bois RM, Selman M, Kimura T, Bailes Z, et al. Nintedanib in patients with idiopathic pulmonary fibrosis: combined evidence from the TOMORROW and INPULSIS trials. *Respir Med* 2016;113:74-9.
15. Idiopathic Pulmonary Fibrosis Clinical Research Network; Raghu G, Anstrom KJ, King TE Jr, Lasky JA, Martinez FJ. Prednisone, azathioprine, and N-acetylcysteine for pulmonary fibrosis. *N Engl J Med* 2012;366:1968-77.
16. Renzoni EA, Poletti V, Mackintosh JA. Disease pathology in fibrotic interstitial lung disease: is it all about usual interstitial pneumonia? *Lancet* 2021;398:1437-49.
17. Shah Gupta R, Koteci A, Morgan A, George PM, Quint JK. Incidence and prevalence of interstitial lung diseases worldwide: a systematic literature review. *BMJ Open Respir Res* 2023;10:e001291.
18. Joung KI, Park H, Park S, Shin JY, Kim YH. Nationwide epidemiologic study for fibrosing interstitial lung disease (F-ILD) in South Korea: a population-based study. *BMC Pulm Med* 2023;23:98.
19. Chandra D, Maini R, Hershberger DM. Cryptogenic organizing pneumonia. In: *StatPearls*. Treasure Island: StatPearls Publishing; 2023 [cited 2023 Dec 19]. Available from: <https://www.ncbi.nlm.nih.gov/books/NBK507874>.
20. Cottin V, Si-Mohamed S, Diesler R, Bonniaud P, Valenzuela C. Pleuroparenchymal fibroelastosis. *Curr Opin Pulm Med* 2022;28:432-40.
21. Ryerson CJ, Urbania TH, Richeldi L, Mooney JJ, Lee JS, Jones KD, et al. Prevalence and prognosis of unclassifiable interstitial lung disease. *Eur Respir J* 2013;42:750-7.
22. Yoo H, Hino T, Hwang J, Franks TJ, Han J, Im Y, et al. Connective tissue disease-related interstitial lung disease (CTD-ILD) and interstitial lung abnormality (ILA): evolving concept of CT findings, pathology and management. *Eur J Radiol Open* 2022;9:100419.
23. Comarmond C, Crestani B, Tazi A, Hervier B, Adam-Marchand S, Nunes H, et al. Pulmonary fibrosis in antineutrophil cytoplasmic antibodies (ANCA)-associated vasculitis: a series of 49 patients and review of the literature. *Medicine (Baltimore)* 2014;93:340-9.
24. Skeoch S, Weatherley N, Swift AJ, Oldroyd A, Johns C, Hayton C, et al. Drug-induced interstitial lung disease: a systematic review. *J Clin Med* 2018;7:356.
25. Litow FK, Petsonk EL, Bohnker BK, Brodtkin CA, Cowl CT, Guidotti TL, et al. Occupational interstitial lung diseases. *J Occup Environ Med* 2015;57:1250-4.
26. Tazi A. Adult pulmonary Langerhans' cell histiocytosis. *Eur Respir J* 2006;27:1272-85.
27. Larsen BT, Smith ML, Elicker BM, Fernandez JM, de Morvil GA, Pereira CA, et al. Diagnostic approach to advanced fibrotic interstitial lung disease: bringing together clinical, radiologic, and histologic clues. *Arch Pathol Lab Med* 2017;141:901-15.
28. Hambly N, Farooqi MM, Dvorkin-Gheva A, Donohoe K, Garlick K, Scallan C, et al. Prevalence and characteristics of progressive fibrosing interstitial lung disease in a prospective registry. *Eur Respir J* 2022;60:2102571.
29. Takei R, Brown KK, Yamano Y, Kataoka K, Yokoyama T, Matsuda T, et al. Prevalence and prognosis of chronic fibrosing interstitial lung diseases with a progressive phenotype. *Respirology* 2022;27:333-40.
30. Nasser M, Larrieu S, Si-Mohamed S, Ahmad K, Bousset L, Brevet M, et al. Progressive fibrosing interstitial lung disease: a clinical cohort (the PROGRESS study). *Eur Respir J* 2021;57:2002718.
31. Kwon BS, Choe J, Chae EJ, Hwang HS, Kim YG, Song JW. Progressive fibrosing interstitial lung disease: prevalence

- and clinical outcome. *Respir Res* 2021;22:282.
32. Nashatyreva MS, Trofimenko IN, Chernyak BA, Avdeev SN. Pulmonary fibrosis and progressive pulmonary fibrosis in a prospective registry of interstitial lung diseases in Eastern Siberia. *Life (Basel)* 2023;13:212.
 33. Zhang T, Shen P, Duan C, Gao L. KL-6 as an immunological biomarker predicts the severity, progression, acute exacerbation, and poor outcomes of interstitial lung disease: a systematic review and meta-analysis. *Front Immunol* 2021;12:745233.
 34. Min B, Grant-Orser A, Johannson KA. Peripheral blood monocyte count and outcomes in patients with interstitial lung disease: a systematic review and meta-analysis. *Eur Respir Rev* 2023;32:230072.
 35. Inoue Y, Kaner RJ, Guiot J, Maher TM, Tomassetti S, Moiseev S, et al. Diagnostic and prognostic biomarkers for chronic fibrosing interstitial lung diseases with a progressive phenotype. *Chest* 2020;158:646-59.
 36. Khor YH, Farooqi M, Hambly N, Kolb M, Ryerson CJ; Austin ILD Registry and CARE-PF Investigators. Patient characteristics and survival for progressive pulmonary fibrosis using different definitions. *Am J Respir Crit Care Med* 2023;207:102-5.
 37. Brown KK, Martinez FJ, Walsh SL, Thannickal VJ, Prasse A, Schlenker-Herceg R, et al. The natural history of progressive fibrosing interstitial lung diseases. *Eur Respir J* 2020;55:2000085.
 38. Raghu G, Rochwerg B, Zhang Y, Garcia CA, Azuma A, Behr J, et al. An official ATS/ERS/JRS/ALAT clinical practice guideline: treatment of idiopathic pulmonary fibrosis: an update of the 2011 clinical practice guideline. *Am J Respir Crit Care Med* 2015;192:e3-19.
 39. Flaherty KR, Wells AU, Cottin V, Devaraj A, Inoue Y, Richeldi L, et al. Nintedanib in progressive interstitial lung diseases: data from the whole INBUILD trial. *Eur Respir J* 2022;59:2004538.
 40. Cottin V, Richeldi L, Rosas I, Otaola M, Song JW, Tomassetti S, et al. Nintedanib and immunomodulatory therapies in progressive fibrosing interstitial lung diseases. *Respir Res* 2021;22:84.
 41. Ghazipura M, Mammen MJ, Bissell BD, Macrea M, Herman DD, Hon SM, et al. Pirfenidone in progressive pulmonary fibrosis: a systematic review and meta-analysis. *Ann Am Thorac Soc* 2022;19:1030-9.
 42. Kolb MR, Flaherty KR. The justification for the progressive fibrotic phenotype. *Curr Opin Pulm Med* 2021;27:363-7.
 43. van den Bosch L, Luppi F, Ferrara G, Mura M. Immunomodulatory treatment of interstitial lung disease. *Ther Adv Respir Dis* 2022;16:17534666221117002.
 44. Baughman RP, Valeyre D, Korsten P, Mathioudakis AG, Wuyts WA, Wells A, et al. ERS clinical practice guidelines on treatment of sarcoidosis. *Eur Respir J* 2021;58:2004079.
 45. Hamblin M, Prosch H, Vasakova M. Diagnosis, course and management of hypersensitivity pneumonitis. *Eur Respir Rev* 2022;31:210169.
 46. King TE Jr, Lee JS. Cryptogenic organizing pneumonia. *N Engl J Med* 2022;386:1058-69.
 47. Ejima M, Okamoto T, Suzuki T, Anzai T, Takahashi K, Miyazaki Y. Efficacy of treatment with corticosteroids for fibrotic hypersensitivity pneumonitis: a propensity score-matched cohort analysis. *BMC Pulm Med* 2021;21:243.
 48. Vanthuyne M, Blockmans D, Westhovens R, Roufosse F, Cogan E, Coche E, et al. A pilot study of mycophenolate mofetil combined to intravenous methylprednisolone pulses and oral low-dose glucocorticoids in severe early systemic sclerosis. *Clin Exp Rheumatol* 2007;25:287-92.
 49. Griffiths B, Miles S, Moss H, Robertson R, Veale D, Emery P. Systemic sclerosis and interstitial lung disease: a pilot study using pulse intravenous methylprednisolone and cyclophosphamide to assess the effect on high resolution computed tomography scan and lung function. *J Rheumatol* 2002;29:2371-8.
 50. Fischer A, Brown KK, Du Bois RM, Frankel SK, Cosgrove GP, Fernandez-Perez ER, et al. Mycophenolate mofetil improves lung function in connective tissue disease-associated interstitial lung disease. *J Rheumatol* 2013;40:640-6.
 51. Tashkin DP, Roth MD, Clements PJ, Furst DE, Khanna D, Kleerup EC, et al. Mycophenolate mofetil versus oral cyclophosphamide in scleroderma-related interstitial lung disease (SLS II): a randomised controlled, double-blind, parallel group trial. *Lancet Respir Med* 2016;4:708-19.
 52. Fiddler CA, Simler N, Thillai M, Parfrey H. Use of mycophenolate mofetil and azathioprine for the treatment of chronic hypersensitivity pneumonitis: a single-centre experience. *Clin Respir J* 2019;13:791-4.
 53. Boerner EB, Cuyas M, Theegarten D, Ohshimo S, Costabel U, Bonella F. Azathioprine for connective tissue disease-associated interstitial lung disease. *Respiration* 2020;99:628-36.
 54. Hoyles RK, Ellis RW, Wellsbury J, Lees B, Newlands P, Goh NS, et al. A multicenter, prospective, randomized, double-blind, placebo-controlled trial of corticosteroids and intravenous cyclophosphamide followed by oral azathioprine for the treatment of pulmonary fibrosis in scleroderma. *Arthritis Rheum* 2006;54:3962-70.
 55. Terras Alexandre A, Martins N, Raimundo S, Melo N, Catetano Mota P, Novais E Bastos H, et al. Impact of azathioprine use in chronic hypersensitivity pneumonitis patients. *Pulm Pharmacol Ther* 2020;60:101878.
 56. Vorselaars AD, Wuyts WA, Vorselaars VM, Zanen P, De-neer VH, Veltkamp M, et al. Methotrexate vs azathioprine

- in second-line therapy of sarcoidosis. *Chest* 2013;144:805-12.
57. Corte TJ, Ellis R, Renzoni EA, Hansell DM, Nicholson AG, du Bois RM, et al. Use of intravenous cyclophosphamide in known or suspected, advanced non-specific interstitial pneumonia. *Sarcoidosis Vasc Diffuse Lung Dis* 2009;26:132-8.
 58. Duarte AC, Cordeiro A, Fernandes BM, Bernardes M, Martins P, Cordeiro I, et al. Rituximab in connective tissue disease-associated interstitial lung disease. *Clin Rheumatol* 2019;38:2001-9.
 59. Maher TM, Tudor VA, Saunders P, Gibbons MA, Fletcher SV, Denton CP, et al. Rituximab versus intravenous cyclophosphamide in patients with connective tissue disease-associated interstitial lung disease in the UK (RECITAL): a double-blind, double-dummy, randomised, controlled, phase 2b trial. *Lancet Respir Med* 2023;11:45-54.
 60. Mankikian J, Caille A, Reynaud-Gaubert M, Agier MS, Bermudez J, Bonniaud P, et al. Rituximab and mycophenolate mofetil combination in patients with interstitial lung disease (EVER-ILD): a double-blind, randomised, placebo-controlled trial. *Eur Respir J* 2023;61:2202071.
 61. Johannson KA, Chaudhuri N, Adegunsoye A, Wolters PJ. Treatment of fibrotic interstitial lung disease: current approaches and future directions. *Lancet* 2021;398:1450-60.
 62. Khanna D, Lin CJ, Furst DE, Goldin J, Kim G, Kuwana M, et al. Tocilizumab in systemic sclerosis: a randomised, double-blind, placebo-controlled, phase 3 trial. *Lancet Respir Med* 2020;8:963-74.
 63. Khanna D, Denton CP, Jahreis A, van Laar JM, Frech TM, Anderson ME, et al. Safety and efficacy of subcutaneous tocilizumab in adults with systemic sclerosis (faSScinate): a phase 2, randomised, controlled trial. *Lancet* 2016;387:2630-40.
 64. Manfredi A, Cassone G, Furini F, Gremese E, Venerito V, Atzeni F, et al. Tocilizumab therapy in rheumatoid arthritis with interstitial lung disease: a multicentre retrospective study. *Intern Med J* 2020;50:1085-90.
 65. Jacobs SS, Krishnan JA, Lederer DJ, Ghazipura M, Hosain T, Tan AM, et al. Home oxygen therapy for adults with chronic lung disease: an official American Thoracic Society clinical practice guideline. *Am J Respir Crit Care Med* 2020;202:e121-41.
 66. Johannson KA, Pendharkar SR, Mathison K, Fell CD, Guenette JA, Kalluri M, et al. Supplemental oxygen in interstitial lung disease: an art in need of science. *Ann Am Thorac Soc* 2017;14:1373-7.
 67. Bolton CE, Bevan-Smith EF, Blakey JD, Crowe P, Elkin SL, Garrod R, et al. British Thoracic Society guideline on pulmonary rehabilitation in adults. *Thorax* 2013;68 Suppl 2:ii1-30.
 68. Spruit MA, Singh SJ, Garvey C, ZuWallack R, Nici L, Rochester C, et al. An official American Thoracic Society/European Respiratory Society statement: key concepts and advances in pulmonary rehabilitation. *Am J Respir Crit Care Med* 2013;188:e13-64.
 69. Dowman L, Hill CJ, May A, Holland AE. Pulmonary rehabilitation for interstitial lung disease. *Cochrane Database Syst Rev* 2021;2:CD006322.
 70. Guler SA, Hur SA, Stickland MK, Brun P, Bovet L, Holland AE, et al. Survival after inpatient or outpatient pulmonary rehabilitation in patients with fibrotic interstitial lung disease: a multicentre retrospective cohort study. *Thorax* 2022;77:589-95.
 71. Mendes RG, Castello-Simoes V, Trimer R, Garcia-Araujo AS, Goncalves Da Silva AL, Dixit S, et al. Exercise-based pulmonary rehabilitation for interstitial lung diseases: a review of components, prescription, efficacy, and safety. *Front Rehabil Sci* 2021;2:744102.
 72. Kapnadak SG, Raghu G. Lung transplantation for interstitial lung disease. *Eur Respir Rev* 2021;30:210017.
 73. Leard LE, Holm AM, Valapour M, Glanville AR, Attawar S, Aversa M, et al. Consensus document for the selection of lung transplant candidates: an update from the International Society for Heart and Lung Transplantation. *J Heart Lung Transplant* 2021;40:1349-79.
 74. Park JE, Kim SY, Song JH, Kim YS, Chang J, Lee JG, et al. Comparison of short-term outcomes for connective tissue disease-related interstitial lung disease and idiopathic pulmonary fibrosis after lung transplantation. *J Thorac Dis* 2018;10:1538-47.
 75. Yazdani A, Singer LG, Strand V, Gelber AC, Williams L, Mittoo S. Survival and quality of life in rheumatoid arthritis-associated interstitial lung disease after lung transplantation. *J Heart Lung Transplant* 2014;33:514-20.