

# **Exercise-induced rhabdomyolysis with** acute kidney injury complicated by posterior reversible encephalopathy syndrome: a case report

### Su Min Kim, Yoo Jin Lee, Chang Min Heo, Si Hyung Park, Kang Min Park, Jung Hae Ko, Bong Soo Park, Yang Wook Kim

Departments of Internal Medicine, Inje University Haeundae Paik Hospital, Inje University College of Medicine, Busan, Korea

Posterior reversible encephalopathy syndrome (PRES) is a rare condition manifested by inflammation in certain areas of the brain. Rhabdomyolysis with acute kidney injury (AKI) complicated by PRES is rarely reported. A 26-year-old female presented with neurological symptoms, high blood pressure, and AKI. Her symptoms improved with blood pressure control, anticonvulsant drug medications, and renal replacement therapy. This case demonstrates that PRES should be considered in the differential diagnosis of patients who have rhabdomyolysis with AKI accompanied by neurological symptoms, including headaches and convulsions.

Key words: Rhabdomyolysis; Acute kidney injury; Posterior reversible encephalopathy syndrome

Posterior reversible encephalopathy syndrome (PRES) is an uncommon radiological condition characterized by headaches, altered mental status, seizures, visual problems, and typical magnetic resonance imaging (MRI) findings of posterior cerebral white-matter edema.<sup>1</sup>

Several medical conditions have been associated with PRES, including hypertension, immunosuppressive and cytotoxic drug administration, acute kidney injury (AKI), massive blood transfusion, mitochondrial disorders, trauma, eclampsia, thrombotic thrombocytopenic purpura, porphyria, polyarteritis nodosa vasculitis, sepsis, and systemic lupus erythematosus.<sup>2</sup> Except for those who were taken immunosuppressive medication, the majority of patients displayed a reversible alteration along with blood pressure control.<sup>1,3</sup> Patients prescribed such drugs show convulsions and visual disturbance when the blood pressure increases above the value at admission, but their symptoms improve after taking BP-lowering drugs.

### Copyright © 2022 The Korean Society of Clinical Neurophysiology

This is an Open Access article distributed under the terms of the Creative Commons Attribution Non-Commercial License (http:// creativecommons.org/licenses/by-nc/4.0) which permits unrestricted non-commercial use, distribution, and reproduction in any medium, provided the original work is properly cited.

Received: July 20, 2022 Revised: September 13, 2022 Accepted: September 14, 2022

ACN

**NEUROPHYSIOLOGY** 

ANNALS OF **CLINICAL** 

#### Correspondence to

#### Yoo Jin Lee

Departments of Internal Medicine, Inje University Haeundae Paik Hospital, Inje University College of Medicine, 875 Haeun-daero, Haeundae-gu, Busan 48108, Korea Tel: +82-51-797-3324 Fax: +82-51-797-3282 E-mail: inasahan@naver.com

### ORCID

Su Min Kim https://orcid.org/0000-0002-7048-3365 Yoo Jin Lee https://orcid.org/0000-0003-2799-6242 **Chang Min Heo** https://orcid.org/0000-0001-8697-7151 Si Hyung Park https://orcid.org/0000-0002-6782-5299 Kang Min Park https://orcid.org/0000-0002-4229-7741 Jung Hae Ko https://orcid.org/0000-0002-0029-6847 **Bong Soo Park** https://orcid.org/0000-0001-8999-386X Yang Wook Kim https://orcid.org/0000-0001-9676-5320

### http://www.e-acn.org

pISSN 2508-691X eISSN 2508-6960

# ACN

Rhabdomyolysis is a sickness characterized by muscular necrosis and the release of intracellular muscle components into the bloodstream, and can have diverse causes such as a

# Table 1. Findings of peripheral blood tests of the patient at the time of admission

LAB	Patient	RR
WBC	11.98 × 10 <sup>9</sup> /L	4.0-10.0
Hb	13.2 g/dL	12.0-16.0
PLT	319,000/mm <sup>3</sup>	140-440
Cr	10.7 mg/dL	0.5-0.9
BUN	102.2 mg/dL	6.0-20.0
Ca	7.7 mg/dL	8.6-10.0
IP	8.3 mg/dL	2.5-4.5
AST	285 U/L	0-32
Bicarbonate	14.4 mmol/L	22.0-26.0
ALT	248 U/L	0-33
Total bilirubin	0.28 mg/dL	0-1.2
СРК	9,147 U/L	20-180
CK-MB	28 µg/L	0.6-6.3
Tn-I	3.1 µg/L	0-11.6
LDH	601 U/L	0-250
Na	127 mmol/L	136-145
К	3.9 mmol/L	3.5-5.1
Cl	88 mmol/L	98-107

LAB, laboratory test; RR, relative risk; WBC, white blood cell; Hb, hemoglobin; PLT, platelet; BUN, blood urea nitrogen; IP, inorganic phosphate; AST, aspartate aminotransferase; ALT, alanine aminotransferase; CPK, creatine phosphokinase; CK-MB, creatine kinase MB; Tn-I, troponin I; LDH, lactate dehydrogenase. crush injury, medications, strenuous exercise, infection, and heat stroke.<sup>4</sup> Damaged skeletal muscle breaks down rapidly in rhabdomyolysis, and some of the resulting products (e.g., the protein myoglobin) are harmful to the kidney and may lead to kidney failure. In rare cases dialysis may be needed to help the kidneys filter waste products while the patient recovers.

PRES may occur infrequently in rhabdomyolysis with AKI, and there are rare reports in the literature of rhabdomyolysis caused by influenza A, leptospirosis, and exercise.<sup>5-7</sup> There are four previously reported cases of exercise-induced rhabdomyolysis with AKI complicated by PRES.<sup>7</sup> PRES in rhabdomyolysis patients is rare in Korea. We report a rare case of PRES in a patient with AKI and exercise-induced rhabdomyolysis.

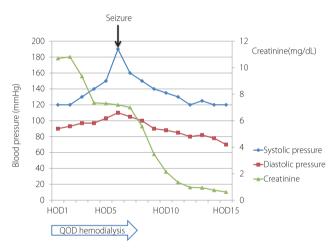

Fig. 1. Blood pressure and creatinine level changes during hospitalization. HOD, hospital of day; QOD, every other day.

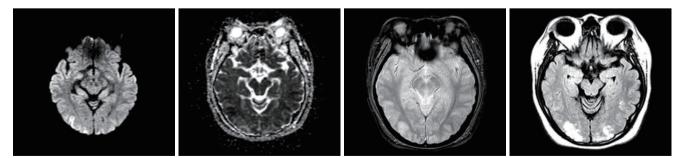

Fig. 2. Initial diffusion-weighted magnetic resonance imaging of the brain showed increased fluid-attenuated inversion-recovery signals at the bilateral occipital lobes and bilateral posterior parietal lobes.

# CASE

A 26-year-old female with no underlying illness visited the emergency room with nausea, general weakness for 4 days, and decreased urine volume for the past week. She had been on a diet and exercising for a few months, eating only one meal a day and walking every day for about 5 hours. At admission her BP was 136/86 mmHg, pulse rate was 98 bpm, body temperature was 36.8°C, and respiration rate was 20 breaths/min. She appeared ill, but did not have generalized edema.

A physical examination revealed no abdominal or costovertebral angle tenderness, or other unusual findings. Her cardiovascular and respiratory systems were normal, and no neurological abnormalities were observed. The findings of peripheral blood tests performed at the time of admission are presented in Table 1. These blood tests revealed AKI due

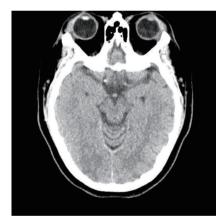

Fig. 3. Initial brain computed tomography revealed subarachnoid hemorrhage at the right frontoparietal sulci.

to rhabdomyolysis. Her oliguria, pulmonary edema, and uremic symptoms worsened, and she underwent emergency hemodialysis, after which her pulmonary edema, electrolyte disturbance, and metabolic acidosis improved. On the 6th day of hospitalization she experienced a severe headache, visual disturbance, high BP, and a seizure (Fig. 1). Brain computed tomography (CT) and diffusion MRI led to a diagnosis of PRES with subarachnoid hemorrhage (SAH) (Figs. 2, 3).

She was admitted to the intensive care unit and managed with BP control, anticonvulsant drug medications, and renal replacement therapy. After these treatments her neurological symptoms and AKI improved. The lesion had improved in the follow-up MRI performed 1 week later (Fig. 4). On the 15th day of admission her creatinine level normalized (0.76 mg/dL), and she was discharged. One month later her serum creatinine level was 0.68 mg/dL and there were no neurological symptoms.

## DISCUSSION

PRES is a rare clinical syndrome characterized by vomiting, headaches, various visual abnormalities, confusion, and seizures. Neuroimaging reveals edema of the posterior regions of the brain, and all symptoms are reversible.<sup>1,8,9</sup> Several conditions have been implicated as etiologies of PRES, including acute and chronic renal diseases, hypertensive encephalopathy, and vasculitides.<sup>10</sup> The pathology underlying PRES has not yet been fully established. The conditions known to trigger PRES are heterogeneous, but vascular endothelial dysfunction is a key feature that is likely to represent a final common pathway leading to disordered cerebral autoreg-

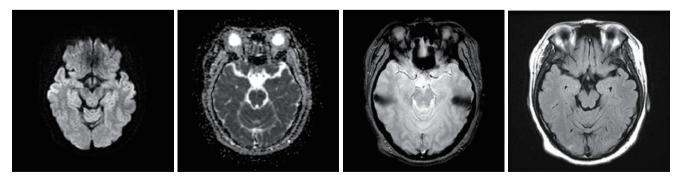

Fig. 4. Follow-up diffusion-weighted magnetic resonance imaging of the brain showed decreased fluid-attenuated inversion-recovery signals at the bilateral cerebral hemispheres and bilateral parieto-occipital lobes.

# ACN

ulation and the development of vasogenic edema.<sup>3</sup> PRES has an anatomical preference for parieto-occipital regions of the brain because of less sympathetic innervation in the posterior cerebral circulation.<sup>7</sup> White-matter regions (rather than cortical regions) are more vulnerable to hydrostatic edema due to their relatively loose structure.<sup>8</sup> The present patient had rhabdomyolysis-induced AKI. On the 6th day of hospitalization, hypertension occurred concurrently with visual abnormalities and seizures, and we believe that this precipitated the PRES. Since the neurological symptoms and parieto-occipital edema improved after controlling BP, we concluded that the patient developed PRES-associated AKI and increased BP due to rhabdomyolysis.

Cerebrovascular CT alone has low specificity for diagnosing PRES. MRI, and in particular FLAIR (fluid-attenuated inversion-recovery) imaging, can be used to differentiate and diagnose mild cerebral edema around the cerebrospinal fluid by lowering the cerebrospinal fluid signal at low intensities compared with T2-weighted images.<sup>8</sup> Because there is no specific treatment modality for PRES, treatments are focused on alleviating symptoms. The management of seizures and hypertension, together with the specific therapy for the underlying condition, is routine practice. No controlled trials have determined the best approach for treating these patients.<sup>7</sup> Starting PRES treatment earlier will reduce the probability of long-term neurological effects. Treatment should center on careful fluid management and BP control with an intravenous antihypertensive such as nicardipine, labetalol, sodium nitroprusside, or hydralazine.<sup>7</sup> Continuous invasive BP monitoring is advised since isolated measurements of BP may be misleading. Caution is required when using nitrates for BP control due to the possibility of exacerbating cerebral vasodilatation and edema.<sup>7</sup> One distinguishing consequence of the present case relative to the previous cases is that the condition may be accompanied by cerebral hemorrhage that is not expressed by PRES alone.

In addition to brain MRI, brain workups such as brain CT and brain CT angiography will be needed. PRES with SAH was observed in the present case, and it was imperative to prevent the complications that caused the intracerebral hemorrhage. Therefore, nicardipine was used to control BP, with a target decrease of 20% during a change in consciousness. Also, since the PRES was related to breakdown of the blood-brain barrier, it was treated with dexamethasone intravenously and prophylactic anticonvulsant medication (intravenous valproate sodium at 600 mg twice daily).

This case report indicates that PRES must be included in the differential diagnosis for patients with exercise-induced rhabdomyolysis with AKI accompanied by neurological symptoms such as headaches and convulsions.

## **Conflicts of Interest**

There was no conflict of interest.

### Acknowledgements

Our research protocol received the Institutional Review Board (IRB) approval and was compliant with the Helsinki Declaration (IRB file number: 2019-08-026-004).

# REFERENCES

- Hinchey J, Chaves C, Appignani B, Breen J, Pao L, Wang A, et al. A reversible posterior leukoencephalopathy syndrome. N Engl J Med 1996;334:494-500.
- 2. Bartynski WS, Boardman JF, Zeigler ZR, Shadduck RK, Lister J. Posterior reversible encephalopathy syndrome in infection, sepsis, and shock. AJNR Am J Neuroradiol 2006;27:2179-2190.
- 3. Park SK, Rha JH, Han SR, Kim BW, Kim CC. Immunosuppressants induced reversible posterior dominant emcephalopathy-A capillary leak syndrome. J Korean Neurol Assoc 1997;15:1125-1135.
- 4. Sauret JM, Marinides G, Wang GK. Rhabdomyolysis. Am Fam Physician 2002;65:907-912.
- Fearnley RA, Lines SW, Lewington AJ, Bodenham AR. Influenza A-induced rhabdomyolysis and acute kidney injury complicated by posterior reversible encephalopathy syndrome. Anaesthesia 2011;66:738-742.
- 6. Lakmali JPR, Thirumavalavan K, Dissanayake D. A rare case of posterior reversible encephalopathy syndrome in a patient with severe leptospirosis complicated with rhabdomyolysis and acute kidney injury; a case report. BMC Infect Dis 2021;21:522.
- Kim WJ, Park SK, Choi HY, Ha SK, Park HC. Rhabdomyolysis-induced acute kidney injury associated with posterior reversible encephalopathy syndrome. Korean J Nephrol 2011;30:394-398.
- Lamy C, Oppenheim C, Méder JF, Mas JL. Neuroimaging in posterior reversible encephalopathy syndrome. J Neuroimaging 2004;14:89-96.
- 9. Schwartz RB, Mulkern RV, Gudbjartsson H, Jolesz F. Diffu-

sion-weighted MR imaging in hypertensive encephalopathy: clues to pathogenesis. AJNR Am J Neuroradiol 1998;19:859-862.10. Fugate JE, Claassen DO, Cloft HJ, Kallmes DF, Kozak OS, Rabinstein AA. Posterior reversible encephalopathy syndrome: associated clinical and radiologic findings. Mayo Clin Proc 2010;85:427-432.