

Kleefstra syndrome combined with vesicoureteral reflux and rectourethral fistulae: a case report and literature review

Chae Won Lee¹ , Min Ji Park¹ , Eun Joo Lee¹ , Sangyoon Lee¹ , Jinyoung Park² , Jun Nyung Lee³ ,
So Mi Lee⁴ , Shin Young Jeong⁵ , Min Hyun Cho¹ 

¹Department of Pediatrics, School of Medicine, Kyungpook National University, Daegu, Republic of Korea

²Department of Pediatric Surgery, School of Medicine, Kyungpook National University, Daegu, Republic of Korea

³Department of Urology, School of Medicine, Kyungpook National University, Daegu, Republic of Korea

⁴Department of Radiology, School of Medicine, Kyungpook National University, Daegu, Republic of Korea

⁵Department of Nuclear Medicine, School of Medicine, Kyungpook National University, Daegu, Republic of Korea

Kleefstra syndrome is a rare genetic disease characterized by mental retardation, hypotonia, and a characteristic facial appearance. Furthermore, in some cases, Kleefstra syndrome is associated with various anorectal and genitourinary complications, including imperforated anus, vesicoureteral reflux, hydronephrosis, and chronic kidney disease. Herein, we present a case of Kleefstra syndrome with recurrent urinary tract infections associated with vesicoureteral reflux and rectourethral fistula, which was treated by a multidisciplinary approach.

Keywords: Case reports; Kleefstra syndrome; Urinary tract infections; Vesico-ureteral reflux

Introduction

Kleefstra syndrome (KS) is a rare genetic disease characterized by distinctive facial features, intellectual disability, congenital heart defects, epilepsy, recurrent infections, and renal abnormalities. Vesicoureteral reflux (VUR) and renal cysts are the primary renal complications, which may be accompanied by chronic renal insufficiency and severe constipation in addition to hydronephrosis [1,2]. Herein, we present a case of KS in a patient born with ambiguous genitalia and an imperforated anus after being diagnosed with VUR and rectourethral fistula. This case report highlights the importance of a multidisciplinary ap-

proach to manage the frequent structural and functional problems in patients with anorectal or genitourinary anomalies and associated recurrent urinary tract infections (UTI).

Case report

A 1-day-old boy with ambiguous genitalia (Fig. 1) and an imperforated anus was transferred to the neonatal intensive care unit (NICU) of our hospital. He was born at 38 weeks and 5 days of gestation by normal spontaneous vaginal delivery, before which he showed no special findings on prenatal examinations. At birth, his weight was 2,870 g (14 percentile), height 50 cm (51

Received: October 26, 2022; Revised December 12, 2022; Accepted December 15, 2022

Correspondence to

Min Hyun Cho
Department of Pediatrics, Kyungpook National University Hospital, School of
Medicine, Kyungpook National University, 130 Dongdeok-ro, Jung-gu, Daegu 41944,
Republic of Korea
E-mail: chomh@knu.ac.kr

© 2022 Korean Society of Pediatric Nephrology

This is an Open Access article distributed under the terms of the Creative Commons Attribution Non-Commercial License (<http://creativecommons.org/licenses/by-nc/4.0>) which permits unrestricted noncommercial use, distribution, and reproduction in any medium, provided the original work is properly cited.



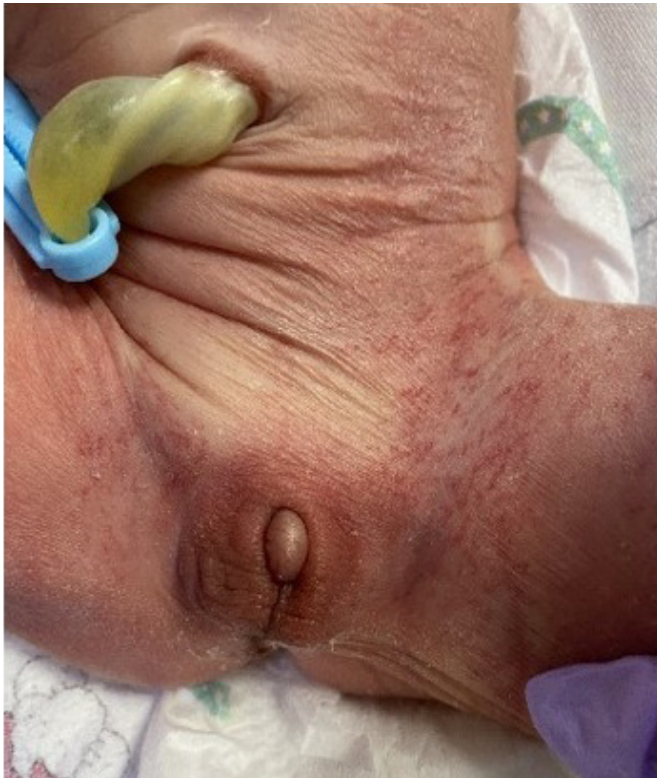

Fig. 1. The patient showed ambiguous genitalia at birth.

percentile), and head circumference 31 cm (1 percentile) compatible with microcephaly. He had no specific family history; however, physical examination showed facial hypertelorism, arched eyebrows, midface hypoplasia, short nose with upturned nares, protruding tongue with everted lower lip, and downturned corners of the mouth. On the 3rd day of hospitalization, colostomy was performed by a pediatric surgeon. Genetic studies were further performed for multiple anomalies, including dysmorphic face, micropenis, and imperforated anus. The karyotype (46, XY) was nonspecific; however, the microarray test showed a microdeletion in 9q34.3, which is compatible with KS (Fig. 2). The patient experienced urosepsis on the 12th day of life. At that time, *Enterococcus faecium* was identified in his urine and blood cultures, and he was treated with antibiotics. Renal ultrasonography for UTI examination showed severe hydronephrosis (grade 4, based on the grading system of the society for fetal urology) in the left kidney, while ^{99m}Tc -dimercaptosuccinic acid renal scan revealed diffuse decreased uptake and atrophic changes in the left kidney. Approximately 3 weeks after the first episode of UTI, a second episode occurred, and antibiotic prophylaxis was initiated. On loopogram examination performed on the 53rd day after birth, high or

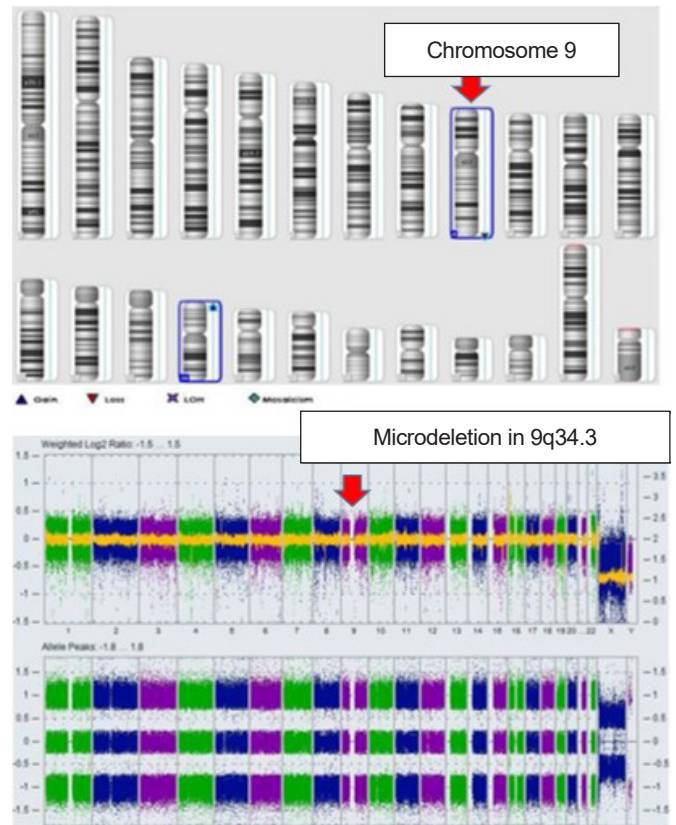

Fig. 2. Microarray test revealing a microdeletion in 9q34.3 which involves part of the euchromatic histone lysine methyltransferase 1 (*EHMT1*) gene known to be associated with Kleefstra syndrome.

intermediate-type imperforated anus with rectourethral fistula was confirmed (Fig. 3A). Despite antibiotic prophylaxis, the third episode of UTI occurred 40 days after the second episode. Voiding cystourethrography revealed bilateral VUR with grade 2 on right, grade 5 on left, and rectourethral fistula (Fig. 3B). The patient was discharged from the NICU while continuing antibiotic prophylaxis at 3 months of age. However, he was subsequently readmitted to our hospital because of a fourth episode of UTI on the 102nd day after birth.

At approximately 6 months of age, he was admitted to the department of pediatric surgery, and anorectoplasty combined with repair of rectourethral fistula was performed. Three months later, the patient underwent colostomy repair to complete the correction of the imperforate anus. Despite the completion of surgical treatment for anorectal anomalies, episodes of UTI recurred several times. To discontinue these recurrent episodes of UTI, we referred to the urology department for surgery for VUR. The pediatric urologist replied that the patient was likely to develop several critical complications of open sur-

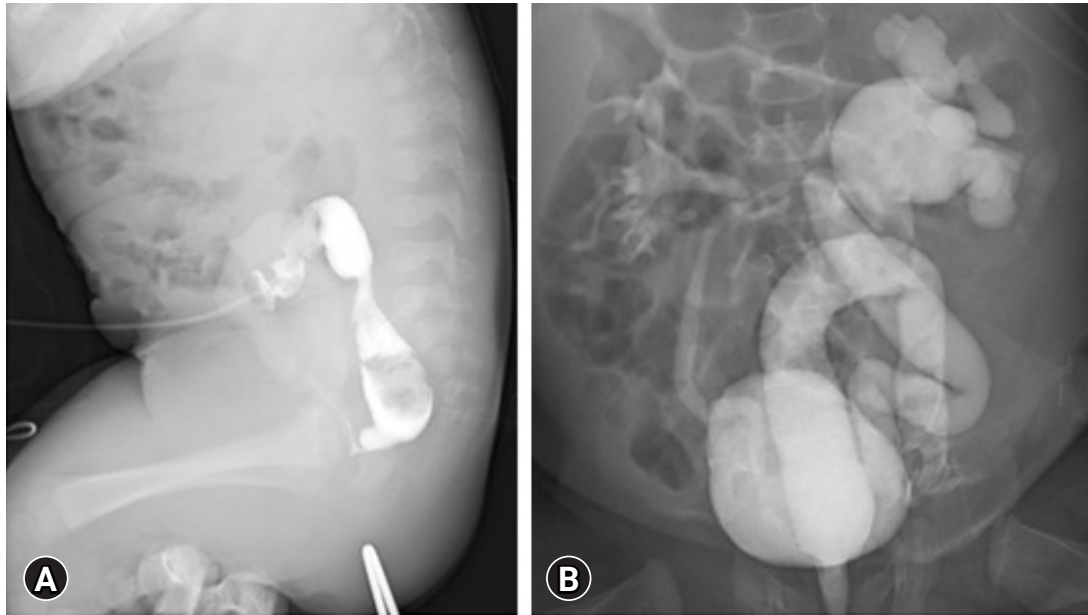

Fig. 3. Radiological examination findings. (A) Loopogram showing high or intermediate-type imperforated anus with rectourethral fistula. (B) Voiding cystourethrography showing bilateral vesicoureteral reflux combined with simultaneous visualization of the rectum.

gery for VUR due to the previous operation. So endoscopic Dexol injection was performed on the left VUR at around 11 months of age, in accordance with the opinion of the pediatric urologist. However, despite the endoscopic Dexol injection, his UTI recurred, and high-grade VUR in the left kidney was maintained. On consultation with a pediatric urologist, we thought that increased bladder pressure associated with constipation and the initiation of defecation through the anus was presumed to be another possible cause of UTI. Therefore, we conducted a urodynamic study and confirmed hyperactive detrusor and external sphincter findings. We decided to administer anticholinergic drugs and begin clean intermittent catheterization (CIC) three to four times a day. Thus far, he is continuing CIC and there has been no recurrence of UTI during regular follow-ups with this management in spite of the existence of high-grade VUR.

Discussion

KS is a rare genetic disease with an autosomal dominant inheritance [1]. The major phenotypic characteristics result from defects in the euchromatic histone lysine methyltransferase 1 (*EHMT1*) gene, which is caused by a point mutation or microdeletion in chromosome region 9q34.3 [1]. Most cases have been reported to be *de novo*; however, cases of familial

pathogenesis have also been reported. Although the prevalence of KS is unknown, genome-wide studies have indicated that it accounts for approximately 0.2% of neurodevelopmental disorders. Patients with KS have characteristic facial features, including a flattened area at the back of the skull, small head, underdevelopment of the midface, fusion of the eyebrows above the bridge of the nose, cupid bowed upper lip, fully everted lower lip, protruding tongue, and lower jaw. These patients are also characterized by moderate-to-severe intellectual disabilities with delayed speech development. Other features observed in KS include congenital heart defects, epilepsy, recurrent infections, and hearing problems. Male patients may also have genital problems, such as hypospadias, cryptorchidism, micropenis, and kidney defects with VUR, hydronephrosis, kidney cysts, and chronic kidney disease [2]. KS is diagnosed based on distinctive clinical features and molecular genetic testing, such as chromosomal microarray, intellectual disability gene panels, whole exome, whole genome sequencing, or targeted genetic testing. Management of KS involving special education, and speech, physical, occupational, and sensory integration therapies is recommended from an early age. Because cardiac, renal, and intestinal complications may develop, regular check-ups are recommended and the patients should be followed up for life. Although the prognosis of KS is generally favorable with low fatality, it varies depending on the presence or severity of

comorbidities.

Most cases of KS thus far reported in the Republic of Korea have been diagnosed as neurological developmental disorders [3-5]. According to a study evaluating the benefits and yield of array comparative genomic hybridization, two out of 87 pediatric patients with neurologic disease who had developmental delay, dysmorphic face with features such as hypertelorism, a short nose, and down turned corners of the mouth (a phenotype consistent with KS) had a deletion of the *EHMT1* gene [3]. In addition, in a previous report, among 40 patients with microcephaly, one patient with primary microcephaly, epilepsy, and congenital heart disease showed a deletion at 9q34.3 [4]. In a study assessing the diagnostic utility of chromosomal microarray testing, one out of 649 patients with developmental or intellectual delay had a 320-kb 9q34.3 sub-telomeric deletion, and was diagnosed with KS [5]. Therefore, this is the first reported Korean case of genitourinary and anorectal anomalies in KS.

According to a retrospective review of anorectal malformations, comorbidity of genitourinary anomalies was high in children with anorectal malformations, among whom VUR was reported to be high [6]. van der Steeg et al. [7] also reported that congenital anomalies of other organs were present in 89% of patients with anorectal malformation of the rectovesical fistula type, among whom renal anomaly was the second most common anomaly after sacral anomaly. In this retrospective Dutch cohort study, various anorectal complications, including bowel problems, UTI, and urinary retention, were reported to develop after reconstructive surgery, and most patients required bowel management [7]. Finally, regarding urological and renal outcomes during 5-year follow-up, recurrent UTI occurred in 38% of patients, and it was confirmed that approximately 25% of patients required CIC, as in our patient [7]. Likewise, in patients with anorectal anomalies, accompanying genitourinary malformations, including VUR, appear with a high probability, resulting in complications and poor outcomes. Therefore, early evaluation and treatment of accompanying malformations of the genitourinary system are necessary in patients with anorectal malformations. Also, any physician treating a patient with anorectal malformation should consider screening for genitourinary abnormality.

This is the first reported case of KS in Republic of Korea in which anorectal and genitourinary malformations were resolved by step-by-step surgery, emphasizing the need for early detection and diagnosis of KS and evaluation of their comorbidities.

Ethical statements

This report was reviewed and approved by the Institutional Review Board (IRB) of Kyungpook National University Hospital (IRB No. 2022-10-001). Written informed consent was waived by the IRB.

Conflicts of interest

No potential conflict of interest relevant to this article was reported.

Funding

None.

Author contributions

Conceptualization: EJJ, MHC

Data curation: MJP, CWL, SL

Formal analysis: MJP, SL, CWL

Investigation: CWL, MJP

Methodology: MHC

Visualization: MJP

Writing-original draft: MJP, CWL

Writing-review & editing: EJJ, JP, JNL, SML, SYJ, MHC

All authors read and approved the final manuscript.

References

1. Kleefstra T, van Zelst-Stams WA, Nillesen WM, Cormier-Daire V, Houge G, Foulds N, et al. Further clinical and molecular delineation of the 9q subtelomeric deletion syndrome supports a major contribution of *EHMT1* haploinsufficiency to the core phenotype. *J Med Genet* 2009;46:598-606.
2. Stewart DR, Kleefstra T. The chromosome 9q subtelomere deletion syndrome. *Am J Med Genet C Semin Med Genet* 2007;145C:383-9.
3. Byeon JH, Shin E, Kim GH, Lee K, Hong YS, Lee JW, et al. Application of array-based comparative genomic hybridization to pediatric neurologic diseases. *Yonsei Med J* 2014;55:30-6.
4. Lee J, Park JE, Lee C, Kim AR, Kim BJ, Park WY, et al. Genomic analysis of Korean patient with microcephaly. *Front Genet* 2021;11:543528.
5. Lee JS, Hwang H, Kim SY, Kim KJ, Choi JS, Woo MJ, et al. Chromosomal microarray with clinical diagnostic utility in children with developmental delay or intellectual disability. *Ann Lab Med* 2018;38:473-

- 80.
6. Sanchez S, Ricca R, Joyner B, Waldhausen JH. Vesicoureteral reflux and febrile urinary tract infections in anorectal malformations: a retrospective review. *J Pediatr Surg* 2014;49:91-4.
7. van der Steeg HJ, Botden SM, Sloots CE, van der Steeg AF, Broens PM, van Heurn LW, et al. Outcome in anorectal malformation type rectovesical fistula: a nationwide cohort study in The Netherlands. *J Pediatr Surg* 2016;51:1229-33.