

## Original Article



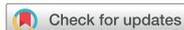

# Optimal First-Line Antibiotic Treatment for Pediatric Complicated Appendicitis Based on Peritoneal Fluid Culture

Tsubasa Aiyoshi ,<sup>1</sup> Kouji Masumoto ,<sup>1</sup> Nao Tanaka ,<sup>1</sup> Takato Sasaki ,<sup>1</sup> Fumiko Chiba ,<sup>1</sup> Kentaro Ono ,<sup>1</sup> Takahiro Jimbo ,<sup>1</sup> Yasuhisa Urita ,<sup>1</sup> Toko Shinkai ,<sup>1</sup> Hajime Takayasu ,<sup>1</sup> and Shigemi Hitomi <sup>2</sup>

<sup>1</sup>Department of Pediatric Surgery, Faculty of Medicine, University of Tsukuba, Tsukuba, Japan

<sup>2</sup>Department of Infectious Diseases, Faculty of Medicine, University of Tsukuba, Tsukuba, Japan

## OPEN ACCESS

Received: Jun 9, 2021

Revised: Aug 15, 2021

Accepted: Sep 5, 2021

### Correspondence to

Tsubasa Aiyoshi

Department of Pediatric Surgery, Faculty of Medicine, University of Tsukuba, 1-1-1 Tennodai, Tsukuba, Ibaraki 305-8575, Japan.  
E-mail: t.aiyoshi@md.tsukuba.ac.jp

Copyright © 2021 by The Korean Society of Pediatric Gastroenterology, Hepatology and Nutrition

This is an open-access article distributed under the terms of the Creative Commons Attribution Non-Commercial License (<https://creativecommons.org/licenses/by-nc/4.0/>) which permits unrestricted non-commercial use, distribution, and reproduction in any medium, provided the original work is properly cited.

### ORCID iDs

Tsubasa Aiyoshi

<https://orcid.org/0000-0001-9211-2031>

Kouji Masumoto

<https://orcid.org/0000-0002-0312-9403>

Nao Tanaka

<https://orcid.org/0000-0002-2408-9076>

Takato Sasaki

<https://orcid.org/0000-0001-8936-932X>

Fumiko Chiba

<https://orcid.org/0000-0002-7671-6035>

Kentaro Ono

<https://orcid.org/0000-0002-8796-0199>

Takahiro Jimbo

<https://orcid.org/0000-0002-6711-3558>

<https://pghn.org>

## ABSTRACT

**Purpose:** Consensus is lacking regarding the optimal antibiotic treatment for pediatric complicated appendicitis. This study determined the optimal first-line antibiotic treatment for pediatric patients with complicated appendicitis based on peritoneal fluid cultures.

**Methods:** This retrospective study examined the cases of pediatric patients who underwent appendectomy for complicated appendicitis at our institution between 2013 and 2019. Peritoneal fluid specimens obtained during appendectomy were cultured for the presence of bacteria.

**Results:** Eighty-six pediatric patients were diagnosed with complicated appendicitis. Of them, bacteria were identified in 54 peritoneal fluid samples. The major identified bacteria were *Escherichia coli* (n=36 [66.7%]), *Bacteroides fragilis* (n=28 [51.9%]), *α-Streptococcus* (n=25 [46.3%]), *Pseudomonas aeruginosa* (n=10 [18.5%]), *Enterococcus avium* (n=9 [16.7%]), *γ-Streptococcus* (n=9 [16.7%]), and *Klebsiella oxytoca* (n=6 [11.1%]). An antibiotic susceptibility analysis showed *E. coli* was inhibited by sulbactam/ampicillin in 43.8% of cases versus cefmetazole in 100% of cases. Tazobactam/piperacillin and meropenem inhibited the growth of 96.9-100% of the major identified bacteria. *E. coli* (100% vs. 84.6%) and *P. aeruginosa* (100% vs. 80.0%) were more susceptible to amikacin than gentamicin.

**Conclusion:** Tazobactam/piperacillin or meropenem is a reasonable first-line antibiotic treatment for pediatric complicated appendicitis. In the case of aminoglycoside use, amikacin is recommended.

**Keywords:** Antibiotics; Complicated appendicitis; Culture; Pediatric; Peritoneal fluid

## INTRODUCTION

Complicated appendicitis (CA) is the most common cause of pediatric intra-abdominal infections (IAI) outside the neonatal age group [1]. Antibiotic treatment for CA is used to reduce postoperative infectious complications, such as wound infection and intra-abdominal abscess (IAA). Moreover, it is important for the conservative management of interval appendectomy. However, consensus is lacking regarding optimal antibiotic treatment for

Yasuhisa Urita  <https://orcid.org/0000-0002-4822-4906>Toko Shinkai  <https://orcid.org/0000-0002-1058-9184>Hajime Takayasu  <https://orcid.org/0000-0002-7458-7495>Shigemi Hitomi  <https://orcid.org/0000-0001-9843-3856>**Conflict of Interest**

The authors have no financial conflicts of interest.

pediatric CA. In addition, the appropriate antibiotic treatment for pediatric CA can change depending on the era and the patient's residential area owing to the transition of pathogenic bacterial species or antibiotic susceptibility. Based on the results of intraoperative peritoneal fluid cultures obtained in a Japanese institute, this study aimed to determine the appropriate first-line antibiotic treatment for pediatric CA.

## MATERIALS AND METHODS

We retrospectively reviewed the medical records of pediatric patients who underwent appendectomy at University of Tsukuba Hospital between January 1, 2013, and December 31, 2019. Patients who underwent interval appendectomy, had a history of antibiotic treatment for appendicitis, or were aged  $\geq 16$  years were excluded. All resected appendices were evaluated histopathologically. We defined gangrenous appendicitis and perforated appendicitis as CA based on the histopathological examination results. In this study, we analyzed the results of peritoneal fluid culture, which included the identification and antimicrobial susceptibility of any bacteria present. We also evaluated the number of patients with CA who had postoperative infectious complications, including wound infection or IAA.

Appendicitis was diagnosed on physical, blood, and imaging examinations, which included ultrasonography and/or abdominal contrast-enhanced computed tomography.

We performed transumbilical laparoscopic-assisted appendectomy for all patients with appendicitis. When the surgery was difficult to complete using a single port through the umbilicus, we added ports in the lateral and/or lower abdomen. None of the patients required conversion to open laparotomy within the study period. A specimen of peritoneal fluid was collected intraoperatively using a swab or aspiration. The peritoneal fluid was then cultivated and examined for bacterial presence. Thereafter, the culture was subjected to antimicrobial susceptibility testing in our hospital's clinical laboratory. The bacteria were cultured on blood agar, chocolate agar, Columbia anaerobic agar, bromothymol blue lactate agar, and CHROMagar. The antimicrobial susceptibility tests were performed according to the criteria of the Clinical and Laboratory Standards Institute. In this study, bacteria were classified as resistant if the antimicrobial susceptibility test results indicated that they had intermediate susceptibility or resistance.

During this study period, we used cefmetazole as the first-line postoperative antibiotic treatment for patients with nonperforated appendicitis [2] and a combination of meropenem and amikacin as the first-line postoperative antibiotic treatment for patients with perforated appendicitis. Wound infection was defined as a superficial incisional surgical site infection (SSI) or a deep incisional SSI [3]. IAA was defined as an abscess that occurred postoperatively in the abdominal cavity and required prolonged antibiotic treatment and/or additional surgical intervention.

The study was conducted in accordance with the Ethical Guidelines for Medical and Health Research Involving Human Subjects by the Ministry of Health, Labour and Welfare of Japan in 2014, in compliance with the 1964 Declaration of Helsinki (revised in 2013), and with the approval of our local institutional review board (approval number: R02-116; July 16, 2020).

## RESULTS

A total of 306 patients underwent appendectomy. Of them, 54 were diagnosed with non-acute appendicitis (those who underwent interval appendectomy or had a history of treatment for appendicitis), while the other 252 were diagnosed with acute appendicitis. Of the latter, 166 were diagnosed with uncomplicated appendicitis on the histopathological examination, while the other 86 were diagnosed with CA (49 with perforated appendicitis, 37 with gangrenous appendicitis). Among the patients with CA, at least one bacterium was identified in the peritoneal fluid samples of 54 (**Fig. 1**). The median age of these 54 patients was 10 years (range, 1-15); 32 (59.3%) of them were male (**Table 1**). Some bacterial species, especially anaerobic species, could not be identified using the culture techniques.

*Escherichia coli* was the most frequently identified bacterium (36/54 patients [66.7%]). One specimen was identified as extended-spectrum beta-lactamase (ESBL)-producing *E. coli*. *Bacteroides fragilis* (28/54 patients [51.9%]),  $\alpha$ -*Streptococcus* (25/54 patients [46.3%]), *Pseudomonas aeruginosa* (10/54 patients [18.5%]), *Enterococcus avium* (9/54 patients [16.7%]),



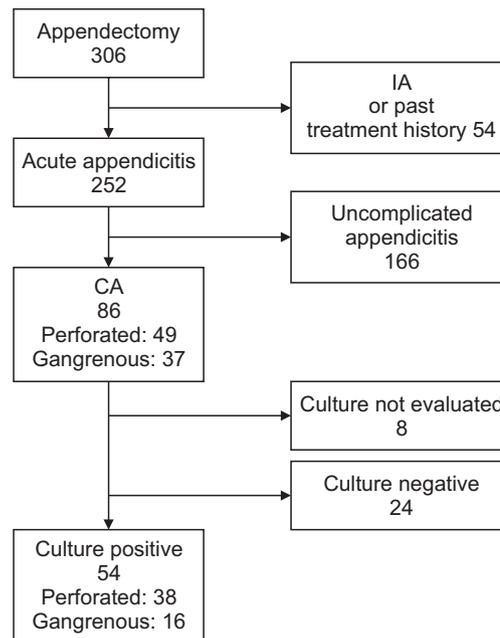

**Fig. 1.** Flow chart of patient groups. CA: complicated appendicitis, IA: interval appendectomy.

**Table 1.** Demographic and clinical data of patients with complicated appendicitis

Patient data	Culture positive (n=54)	Culture negative (n=24)	Culture not evaluated (n=8)
Age (yr)	10 (1-15)	11 (5-15)	10.5 (5-14)
Sex			
Male	32 (59.3)	17 (70.8)	5 (62.5)
Female	22 (40.7)	7 (29.2)	3 (37.5)
Histopathological classification			
Perforated	38 (70.4)	3 (12.5)	2 (25.0)
Gangrenous	16 (29.6)	21 (87.5)	6 (75.0)
Infectious complications			
Wound infection	2 (perforated, 2; gangrenous, 0)	1 (perforated, 0; gangrenous, 1)	0
Intra-abdominal abscess	9 (perforated, 8; gangrenous, 1)	0	0

Values are presented as median (range), number (%), or number only.

**Table 2.** Distribution of bacterial species in 54 patients with complicated appendicitis

Species	Positive patients
<i>Escherichia coli</i>	36 (66.7)
<i>Bacteroides fragilis</i>	28 (51.9)
$\alpha$ - <i>Streptococcus</i>	25 (46.3)
<i>Pseudomonas aeruginosa</i>	10 (18.5)
<i>Enterococcus avium</i>	9 (16.7)
$\gamma$ - <i>Streptococcus</i>	9 (16.7)
<i>Klebsiella oxytoca</i>	6 (11.1)
$\beta$ - <i>Streptococcus</i>	4 (7.4)
<i>Haemophilus</i> spp.	3 (5.6)
<i>Klebsiella pneumoniae</i>	2 (3.7)
<i>Morganella morganii</i>	2 (3.7)
<i>Staphylococcus aureus</i>	2 (3.7)
Others	9 (16.7)

Values are presented as number (%).

$\gamma$ -*Streptococcus* (9/54 patients [16.7%]), and *Klebsiella oxytoca* (6/54 patients [11.1%]) were the major identified bacteria (**Table 2**).

The results of the antimicrobial susceptibility test of the seven major identified bacteria are shown in **Table 3**. For *E. coli*, the most frequently identified bacteria, cefmetazole (43/43 bacteria [100%]), tazobactam/piperacillin (31/32 bacteria [96.9%]), meropenem (33/33 bacteria [100%]), and amikacin (39/39 bacteria [100%]) demonstrated good inhibition of bacterial growth. The ESBL-producing *E. coli* were resistant to tazobactam/piperacillin. In contrast, sulbactam/ampicillin poorly inhibited the growth of *E. coli* (14/32 bacteria [43.8%]). Sulbactam/ampicillin (32/33 bacteria [97.0%]) and tazobactam/piperacillin (32/33 bacteria [97.0%]) inhibited *B. fragilis* growth. However, clindamycin poorly inhibited *B. fragilis* growth (11/36 bacteria [30.6%]) despite clindamycin being commonly used to suppress anaerobic bacteria. Tazobactam/piperacillin and meropenem inhibited the growth of 96.9-100% of the major identified bacteria. In terms of aminoglycoside, some bacteria were more susceptible to amikacin than gentamicin, including *E. coli* (amikacin 100% vs. gentamicin 84.6%) and *P. aeruginosa* (amikacin 100% vs. gentamicin 80%).

In terms of postoperative infectious complications in patients with CA, three of 86 patients (3.5%) had wound infections, while nine (10.4%) had IAA (**Table 1**). With regard to postoperative infectious complications of perforated appendicitis, wound infection occurred in two of 49 patients (4.1%), while IAA occurred in eight of 49 patients (16.3%).

**Table 3.** Antibiotic susceptibility of major identified bacteria in 54 patients with complicated appendicitis

Bacteria	Sulbactam/ampicillin	Tazobactam/piperacillin	Cefmetazole	Clindamycin	Meropenem	Amikacin	Gentamicin
<i>Escherichia coli</i>	14/32 (43.8)	31/32 (96.9)	43/43 (100)	2/2 (100)	33/33 (100)	39/39 (100)	33/39 (84.6)
<i>Bacteroides fragilis</i>	32/33 (97.0)	32/33 (97.0)	25/33 (75.8)	11/36 (30.6)	4/4 (100)	-	-
$\alpha$ - <i>Streptococcus</i>	24/25 (96.0)	-	-	12/19 (63.2)	27/27 (100)	-	-
<i>Pseudomonas aeruginosa</i>	R	11/11 (100)	R	R	11/11 (100)	10/10 (100)	8/10 (80.0)
<i>Enterococcus avium</i>	2/2 (100)	2/2 (100)	R	R	-	R	R
$\gamma$ - <i>Streptococcus</i>	12/12 (100)	-	-	5/7 (71.4)	7/7 (100)	-	-
<i>Klebsiella oxytoca</i>	3/5 (60.0)	5/5 (100)	6/6 (100)	-	6/6 (100)	6/6 (100)	6/6 (100)

Values are presented as number (%).

R: natural resistance to antibiotics, -: data not evaluated.

## DISCUSSION

In the 1980s and 1990s, the administration of triple antibiotics (ampicillin, gentamycin, and clindamycin) was the “gold standard” for the treatment of CA [4-9]. Thereafter, the use of imipenem [10], ceftriaxone [11], and tazobactam/piperacillin [12] were reported. Two guidelines for the treatment of pediatric IAI, including CA, have been published to date [13,14]. In 2010, Solomkin et al. [13] recommended that broad-spectrum antimicrobial treatments for pediatric patients with complicated IAI include an aminoglycoside-based treatment, a carbapenem (imipenem, meropenem, or ertapenem), a  $\beta$ -lactamase-inhibitor/ $\beta$ -lactam combination (tazobactam/piperacillin or clavulanate/ticarcillin), or an advanced-generation cephalosporin (cefotaxime, ceftriaxone, or cefepime) with metronidazole. In 2017, Mazuski et al. [14] recommended cefotaxime, ceftriaxone plus metronidazole, or ertapenem as empiric antimicrobial therapy for community-acquired IAI in low-risk pediatric patients older than one month. They also recommend tazobactam-piperacillin, imipenem, or meropenem for empiric antimicrobial therapy of community-acquired IAI in high-risk pediatric patients older than one month. Thus, antibiotic treatment for pediatric patients with CA has changed over time, and a fixed treatment regimen has not been established. The purpose of perioperative antibiotic treatment for CA is to reduce infectious complications, including wound infection and IAA. The analysis of peritoneal fluid culture in patients with CA was reasonable because bacteria of postoperative infected wounds and IAA can also affect peritoneal fluid. Hopkins et al. [15] showed a significant relationship between resistance to empirical antimicrobials and postoperative infection in adults. The distribution of bacterial species and their antimicrobial resistance in patients with CA can differ depending on the era and the residential areas. Therefore, peritoneal fluid culture is useful for epidemiological surveys and first-line antibiotic therapy reevaluations [16].

Based on the results of this study, we determined the optimal antibiotic treatment for pediatric CA. In terms of the frequency of identified bacteria from peritoneal fluid cultures, antibiotics preferentially inhibited the growth of seven species (*E. coli*, *B. fragilis*,  *$\alpha$ -Streptococcus*, *P. aeruginosa*, *E. avium*,  *$\gamma$ -Streptococcus*, and *K. oxytoca*) that were identified with high frequency in patients with CA (Table 2). In terms of natural resistance of *P. aeruginosa* and *E. avium* to antibiotics, it is inappropriate to administer a single dose of cefmetazole or third-generation cephalosporins, such as ceftriaxone or sulbactam/ampicillin, which cannot inhibit their growth. On our antibiotic susceptibility test, only 43.8% of *E. coli* samples, the most frequently identified bacteria in this study, were susceptible to sulbactam/ampicillin. Therefore, we believe that sulbactam/ampicillin cannot play a key role in the treatment of pediatric CA. In contrast, tazobactam/piperacillin inhibited the growth of *E. coli* except for the ESBL-producing *E. coli* samples. Moreover, tazobactam/piperacillin demonstrated good ability to inhibit the growth of other major identified bacteria. Meropenem inhibited the growth of all of the major identified bacteria except *E. avium*, whose susceptibility to meropenem was not evaluated in this study. Therefore, we concluded that tazobactam/piperacillin or meropenem can play a key role in the treatment of pediatric CA. Cefmetazole inhibited the growth of 100% of the *E. coli* samples. In Japan, cefmetazole is widely used as a perioperative antibiotic to prevent SSI in colorectal surgery [17,18]. Therefore, we believe that cefmetazole can play a key role in the treatment of pediatric uncomplicated appendicitis. In terms of aminoglycoside, amikacin better inhibited the growth of *E. coli* (100%) and *P. aeruginosa* (100%) than gentamicin (84.6% of *E. coli*, 80% of *P. aeruginosa*). Furthermore, from the viewpoint of reducing drug-induced hearing loss as a side effect of aminoglycoside antibiotics, we concluded that amikacin is superior to gentamicin when an

aminoglycoside is selected for the treatment of pediatric CA. Clindamycin poorly inhibited the growth of *B. fragilis* (30.6%), the major anaerobic bacterial species identified in our study. Moreover, according to the nationwide surveillance of parental antibiotics in Japan in 2012, the pathogenic anaerobic bacteria *B. fragilis*, *Prevotella* spp., *Peptostreptococcus* spp., and *Fusobacterium* spp. were 53.7%, 34.7%, 13.2%, and 5.1% resistant to clindamycin, respectively [19]. Therefore, we stopped the use of clindamycin as a first-line antibiotic for the treatment of pediatric CA. The main purpose of postoperative antibiotic therapy for pediatric CA is to reduce the incidence of postoperative infections, particularly IAA. Several studies have reported the rate of postoperative IAA in patients with pediatric perforated appendicitis. In those reports, the postoperative incidence of IAA was 13-30% in cases of pediatric perforated appendicitis [20-22].

In our study, we used a combination of meropenem and amikacin as the first-line postoperative antibiotic treatment for treating patients with perforated appendicitis. Combination antibiotic therapy with carbapenem plus aminoglycoside is sometimes used in pediatric medicine with the expectation of synergistic effects [23]. The rate of IAA was 10.4% for CA and 16.3% for perforated appendicitis, which is lower than that reported in previous studies. In this decade, several studies have reported the antimicrobial resistance of bacteria in pediatric patients with CA based on intraoperative peritoneal fluid culture [16,22,24-26]. In those reports, *E. coli*, *Streptococcus*, *P. aeruginosa*, *Enterococcus* spp., and *B. fragilis* were frequently identified. The distribution of these major identified bacteria was similar to our results. In those studies, the rate of ESBL-producing *E. coli* among all identified *E. coli* species was 1.6-12.5%. In addition, *P. aeruginosa* was identified in the peritoneal fluid cultures of 4.3-32%. Therefore, based on the results of their studies, the authors suggested administering empiric antibiotic therapy for the treatment of pediatric CA.

In this study, we were unable to identify all the bacteria by their species; some, particularly anaerobic bacteria, were identified only by their Gram staining pattern. Moreover, the majority of microbial species in the human gastrointestinal tract are not cultivable [27]. Some authors recently reported on the microbiome of the appendix in patients with appendicitis using a culture-independent approach [27-30]. In those reports, bacteria that are normally found in the oral cavity were found in the appendix of a patient with appendicitis. In particular, *Fusobacterium* was suggested as an etiological agent of appendicitis [28-30]. We will further investigate the microbiome involved in appendicitis using a culture-independent approach to improve the treatment and clarify the etiology of pediatric appendicitis. Another limitation of this study was that we did not consider the problem of inducing drug-resistant bacteria as an adverse effect of broad-spectrum antibiotics. The use of these antibiotics can lead to the emergence of drug-resistant bacteria. Strict adherence to appropriate antibiotic indications, dosage, and duration of administration is needed. Moreover, we could not evaluate the significance of metronidazole because of the lack of resources in our institution. Finally, the study was retrospective in nature and comprised a small population because it was conducted at a single institute. However, because it was a single institutional study, we were able to collect high-quality retrospective data from the patients' medical charts. For example, we could distinguish between gangrenous and perforated appendicitis from CA, and we used a consistent procedure for the diagnosis, sample collection, and treatment during the study period.

In conclusion, we retrospectively reviewed the results of the peritoneal fluid cultures obtained intraoperatively from pediatric patients with CA. Based on our study results, piperacillin/

tazobactam or meropenem was a reasonable first-line antibiotic treatment for pediatric CA. In the case of aminoglycoside use, amikacin is recommended.

## REFERENCES

1. Hadley GP. Intra-abdominal sepsis--epidemiology, aetiology and management. *Semin Pediatr Surg* 2014;23:357-62.  
[PUBMED](#) | [CROSSREF](#)
2. Jimbo T, Masumoto K, Takayasu H, Shinkai T, Urita Y, Uesugi T, et al. Outcome of early discharge protocol after appendectomy for pediatric acute appendicitis. *Pediatr Int* 2017;59:803-6.  
[PUBMED](#) | [CROSSREF](#)
3. Centers for Disease Control and Prevention (CDC). Surgical site infection (SSI) event: procedure-associated module [Internet]. Atlanta (GA): CDC; 2016 [cited 2018 Sep 11]. Available from: <https://www.cdc.gov/nhsn/pdfs/pscmanual/9pscscscurrent.pdf>.
4. David IB, Buck JR, Filler RM. Rational use of antibiotics for perforated appendicitis in childhood. *J Pediatr Surg* 1982;17:494-500.  
[PUBMED](#) | [CROSSREF](#)
5. Elmore JR, Dibbins AW, Curci MR. The treatment of complicated appendicitis in children. What is the gold standard? *Arch Surg* 1987;122:424-7.  
[PUBMED](#) | [CROSSREF](#)
6. Neilson IR, Laberge JM, Nguyen LT, Moir C, Doody D, Sonnino RE, et al. Appendicitis in children: current therapeutic recommendations. *J Pediatr Surg* 1990;25:1113-6.  
[PUBMED](#) | [CROSSREF](#)
7. Lund DP, Murphy EU. Management of perforated appendicitis in children: a decade of aggressive treatment. *J Pediatr Surg* 1994;29:1130-3; discussion 1133-4.  
[PUBMED](#) | [CROSSREF](#)
8. Kaplan S. Antibiotic usage in appendicitis in children. *Pediatr Infect Dis J* 1998;17:1047-8.  
[PUBMED](#) | [CROSSREF](#)
9. Emil S, Laberge JM, Mikhail P, Baican L, Flageole H, Nguyen L, et al. Appendicitis in children: a ten-year update of therapeutic recommendations. *J Pediatr Surg* 2003;38:236-42.  
[PUBMED](#) | [CROSSREF](#)
10. Uhari M, Seppänen J, Heikkinen E. Imipenem-cilastatin vs. tobramycin and metronidazole for appendicitis-related infections. *Pediatr Infect Dis J* 1992;11:445-50.  
[PUBMED](#) | [CROSSREF](#)
11. Ciftci AO, Tanyel FC, Büyükpamukçu N, Hiçsonmez A. Comparative trial of four antibiotic combinations for perforated appendicitis in children. *Eur J Surg* 1997;163:591-6.  
[PUBMED](#)
12. Fishman SJ, Pelosi L, Klavon SL, O'Rourke EJ. Perforated appendicitis: prospective outcome analysis for 150 children. *J Pediatr Surg* 2000;35:923-6.  
[PUBMED](#) | [CROSSREF](#)
13. Solomkin JS, Mazuski JE, Bradley JS, Rodvold KA, Goldstein EJ, Baron EJ, et al. Diagnosis and management of complicated intra-abdominal infection in adults and children: guidelines by the Surgical Infection Society and the Infectious Diseases Society of America. *Clin Infect Dis* 2010;50:133-64.  
[PUBMED](#) | [CROSSREF](#)
14. Mazuski JE, Tessier JM, May AK, Sawyer RG, Nadler EP, Rosengart MR, et al. The Surgical Infection Society revised guidelines on the management of intra-abdominal infection. *Surg Infect (Larchmt)* 2017;18:1-76.  
[PUBMED](#) | [CROSSREF](#)
15. Hopkins JA, Lee JC, Wilson SE. Susceptibility of intra-abdominal isolates at operation: a predictor of postoperative infection. *Am Surg* 1993;59:791-6.  
[PUBMED](#)
16. Schmitt F, Clermidi P, Dorsi M, Cocquerelle V, Gomes CF, Becmeur F. Bacterial studies of complicated appendicitis over a 20-year period and their impact on empirical antibiotic treatment. *J Pediatr Surg* 2012;47:2055-62.  
[PUBMED](#) | [CROSSREF](#)
17. Kobayashi M, Inoue Y, Mohri Y, Miki C, Kusunoki M. Implementing a standard protocol to decrease the incidence of surgical site infections in rectal cancer surgery. *Surg Today* 2010;40:326-33.  
[PUBMED](#) | [CROSSREF](#)

18. Shimizu J, Ikeda K, Fukunaga M, Murata K, Miyamoto A, Umeshita K, et al. Multicenter prospective randomized phase II study of antimicrobial prophylaxis in low-risk patients undergoing colon surgery. *Surg Today* 2010;40:954-7.  
[PUBMED](#) | [CROSSREF](#)
19. Yamaguchi K, Ishii Y, Tateda K, Iwata M, Watanabe N, Shinagawa M, et al. [Nationwide surveillance of parenteral antibiotics containing meropenem activities against clinically isolated strains in 2012]. *Jpn J Antibiot* 2014;67:73-107. Japanese.  
[PUBMED](#)
20. Henry MC, Walker A, Silverman BL, Gollin G, Islam S, Sylvester K, et al. Risk factors for the development of abdominal abscess following operation for perforated appendicitis in children: a multicenter case-control study. *Arch Surg* 2007;142:236-41; discussion 241.  
[PUBMED](#) | [CROSSREF](#)
21. St Peter SD, Adibe OO, Iqbal CW, Fike FB, Sharp SW, Juang D, et al. Irrigation versus suction alone during laparoscopic appendectomy for perforated appendicitis: a prospective randomized trial. *Ann Surg* 2012;256:581-5.  
[PUBMED](#) | [CROSSREF](#)
22. Boueil A, Guégan H, Colot J, D'Ortenzio E, Guerrier G. Peritoneal fluid culture and antibiotic treatment in patients with perforated appendicitis in a Pacific Island. *Asian J Surg* 2015;38:242-6.  
[PUBMED](#) | [CROSSREF](#)
23. Hughes WT, Armstrong D, Bodey GP, Bow EJ, Brown AE, Calandra T, et al. 2002 guidelines for the use of antimicrobial agents in neutropenic patients with cancer. *Clin Infect Dis* 2002;34:730-51.  
[PUBMED](#) | [CROSSREF](#)
24. Guillet-Caruba C, Cheikhelard A, Guillet M, Bille E, Descamps P, Yin L, et al. Bacteriologic epidemiology and empirical treatment of pediatric complicated appendicitis. *Diagn Microbiol Infect Dis* 2011;69:376-81.  
[PUBMED](#) | [CROSSREF](#)
25. Fallon SC, Hassan SF, Larimer EL, Rodriguez JR, Brandt ML, Wesson DE, et al. Modification of an evidence-based protocol for advanced appendicitis in children. *J Surg Res* 2013;185:273-7.  
[PUBMED](#) | [CROSSREF](#)
26. Dahlberg M, Almström M, Wester T, Svensson JF. Intraoperative cultures during appendectomy in children are poor predictors of pathogens and resistance patterns in cultures from postoperative abscesses. *Pediatr Surg Int* 2019;35:341-6.  
[PUBMED](#) | [CROSSREF](#)
27. The SML, Bakx R, Budding AE, de Meij TGI, van der Lee JH, Bunders MJ, et al. Microbiota of children with complex appendicitis: different composition and diversity of the microbiota in children with complex compared with simple appendicitis. *Pediatr Infect Dis J* 2019;38:1054-60.  
[PUBMED](#) | [CROSSREF](#)
28. Swidsinski A, Dörffel Y, Loening-Baucke V, Theissig F, Rückert JC, Ismail M, et al. Acute appendicitis is characterised by local invasion with *Fusobacterium nucleatum/necrophorum*. *Gut* 2011;60:34-40.  
[PUBMED](#) | [CROSSREF](#)
29. Zhong D, Brower-Sinning R, Firek B, Morowitz MJ. Acute appendicitis in children is associated with an abundance of bacteria from the phylum *Fusobacteria*. *J Pediatr Surg* 2014;49:441-6.  
[PUBMED](#) | [CROSSREF](#)
30. Jackson HT, Mongodin EF, Davenport KP, Fraser CM, Sandler AD, Zeichner SL. Culture-independent evaluation of the appendix and rectum microbiomes in children with and without appendicitis. *PLoS One* 2014;9:e95414.  
[PUBMED](#) | [CROSSREF](#)