

Original Article



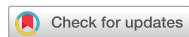

Features and Outcomes of Children with Ulcerative Colitis who Undergo a Diagnostic Change: A Single-Center Experience

Natsuki Ito ,^{1,2} Ichiro Takeuchi ,¹ Reiko Kyodo ,^{1,2} Yuri Hirano ,¹ Takuro Sato ,¹ Masaaki Usami ,¹ Hirotaka Shimizu ,¹ Toshiaki Shimizu ,² and Katsuhiko Arai ¹

¹Center for Pediatric Inflammatory Bowel Disease, Division of Gastroenterology, National Center for Child Health and Development, Tokyo, Japan

²Department of Pediatrics and Adolescent Medicine, Juntendo University Graduate School of Medicine, Tokyo, Japan

OPEN ACCESS

Received: Jan 14, 2021

Revised: Apr 7, 2021

Accepted: May 15, 2021

Correspondence to

Katsuhiko Arai

Center for Pediatric Inflammatory Bowel Disease, Division of Gastroenterology, National Center for Child Health and Development, 2-10-1 Okura, Setagaya, Tokyo 157-8535, Japan.
E-mail: arai-k@ncchd.go.jp

Copyright © 2021 by The Korean Society of Pediatric Gastroenterology, Hepatology and Nutrition

This is an open-access article distributed under the terms of the Creative Commons Attribution Non-Commercial License (<https://creativecommons.org/licenses/by-nc/4.0/>) which permits unrestricted non-commercial use, distribution, and reproduction in any medium, provided the original work is properly cited.

ORCID iDs

Natsuki Ito

<https://orcid.org/0000-0002-6415-9753>

Ichiro Takeuchi

<https://orcid.org/0000-0003-2198-913X>

Reiko Kyodo

<https://orcid.org/0000-0003-4420-4569>

Yuri Hirano

<https://orcid.org/0000-0002-8146-5648>

Takuro Sato

<https://orcid.org/0000-0003-2235-0581>

Masaaki Usami

<https://orcid.org/0000-0001-8206-1285>

ABSTRACT

Purpose: A change in diagnosis from ulcerative colitis (UC) to Crohn's disease (CD) has been reported in pediatric inflammatory bowel disease; however, only a few clinical characteristics and predictors of this diagnostic change have been reported. We aimed to describe the clinical characteristics of patients with UC who underwent a change in diagnosis to CD and identify variables associated with the change.

Methods: The medical records of pediatric patients with UC who were followed up at the National Center for Child Health and Development between 2006 and 2019 were retrospectively reviewed. Clinical data on disease phenotype, laboratory parameters, endoscopic findings, and treatment of patients whose diagnosis changed to CD (cCD) were compared to those of patients whose diagnosis remained UC (rUC).

Results: Among the 111 patients initially diagnosed with UC, 11 (9.9%) patients were subsequently diagnosed with CD during follow-up. There was no significant difference between the cCD and rUC groups in terms of sex, age at initial diagnosis, and the extent and severity of disease at initial diagnosis. Albumin and hemoglobin levels were significantly lower in the cCD group than in the rUC group. The proportion of patients who required biologics was significantly higher in the cCD group than in the rUC group ($p<0.05$).

Conclusion: Approximately 10% children initially diagnosed with UC were subsequently diagnosed with CD. Hypoalbuminemia and anemia at initial diagnosis and use of biologics could be predictors of this diagnostic change.

Keywords: Inflammatory bowel disease; Ulcerative colitis; Crohn disease; Pediatric; Diagnosis; Hemoglobins; Albumins; Biologics

INTRODUCTION

Ulcerative colitis (UC) and Crohn's disease (CD) are chronic inflammatory conditions of the gastrointestinal tract. Differentiating CD from UC is crucial for appropriate medical and surgical management of patients [1,2]. Some children with inflammatory bowel

Hiroataka Shimizu <https://orcid.org/0000-0001-7173-0420>Toshiaki Shimizu <https://orcid.org/0000-0003-0364-0022>Katsuhiro Arai <https://orcid.org/0000-0002-6440-4640>**Funding**

This work was supported in part by a Grant-in-Aid from the National Center for Child Health and Development from the Ministry of Health, Labour and Welfare, Japan (2019A-3 to KA).

Conflict of Interest

The authors have no financial conflicts of interest.

disease (IBD) do not show the typical endoscopic and histological findings of UC or CD, and up to 30% pediatric patients with IBD are diagnosed with IBD-unclassified (IBDU) [3-12]. The revised Porto criteria, the standardized diagnostic criteria for pediatric IBD, recommend using a combination of clinical symptoms, endoscopic findings, and histological findings for diagnosing IBD [13]. This emphasizes the importance of evaluating the upper gastrointestinal and small bowel regions beyond colonoscopy at initial diagnosis. Moreover, changes in diagnosis during follow-up have been reported in several studies on pediatric patients with IBD due to the development of small intestinal or perianal lesions and detection of epithelioid cell granulomas on histological analysis [3,4,8,9,11,12,14-16]. However, limited studies have revealed the clinical characteristics of patients whose diagnosis changed from UC to CD and the predictors of this diagnostic change. This study aimed to describe the clinical characteristics of pediatric patients whose diagnosis changed from UC to CD and identify the variables that could predict this diagnostic change.

MATERIALS AND METHODS

This study retrospectively reviewed the database and medical records of patients with IBD at the National Center for Child Health and Development (NCCHD), a tertiary children's hospital in Japan. Patients who were initially diagnosed with UC before the age of 18 years between August 2006 and August 2019 and followed up for >6 months were included in this study. The diagnosis of UC was based on the judgment of experienced physicians who were familiar with the revised Porto criteria [13]. Patients were categorized into two groups. The cCD group included patients whose diagnosis changed from UC to CD during follow-up and the rUC group included patients whose diagnosis remained UC. The Paris classification of the disease phenotype [17], laboratory data, endoscopic findings, and treatment were compared between the cCD and rUC groups. Clinical disease activity was assessed using the Pediatric Ulcerative Colitis Activity Index (PUCAI) [18] or weighted Pediatric Crohn's Disease Activity Index (wPCDAI) [19]. Remission after diagnostic change was defined as a PUCAI or wPCDAI score of <10.

This study was approved by the Institutional Review Board of the NCCHD (study #2020-017).

Statistical analysis

Continuous variables are described as medians with interquartile ranges, while discrete data are described as percentages. Fisher's exact test was used to evaluate differences in sex; the extent and severity of disease at initial diagnosis; and use of biologics, tacrolimus, and corticosteroids between the cCD and rUC groups. The Mann-Whitney *U*-test was used to assess differences in age at initial diagnosis, follow-up duration, and serological parameters between the cCD and rUC groups. Statistical significance was set at $p < 0.05$. All statistical analyses were performed using Stata 15 (College Station, TX, USA) and the EZR software system (Saitama Medical Center, Jichi Medical University, Saitama, Japan) [20].

RESULTS

Among the 111 patients with pediatric-onset UC, 11 (9.9%) were subsequently diagnosed with CD during follow-up. Five patients were initially diagnosed with UC at our center, and six patients were initially diagnosed with UC at the referring hospitals. The clinical

Table 1. Patient characteristics

Characteristic	cCD (n=11)	rUC (n=100)	p-value
Male	5 (45.5)	47 (47.0)	>0.999
Age at initial diagnosis (yr)	9 (6–13)	11 (0.5–17)	0.485
Duration of follow up (mo)	40 (21–37)	60 (6–140)	0.767
E4 at initial diagnosis	9 (81.8)	68 (68.0)	0.498
S1 at initial diagnosis	3 (27.3)	24 (24.0)	0.727
Biologic use	7 (63.6)	32 (32.0)	0.048
Tacrolimus use	4 (36.4)	17 (17.0)	0.215
Corticosteroid use	9 (81.8)	51 (51.0)	0.061

Values are presented as number (%) or mean (range).

Fisher's exact test, Mann-Whitney test.

cCD: patients with ulcerative colitis whose diagnosis changed to Crohn's disease, rUC: patients with ulcerative colitis whose diagnosis remained ulcerative colitis, E4: pancolitis (proximal to the hepatic flexure) based on the Paris classification, S1: pediatric ulcerative colitis activity index (PUCAI) >65.

characteristics of the cCD and rUC groups are shown in **Table 1**. There was no significant difference between the cCD and rUC groups in terms of sex, age at initial diagnosis, follow-up duration, and the extent and severity of disease at initial diagnosis. However, the proportion of patients who required biologics was significantly higher in the cCD group than in the rUC group ($p<0.05$). The use of corticosteroids ($p=0.061$) was significantly higher in the cCD group than in the rUC group. No extraintestinal manifestations were observed in cCD group. A comparison of laboratory data at initial diagnosis between the cCD and rUC groups is shown in **Fig. 1**. Albumin and hemoglobin levels were significantly lower in the cCD group than in the rUC group ($p<0.05$). The disease characteristics at diagnosis and clinical course of each patient whose diagnosis changed to CD are summarized in **Table 2**, including indications for follow-up endoscopic examinations and findings for a definitive CD diagnosis. Capsule endoscopy identified jejunal and ileal ulcerations in all 11 patients. The entire gastrointestinal tract was evaluated when terminal ileal lesions or duodenal lesions were identified on surveillance ileocolonoscopy or when upper gastrointestinal symptoms

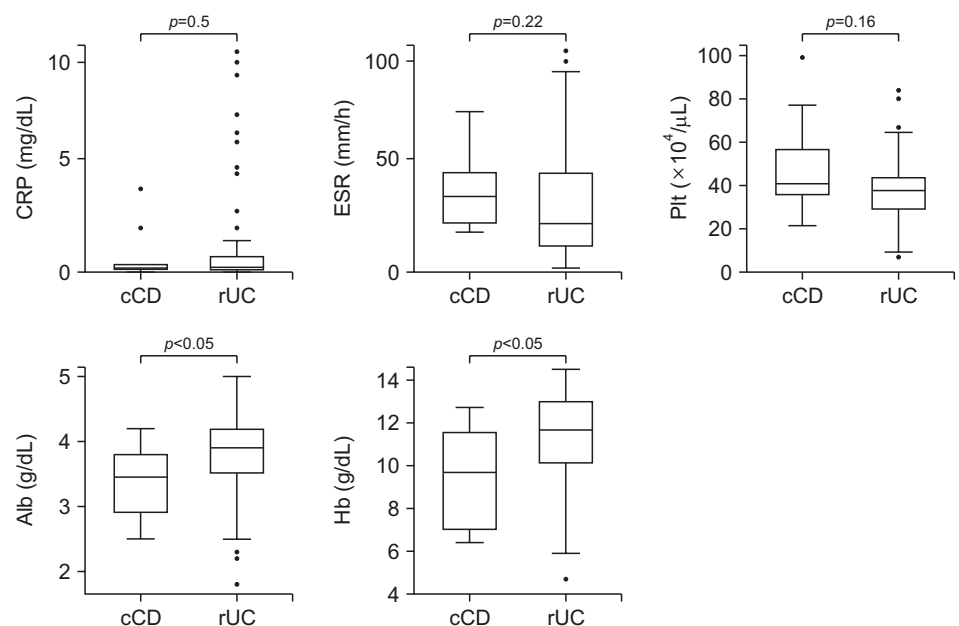

**Fig. 1.** Laboratory data of the cCD and rUC groups at initial diagnosis.

cCD: patients with ulcerative colitis whose diagnosis changed to Crohn's disease, rUC: patients with ulcerative colitis whose diagnosis remained ulcerative colitis, CRP: C-reactive protein, ESR: erythrocyte sedimentation rate, Plt: platelet, Alb: albumin, Hb: hemoglobin.

Table 2. Characteristics of inflammatory bowel disease at initial diagnosis and clinical course in patients whose diagnosis changed to CD

No.	Age at initial diagnosis (yr)	Hospital at initial diagnosis	Characteristics of UC at initial diagnosis		Studies performed	Disease extent/Severity	Duration until the change in diagnosis (yr)	PUCAI at diagnostic change	Findings and manifestations for change in diagnosis to CD		Characteristics of CD at change in diagnosis		Treatment		Disease activity at final visit
			Initial symptoms	Diagnosis					Indication for follow-up study	Findings for definitive diagnosis of CD	Location	Behavior	Before change in diagnosis	Change in treatment after diagnostic change	
1	7	NCCHD	Abdominal pain, diarrhea, bloody stool	CS/EGD/CE	E3/S0	2	5	Surveillance	Jejunum and ileal ulcers	Jejunum and ileal ulcers	L3+L4a+L4b	B1	5-ASA	Elemental diet	Remission
2	8	NCCHD	Abdominal pain, diarrhea, bloody stool	CS/EGD/CE SBFT	E4/S0	1	40	Surveillance	Jejunum and ileal ulcers/granuloma on duodenal biopsy	Jejunum and ileal ulcers	L3+L4a+L4b	B1	5-ASA, PSL	ADA, AZA	Remission
3	13	NCCHD	Diarrhea, bloody stool	CS/EGD/CE	E4/S0	2	0	Surveillance	Jejunum and ileal ulcers	Jejunum and ileal ulcers	L3+L4a	B1	5-ASA, PSL, AZA, IFX	UST	Remission
4	13	NCCHD	Diarrhea, bloody stool	CS/EGD/CE	E4/S1	1	60	Relapse of symptoms	Jejunum and ileal ulcers	Jejunum and ileal ulcers	L3+L4a+L4b	B1	5-ASA, PSL, AZA, GLM	IFX→UST	Remission
5	13	NCCHD	Diarrhea, bloody stool	CS/EGD/CE	E4/S0	1	50	Relapse of symptoms	Jejunum and ileal ulcers/granuloma on gastric biopsy	Jejunum and ileal ulcers	L3+L4a+L4b	B1	5-ASA, PSL	IFX, AZA	Remission
6	6	Referring hospital	N/A	CS	E4/S0	2	10	Relapse of symptoms	Jejunum and ileal ulcers	Jejunum and ileal ulcers	L3	B1	5-ASA, PSL, AZA, Tac, IFX, GLM	UST	Remission
7	8	Referring hospital	Diarrhea, bloody stool	CS	E4/S0	4	20	Surveillance	Jejunum and ileal ulcers	Jejunum and ileal ulcers	L2+L4a	B1	5-ASA, PSL, AZA, IFX, GLM	UST	Not remission (PCDAI: 7.5)
8	9	Referring hospital	Diarrhea, bloody stool	CS	E4/S1	2	0	Relapse of symptoms	Jejunum and ileal ulcers	Jejunum and ileal ulcers	L3+L4a+L4b	B1	5-ASA, PSL, AZA, Tac, IFX	Dose escalation of IFX	Remission
9	9	Referring hospital	Diarrhea, bloody stool	CS	E2/S0	7	0	Surveillance	Jejunum and ileal ulcers	Jejunum and ileal ulcers	L3+L4a+L4b	B1	5-ASA for UC	5-ASA for CD	Remission
10	10	Referring hospital	Diarrhea, bloody stool	CS	E4/S0	1	0	Perianal lesion	Jejunum and ileal ulcers/perianal lesion	Jejunum and ileal ulcers/perianal lesion	L3+L4b	B1+p	5-ASA, PSL, AZA, Tac, IFX	Dose escalation of IFX	Not remission (PCDAI: 50)
11	13	Referring hospital	Diarrhea, bloody stool	CS	E4/S1	8	0	Perianal lesion	Jejunum and ileal ulcers/perianal lesion/linear ulceration and cobble stoning	Jejunum and ileal ulcers/perianal lesion/linear ulceration and cobble stoning	L3	B1+p	5-ASA, PSL, AZA, Tac, IFX	Dose escalation of IFX	Remission

CD: Crohn's disease, UC: ulcerative colitis, PUCAI: Pediatric Ulcerative Colitis Activity Index, NCCHD: National Center for Child Health and Development, CS: colonoscopy, EGD: esophagogastroduodenoscopy, CE: capsule endoscopy, SBFT: small bowel follow through, E2: left sided ulcerative colitis (distal to the splenic flexure), based on the Paris classification, E3: extensive (distal to the hepatic flexure) based on the Paris classification, E4: pancolitis (proximal to the hepatic flexure) based on the Paris classification, S0: pediatric ulcerative colitis activity index (PUCAI) ≤60, S1: pediatric ulcerative colitis activity index (PUCAI) ≥65, L2: colonic, based on the Paris classification, L3: ileocolonic based on the Paris classification, L4a: upper disease proximal to the ligament of Treitz based on the Paris classification, L4b: upper disease distal to the ligament of Treitz and proximal to the distal third of the ileum based on the Paris classification, B1: non-stricturing and non-penetrating based on the Paris classification, p: perianal disease modifier, based on the Paris classification, 5-ASA: 5-aminosalicylic acid, PSL: prednisolone, AZA: azathioprine, Tac: tacrolimus, ADA: adalimumab, IFX: infliximab, GLM: golimumab, UST: ustekinumab, PCDAI: Pediatric Crohn's Disease Activity Index.

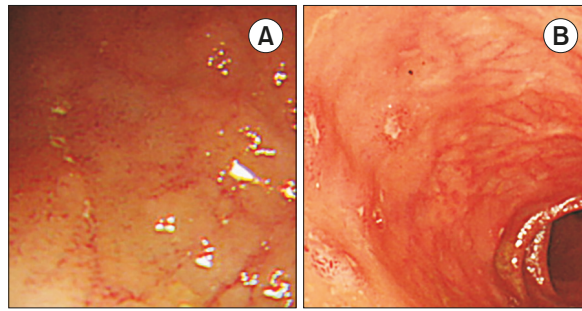

Fig. 2. Endoscopic findings of the terminal ileum (case 11). (A) Normal mucosal findings of the terminal ileum on transfer to our institution. (B) Findings of terminal ileal ulcers when perianal lesion appeared.

were present. Endoscopic images of the normal terminal ileum when case 11 was transferred to our center and terminal ileal ulcers during the follow-up were shown in **Fig. 2**. Although we reviewed the endoscopic images at initial diagnosis in patients whose diagnosis changed to CD, there were no typical CD phenotypes, such as cobblestone appearance or longitudinal ulcers. There were no atypical phenotypes of UC, such as rectal sparing, cecal patch, backwash ileitis, or upper gastrointestinal lesions. However, not all patients in the cCD group underwent esophagogastroduodenoscopy. The histopathological findings at initial diagnosis in the cCD group were consistent with UC based on the revised Porto criteria. None of the patients initially had granulomas; however, granulomas were observed in two patients during follow-up. Five patients were not in clinical remission at the time of the diagnostic change. After the diagnostic change, biologics were introduced or changed in two and three patients, respectively. These changes in management resulted in remission in nine (82%) patients at the final follow-up.

DISCUSSION

This study identified the clinical characteristics of patients whose diagnosis changed from UC to CD in our single-center pediatric IBD cohort. The patients developed atypical manifestations or findings of UC, raising suspicion of CD during follow-up. Re-evaluation led to the diagnostic change to CD and subsequent adjustment of treatment. The extent of UC at initial diagnosis was not significantly different between the cCD and rUC groups. However, hypoalbuminemia and anemia at initial diagnosis and use of biologics during the disease course may be good predictors of the change in diagnosis. In addition, patients whose diagnosis changed to CD appeared to require more intensive treatment during the clinical course; thus, CD should be considered in patients with UC who require intensive management.

Differentiating CD from UC can be challenging, and 6–30% patients with pediatric IBD are diagnosed with IBDU [3–12], which represents a UC-like disease accompanied by features suggestive of CD. Thus, 2–45% patients with UC and IBDU undergo a diagnostic change to CD during follow-up [3,4,8,11,12,15,16]. In a prospective study in Norway, the diagnosis of UC was changed to CD in 14% patients during the 5-year follow-up [3]. However, these previous studies did not describe the clinical characteristics of such patients. Our study showed that approximately 10% patients initially diagnosed with UC underwent a change in diagnosis to CD during follow-up, which is consistent with findings of previous studies. Further, in our study, half of the patients whose diagnosis was changed to CD underwent

whole bowel evaluation with small intestinal imaging at initial diagnosis, and their disease extended to the small intestine during follow-up.

In contrast, the upper gastrointestinal tract or the small intestine were not examined at initial diagnosis in the other half of patients, including those with a change in diagnosis after >5 years. We could not determine whether the disease involved the small intestine at the initial diagnosis. Therefore, clinicians should be aware of the possible diagnostic change from UC to CD and consider evaluating the entire gastrointestinal tract at initial diagnosis, as recommended by the revised Porto criteria [13]. At initial diagnosis, there were no atypical UC phenotypes and no findings predictive of change to CD; therefore, the diagnosis could be changed to CD even if initial endoscopic findings are typical of UC. Capsule endoscopy was introduced in our institution in 2013, and all, except one patient, were diagnosed with CD after that. Although gastroduodenal lesions on esophagogastroduodenoscopy or terminal ileal lesions on ileocolonoscopy raise the suspicion of CD, capsule endoscopy appears to be an important diagnostic tool for accurate pediatric IBD diagnosis.

A recently genetic association study and systematic review of the epidemiology, serology, and microbiology of IBD has shown that isolated colonic CD could be an intermediate between ileal CD and UC [21,22]. The Pediatric IBD Porto group have developed new criteria, the “PIBD-Classes,” to differentiate pediatric IBD into five categories to standardize the classification of subtypes—typical UC, atypical UC, IBDU, colonic CD, and CD [23-25]. Evaluation of the entire gastrointestinal tract has become more important, and recent advances in imaging studies and endoscopic devices can help clinicians in examining the small intestine [26-28]. In our study, four of five patients who had not achieved clinical remission at the time of diagnosis achieved it after the diagnostic change by optimizing CD treatment, including switching one biologic to another. Thus, changing the diagnosis can lead to a better prognosis. With the emergence of new biologics for IBD [29-32], appropriate classification of IBD is crucial for medical management and clinical trials.

A few studies have identified the predictors of the diagnostic change from UC to CD at initial diagnosis. Melmed et al. [33] have shown that initial presentation with non-bloody diarrhea, weight loss $\geq 10\%$, and greater disease extent at initial colonoscopy can predict the diagnostic change in adults with IBD. In our study, not all initial symptoms could be investigated due to missing data in some medical records of patients, especially those of patients diagnosed at referring hospitals. In our study, there was no significant difference in the proportion of patients with pancolitis between the cCD and rUC groups. One of the reasons for this discrepancy between previous studies and ours may be that pancolitis at initial diagnosis is more common in pediatric patients with UC than in adult patients [34]. In addition, a higher frequency of use of biologics has been reported for CD than for UC [35], which is consistent with our findings.

Laboratory parameters have not been established as predictors of the diagnostic change from UC to CD. However, the trends of some parameters in pediatric patients with IBD have been reported to differ between UC and CD at initial diagnosis. Patients with CD have lower albumin and hemoglobin levels and higher erythrocyte sedimentation rates, C-reactive protein levels, and platelet counts than those with UC [36-39]. In our study, laboratory parameters were compared between the cCD and rUC groups. Hypoalbuminemia and anemia at initial diagnosis were associated with a future change in diagnosis from UC to CD in pediatric patients. This result is similar to the findings of a previous study, which

reported that hypoalbuminemia could be a predictor of the diagnostic change from IBDU to CD [12]. Other studies have emphasized that differences in laboratory parameters could be affected by the distribution and severity of disease [37,39]. Mack et al. [38] have reported that patients with colon-only CD are more likely to show normal laboratory parameters than those with CD involving the small intestine or the upper gastrointestinal tract. In our study, no significant differences were observed between the rUC and cCD groups in terms of erythrocyte sedimentation rates, platelet counts, and C-reactive protein levels, possibly because the disease severity at initial diagnosis was similar between groups. Although further studies to analyze these laboratory parameters according to disease location, disease severity, age at onset, and duration from onset to diagnosis are required for more precise evaluation, a change in diagnosis should be considered for children with UC who present with hypoalbuminemia and anemia.

The limitations of this study are its retrospective nature and inclusion of a relatively small number of patients from a single institution. Individualized endoscopy timing may have led to a selection bias. The mode of diagnosis and follow-up evaluation cannot be standardized because of the retrospective nature of the study. Furthermore, the follow-up duration varied between patients, and a longer follow-up period could have identified more patients with UC whose diagnosis changed to CD. We did not determine the precise diagnostic criteria for IBDU; therefore, the cCD group may have included patients with IBDU, particularly those with incomplete data on initial diagnostic workups. Despite these limitations, the findings of our study are valuable to identify pediatric patients with UC whose diagnosis needs to be carefully re-evaluated as appropriate diagnosis can lead to better outcomes for vulnerable pediatric patients with IBD. A multicenter prospective study with a longer follow-up period should be conducted to determine the potential need for the diagnostic change from UC to CD.

In conclusion, a possible change in diagnosis from UC to CD in pediatric patients with IBD should be considered, particularly for patients who initially present with hypoalbuminemia and anemia. Extensive examination of the entire gastrointestinal tract at initial diagnosis and periodic re-evaluation during follow-up for patients with UC is essential for accurate diagnosis and effective management with better outcomes.

REFERENCES

1. Ungaro R, Mehandru S, Allen PB, Peyrin-Biroulet L, Colombel JF. Ulcerative colitis. *Lancet* 2017;389:1756-70.
[PUBMED](#) | [CROSSREF](#)
2. Torres J, Mehandru S, Colombel JF, Peyrin-Biroulet L. Crohn's disease. *Lancet* 2017;389:1741-55.
[PUBMED](#) | [CROSSREF](#)
3. Størdal K, Jahnsen J, Bentsen BS, Moum B. Pediatric inflammatory bowel disease in southeastern Norway: a five-year follow-up study. *Digestion* 2004;70:226-30.
[PUBMED](#) | [CROSSREF](#)
4. Carvalho RS, Abadom V, Dilworth HP, Thompson R, Oliva-Hemker M, Cuffari C. Indeterminate colitis: a significant subgroup of pediatric IBD. *Inflamm Bowel Dis* 2006;12:258-62.
[PUBMED](#) | [CROSSREF](#)
5. Van Limbergen J, Russell RK, Drummond HE, Aldhous MC, Round NK, Nimmo ER, et al. Definition of phenotypic characteristics of childhood-onset inflammatory bowel disease. *Gastroenterology* 2008;135:1114-22.
[PUBMED](#) | [CROSSREF](#)
6. Romano C, Famiani A, Gallizzi R, Comito D, Ferrau' V, Rossi P. Indeterminate colitis: a distinctive clinical pattern of inflammatory bowel disease in children. *Pediatrics* 2008;122:e1278-81.
[PUBMED](#) | [CROSSREF](#)

7. Prenzel F, Uhlig HH. Frequency of indeterminate colitis in children and adults with IBD - a metaanalysis. *J Crohn's Colitis* 2009;3:277-81.
[PUBMED](#) | [CROSSREF](#)
8. Abraham BP, Mehta S, El-Serag HB. Natural history of pediatric-onset inflammatory bowel disease: a systematic review. *J Clin Gastroenterol* 2012;46:581-9.
[PUBMED](#) | [CROSSREF](#)
9. Winter DA, Karolewska-Bochenek K, Lazowska-Przeorek I, Lionetti P, Mearin ML, Chong SK, et al. Pediatric IBD-unclassified is less common than previously reported; results of an 8-year audit of the EUROKIDS registry. *Inflamm Bowel Dis* 2015;21:2145-53.
[PUBMED](#) | [CROSSREF](#)
10. Müller KE, Lakatos PL, Arató A, Kovács JB, Várkonyi Á, Szücs D, et al. Incidence, Paris classification, and follow-up in a nationwide incident cohort of pediatric patients with inflammatory bowel disease. *J Pediatr Gastroenterol Nutr* 2013;57:576-82.
[PUBMED](#) | [CROSSREF](#)
11. Malaty HM, Mehta S, Abraham B, Garnett EA, Ferry GD. The natural course of inflammatory bowel disease-indeterminate from childhood to adulthood: within a 25 year period. *Clin Exp Gastroenterol* 2013;6:115-21.
[PUBMED](#) | [CROSSREF](#)
12. Rinawi F, Assa A, Eliakim R, Mozer-Glassberg Y, Nachmias Friedler V, Niv Y, et al. The natural history of pediatric-onset IBD-unclassified and prediction of Crohn's disease reclassification: a 27-year study. *Scand J Gastroenterol* 2017;52:558-63.
[PUBMED](#) | [CROSSREF](#)
13. Levine A, Koletzko S, Turner D, Escher JC, Cucchiara S, de Ridder L, et al. ESPGHAN revised porto criteria for the diagnosis of inflammatory bowel disease in children and adolescents. *J Pediatr Gastroenterol Nutr* 2014;58:795-806.
[PUBMED](#) | [CROSSREF](#)
14. Joossens S, Reinisch W, Vermeire S, Sendid B, Poulain D, Peeters M, et al. The value of serologic markers in indeterminate colitis: a prospective follow-up study. *Gastroenterology* 2002;122:1242-7.
[PUBMED](#) | [CROSSREF](#)
15. Mamula P, Telega GW, Markowitz JE, Brown KA, Russo PA, Piccoli DA, et al. Inflammatory bowel disease in children 5 years of age and younger. *Am J Gastroenterol* 2002;97:2005-10.
[PUBMED](#) | [CROSSREF](#)
16. Alexander F, Sarigol S, DiFiore J, Stallion A, Cotman K, Clark H, et al. Fate of the pouch in 151 pediatric patients after ileal pouch anal anastomosis. *J Pediatr Surg* 2003;38:78-82.
[PUBMED](#) | [CROSSREF](#)
17. Levine A, Griffiths A, Markowitz J, Wilson DC, Turner D, Russell RK, et al. Pediatric modification of the Montreal classification for inflammatory bowel disease: the Paris classification. *Inflamm Bowel Dis* 2011;17:1314-21.
[PUBMED](#) | [CROSSREF](#)
18. Turner D, Otley AR, Mack D, Hyams J, de Bruijne J, Uusoue K, et al. Development, validation, and evaluation of a pediatric ulcerative colitis activity index: a prospective multicenter study. *Gastroenterology* 2007;133:423-32.
[PUBMED](#) | [CROSSREF](#)
19. Turner D, Griffiths AM, Walters TD, Seah T, Markowitz J, Pfefferkorn M, et al. Mathematical weighting of the pediatric Crohn's disease activity index (PCDAI) and comparison with its other short versions. *Inflamm Bowel Dis* 2012;18:55-62.
[PUBMED](#) | [CROSSREF](#)
20. Kanda Y. Investigation of the freely available easy-to-use software 'EZ' for medical statistics. *Bone Marrow Transplant* 2013;48:452-8.
[PUBMED](#) | [CROSSREF](#)
21. Cleynen I, Boucher G, Jostins L, Schumm LP, Zeissig S, Ahmad T, et al. Inherited determinants of Crohn's disease and ulcerative colitis phenotypes: a genetic association study. *Lancet* 2016;387:156-67.
22. Subramanian S, Ekblom A, Rhodes JM. Recent advances in clinical practice: a systematic review of isolated colonic Crohn's disease: the third IBD? *Gut* 2017;66:362-81.
23. Birimberg-Schwartz L, Zucker DM, Akriv A, Cucchiara S, Cameron FL, Wilson DC, et al. Development and validation of diagnostic criteria for IBD subtypes including IBD-unclassified in children: a multicentre study from the Pediatric IBD Porto Group of ESPGHAN. *J Crohn's Colitis* 2017;11:1078-84.
[PUBMED](#) | [CROSSREF](#)
24. Turner D, Ruemmele FM, Orlanski-Meyer E, Griffiths AM, de Carpi JM, Bronsky J, et al. Management of paediatric ulcerative colitis, part 1: ambulatory care-an evidence-based guideline from European Crohn's

- and Colitis Organization and European Society of Paediatric Gastroenterology, Hepatology and Nutrition. *J Pediatr Gastroenterol Nutr* 2018;67:257-91.
[PUBMED](#) | [CROSSREF](#)
25. Ledder O, Sonnino M, Birimberg-Schwartz L, Escher JC, Russell RK, Orlanski-Meyer E, et al. Appraisal of the PIBD-classes criteria: a multicenter validation. *J Crohn's Colitis* 2020;14:1672-9.
[PUBMED](#) | [CROSSREF](#)
 26. Triester SL, Leighton JA, Leontiadis GI, Gurudu SR, Fleischer DE, Hara AK, et al. A meta-analysis of the yield of capsule endoscopy compared to other diagnostic modalities in patients with non-stricturing small bowel Crohn's disease. *Am J Gastroenterol* 2006;101:954-64.
[PUBMED](#) | [CROSSREF](#)
 27. Cohen SA, Gralnek IM, Ephrath H, Saripkin L, Meyers W, Sherrod O, et al. Capsule endoscopy may reclassify pediatric inflammatory bowel disease: a historical analysis. *J Pediatr Gastroenterol Nutr* 2008;47:31-6.
[PUBMED](#) | [CROSSREF](#)
 28. Greer MC. Paediatric magnetic resonance enterography in inflammatory bowel disease. *Eur J Radiol* 2018;102:129-37.
[PUBMED](#) | [CROSSREF](#)
 29. Feagan BG, Sandborn WJ, Gasink C, Jacobstein D, Lang Y, Friedman JR, et al. Ustekinumab as induction and maintenance therapy for Crohn's disease. *N Engl J Med* 2016;375:1946-60.
[PUBMED](#) | [CROSSREF](#)
 30. Sandborn WJ, Feagan BG, Rutgeerts P, Hanauer S, Colombel JF, Sands BE, et al. Vedolizumab as induction and maintenance therapy for Crohn's disease. *N Engl J Med* 2013;369:711-21.
[PUBMED](#) | [CROSSREF](#)
 31. Feagan BG, Rutgeerts P, Sands BE, Hanauer S, Colombel JF, Sandborn WJ, et al. Vedolizumab as induction and maintenance therapy for ulcerative colitis. *N Engl J Med* 2013;369:699-710.
[PUBMED](#) | [CROSSREF](#)
 32. Sandborn WJ, Su C, Sands BE, D'Haens GR, Vermeire S, Schreiber S, et al. Tofacitinib as induction and maintenance therapy for ulcerative colitis. *N Engl J Med* 2017;376:1723-36.
[PUBMED](#) | [CROSSREF](#)
 33. Melmed GY, Elashoff R, Chen GC, Nastaskin I, Papadakis KA, Vasilias EA, et al. Predicting a change in diagnosis from ulcerative colitis to Crohn's disease: a nested, case-control study. *Clin Gastroenterol Hepatol* 2007;5:602-8; quiz 525.
[PUBMED](#) | [CROSSREF](#)
 34. Jakobsen C, Bartek J Jr, Wewer V, Vind I, Munkholm P, Groen R, et al. Differences in phenotype and disease course in adult and paediatric inflammatory bowel disease--a population-based study. *Aliment Pharmacol Ther* 2011;34:1217-24.
[PUBMED](#) | [CROSSREF](#)
 35. Yu H, MacIsaac D, Wong JJ, Sellers ZM, Wren AA, Bensen R, et al. Market share and costs of biologic therapies for inflammatory bowel disease in the USA. *Aliment Pharmacol Ther* 2018;47:364-70.
[PUBMED](#) | [CROSSREF](#)
 36. Weinstein TA, Levine M, Pettei MJ, Gold DM, Kessler BH, Levine JJ. Age and family history at presentation of pediatric inflammatory bowel disease. *J Pediatr Gastroenterol Nutr* 2003;37:609-13.
[PUBMED](#) | [CROSSREF](#)
 37. Tsampalieros A, Griffiths AM, Barrowman N, Mack DR. Use of C-reactive protein in children with newly diagnosed inflammatory bowel disease. *J Pediatr* 2011;159:340-2.
[PUBMED](#) | [CROSSREF](#)
 38. Mack DR, Langton C, Markowitz J, LeLeiko N, Griffiths A, Bousvaros A, et al. Laboratory values for children with newly diagnosed inflammatory bowel disease. *Pediatrics* 2007;119:1113-9.
[PUBMED](#) | [CROSSREF](#)
 39. Takaki Y, Mizuochi T, Eda K, Ishihara J, Yamashita Y. Laboratory values in Japanese children with newly diagnosed inflammatory bowel disease. *Pediatr Int* 2019;61:720-5.
[PUBMED](#) | [CROSSREF](#)