

Condylar jugular diverticulum: A report of 3 cases

Rohan Jagtap^{1,*}, Taggreed Wazzan¹, Matthew Hansen¹, Deeba Kashtwari¹

¹Department of Oral and Maxillofacial Radiology, College of Dentistry, University of Florida, Gainesville, FL, USA

ABSTRACT

Jugular bulb diverticulum is an irregular extension of the jugular bulb into the temporal bone that may be symptomatic or asymptomatic. The jugular bulb has rarely been reported to extend into the occipital condyle; such extension is termed a condylar jugular diverticulum and is characterized as a defect in the occipital condyle contiguous with the jugular bulb. This report details 3 cases of condylar jugular diverticulum. Extension of the jugular bulb into the ipsilateral occipital condyle was noted as an incidental finding on cone-beam computed tomographic (CBCT) images of 3 patients. All 3 patients were asymptomatic, and this finding was unrelated to the initial area of interest. CBCT use is becoming ubiquitous in dentistry, as it allows 3-dimensional evaluation, unlike conventional radiography. Proper interpretation of the entire CBCT is essential, and recognition of the indicators of condylar jugular diverticulum may prevent misdiagnosis of this rare entity. (*Imaging Sci Dent* 2019; 49: 251-6)

KEY WORDS: Radiology; Cone-Beam Computed Tomography; Growth and Development; Jugular Veins; Diverticulum; Temporal Bone

The jugular bulb is a confluence of the lateral dural venous sinuses that pass through the jugular foramen. The transverse and sigmoid sinuses provide the majority of the bulb's venous inflow, and the internal jugular vein provides its main outflow.^{1,2} The jugular bulb passes through the jugular foramen of the posterior cranial fossa and drains extracranially to the internal jugular vein.³ The jugular bulb is not present at birth; development of the bulb occurs in childhood, especially during the first 2 years of life. Once a child has the ability to stay upright, an erect posture causes the ascending negative pulse waves originating from the right atrium to be transmitted rostrally into the jugular sinus, leading to the dilation or formation of the jugular bulb.⁴ Growth of the jugular bulb continues until completion in adulthood.

The most common abnormalities of the jugular bulb are high-riding jugular bulb and jugular bulb diverticulum, the causes of which are poorly understood. Many factors are thought to impact the exact size and position of the bulb, including postnatal events, blood flow, mastoid pneumati-

zation, and flow dynamics.² Abnormal blood flow, whether hypertension or turbulence, is suggested as a common contributing factor to these 2 abnormalities.⁴ The vestibular aqueduct, facial nerve, and posterior semicircular canal may all be affected by such abnormalities.³

Jugular bulb diverticulum is an irregular extension of the jugular bulb that expands to the superior surface of the petrous bone, middle ear cavity, endolymphatic duct, or vestibular aqueduct.⁵ The pathophysiology of jugular bulb diverticulum formation is relatively unknown.⁴ Depending on its location and size, a diverticulum may be symptomatic or asymptomatic.⁵ In rare cases, the jugular bulb may extend into the occipital condyle; this is termed a condylar jugular diverticulum.⁶

This report presents a series of condylar jugular diverticula that were discovered as incidental findings on cone-beam computed tomographic (CBCT) images.

Case Report

Case 1

A 60-year-old woman presented to her general dentist complaining of dental pain related to an endodontically treated right mandibular second molar. The clinician per-

Received May 8, 2019; Revised June 5, 2019; Accepted June 19, 2019

*Correspondence to : Dr. Rohan Jagtap

Department of Oral and Maxillofacial Radiology, College of Dentistry, University of Florida, 1395 Center Drive, Room D8-6, Gainesville, FL 32610, USA
Tel) 1-352-273-6697, E-mail) drohanjagtap@gmail.com

Copyright © 2019 by Korean Academy of Oral and Maxillofacial Radiology

This is an Open Access article distributed under the terms of the Creative Commons Attribution Non-Commercial License (<http://creativecommons.org/licenses/by-nc/3.0>) which permits unrestricted non-commercial use, distribution, and reproduction in any medium, provided the original work is properly cited.

Imaging Science in Dentistry · pISSN 2233-7822 eISSN 2233-7830

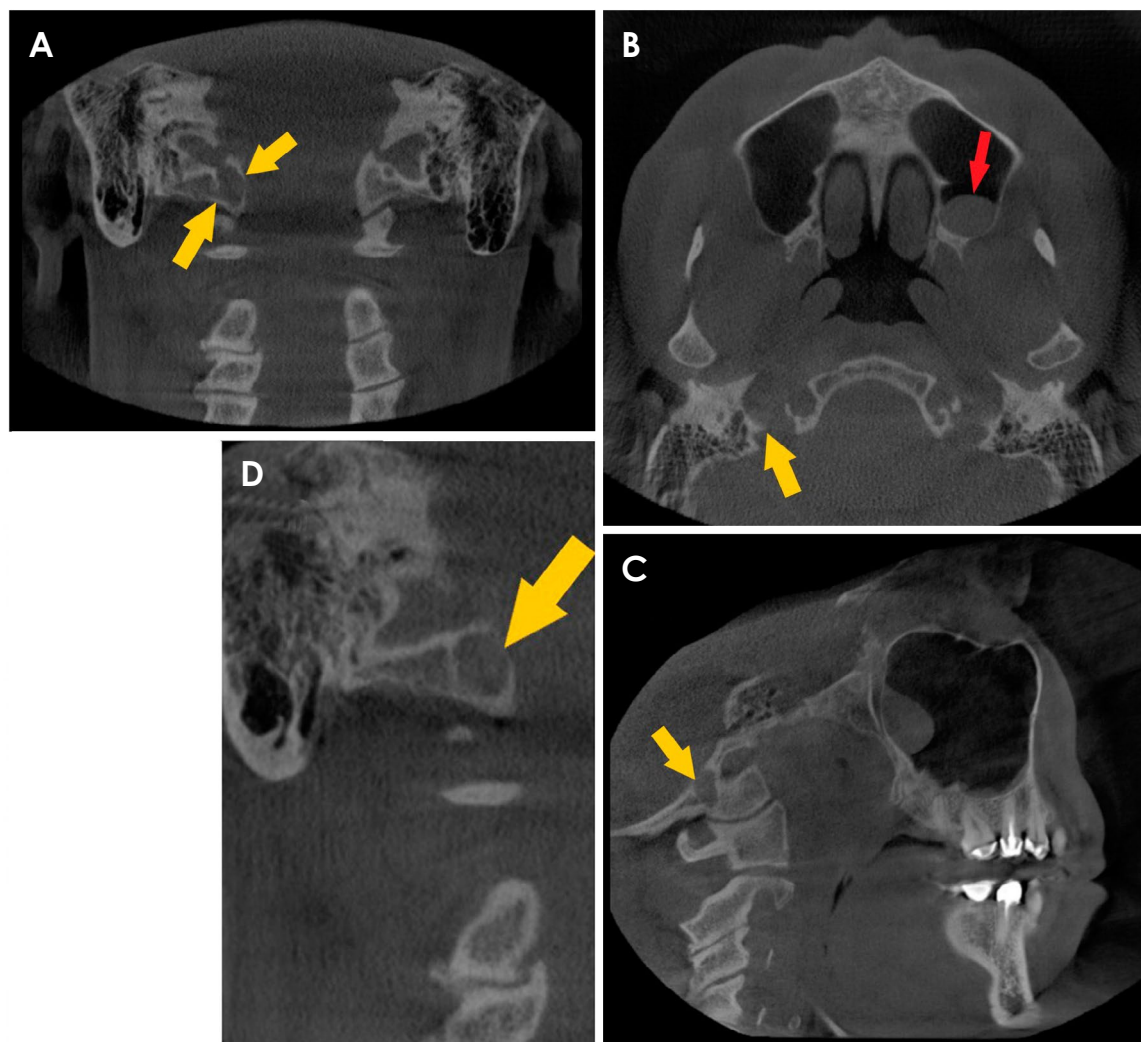

Fig. 1. A. A coronal cone-beam computed tomographic (CBCT) image demonstrates extension of the right jugular bulb into the ipsilateral occipital condyle. B. An axial CBCT image depicts maintenance of the jugular spine (large arrow) and a mucus retention pseudocyst in the left maxillary sinus as an incidental finding (small arrow). C. A sagittal CBCT image shows irregular expansion of the jugular bulb into the occipital condyle. D. A sagittal CBCT image indicates a dilated jugular bulb.

formed a CBCT scan to evaluate the right posterior mandible in an attempt to identify the source of the patient’s pain. The volume of the scan extended from the level of the frontal bone to C4. The study was then referred to the Department of Oral and Maxillofacial Radiology at the University of Florida College of Dentistry (UFCOD) for radiographic interpretation of the right mandible and a general review.

The coronal view of the CBCT scan demonstrated a well-defined corticated defect that extended medially and inferiorly from the right jugular bulb into the ipsilateral occipital condyle. No evidence of bone destruction was visible (Fig. 1A). The axial view showed that a jugular spine was maintained, and a mucus retention pseudocyst

was incidentally noted in the left maxillary sinus (Fig. 1B). A sagittal CBCT image depicted an irregular expansion of the jugular bulb into the occipital condyle, as well as mucositis and a mucus retention pseudocyst in the left maxillary sinus (Fig. 1C). A sagittal image also displayed signs of a dilated jugular bulb with no mass effect on adjacent structures. The mastoid air cells appeared well-aerated (Fig. 1D). The patient had no history of jugular foramen syndrome that would suggest a space-occupying mass in the vicinity. The radiographic appearance was consistent with condylar jugular diverticulum.

Case 2

A 45-year-old woman visited her new dentist with a

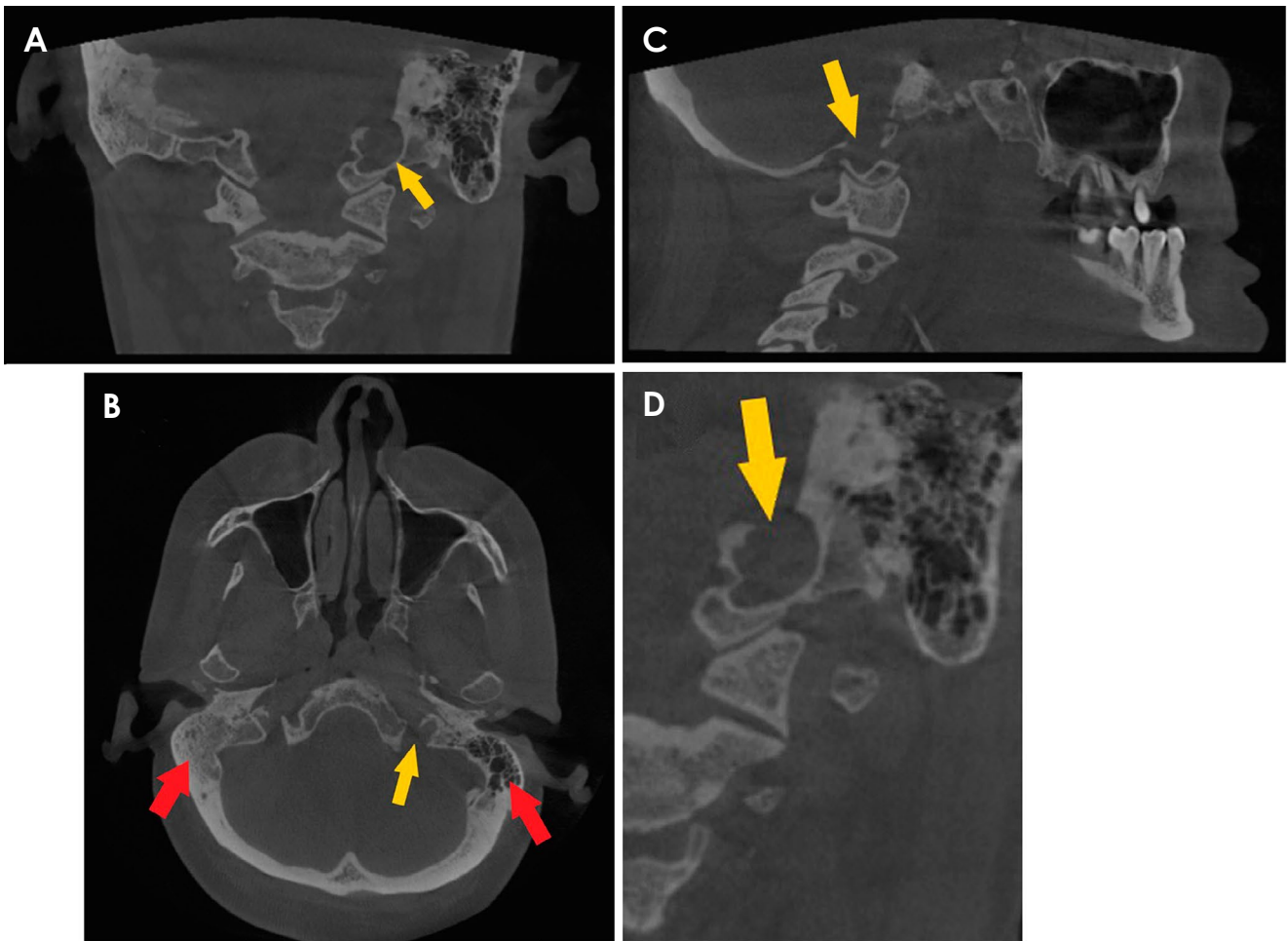

Fig. 2. A. A coronal cone-beam computed tomographic (CBCT) image depicts extension of the left jugular bulb into the ipsilateral occipital condyle. B. An axial CBCT image demonstrates maintenance of the jugular spine (yellow arrow) and well-aerated mastoid air cells on the left side compared to those on the contralateral side (red arrows). C. A sagittal CBCT image shows irregular expansion of the jugular bulb into the occipital condyle. D. A sagittal CBCT image clearly indicates a dilated jugular bulb.

medical history significant for a maxillary cyst removal. The clinician performed a CBCT scan to evaluate the osseous defect and plan for maxillary and mandibular implants. The study was then referred to the Department of Oral and Maxillofacial Radiology at UFCOD for radiographic assessment of the maxilla and a general review. The volume of the maxillofacial CBCT study extended from the level of the ethmoid air cells to C4.

The coronal CBCT view demonstrated a well-defined corticated defect that extended medially, laterally, and inferiorly from the left jugular bulb into the ipsilateral occipital condyle. No evidence of bone destruction was visible (Fig. 2A). The axial view showed that the jugular spine was maintained, and the mastoid air cells on the left side appeared to be well-aerated compared to those on the contralateral side (Fig. 2B). A sagittal CBCT image showed ir-

regular expansion of the jugular bulb into the occipital condyle, and reviewers also incidentally noted minimal thickening of the soft tissue of the left maxillary sinus consistent with mucositis (Fig. 2C). A sagittal image clearly showed a dilated jugular bulb extending into the occipital condyle. Adjacent structures were not impacted by any mass effect (Fig. 2D), and the patient had no history of jugular foramen syndrome. The radiographic appearance was consistent with condylar jugular diverticulum.

Case 3

A 61-year-old woman consulted a new practitioner for dental implant planning. To evaluate the maxillofacial region for implant reconstruction, the clinician performed a CBCT scan. The volume of the scan extended from the level of the frontal bone to C5. The study was then referred

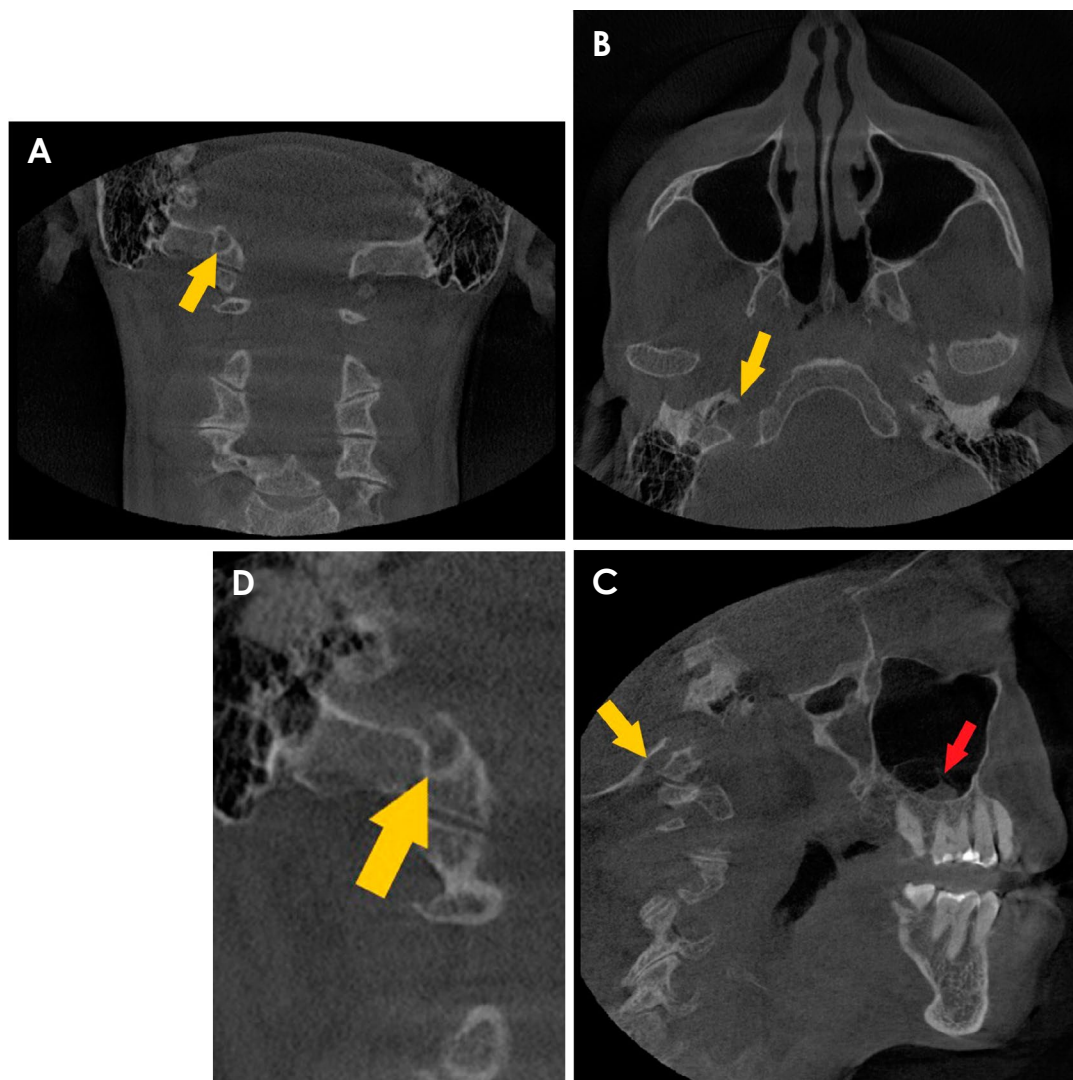

Fig. 3. A. A coronal cone-beam computed tomographic (CBCT) image shows extension of the right jugular bulb into the ipsilateral occipital condyle. B. An axial CBCT image demonstrates maintenance of the jugular spine. C. A sagittal CBCT image depicts expansion of the jugular bulb into the occipital condyle (yellow arrow) and an incidental finding of sinusitis of the right maxillary sinus (red arrow). D. A sagittal CBCT image clearly indicates a dilated jugular bulb.

to the Department of Oral and Maxillofacial Radiology at College of Dentistry, University of Florida for radiographic interpretation and assistance in implant planning.

The patient presented with dental findings of periodontal bone loss, rarefying osteitis associated with multiple teeth, and radiographic results suggestive of sinusitis. The coronal CBCT view also demonstrated abnormal extension of the jugular bulb medially, laterally, and inferiorly from the right jugular bulb into the ipsilateral occipital condyle (Fig. 3A). The axial CBCT view demonstrated no evidence of bone destruction or mass effect on adjacent structures, and the mastoid air cells appeared well-aerated bilaterally. The jugular spine was maintained (Fig. 3B). A sagittal CBCT

view showed an incidental finding of sinusitis in the right maxillary sinus, as well as expansion of the jugular bulb into the occipital condyle (Fig. 3C). A sagittal view also clearly showed a dilated jugular bulb extending into the occipital condyle (Fig. 3D). The radiographic appearance was consistent with condylar jugular diverticulum.

Discussion

Extension of the jugular bulb into the petrous part of the temporal bone in the superior, medial, and lateral directions is well documented. Jugular bulb extension into the temporal bone may result in pulsatile tinnitus, vertigo, or conduc-

tive hearing loss in some patients.³ However, in contrast to extension into the temporal bone, extension of the jugular bulb into the occipital condyle has rarely been reported in the literature. Condylar jugular diverticulum is a rare anatomical variant that consists of an extension of the jugular bulb into the occipital condyle.⁶

The occipital condyle is a distinctive bony structure, specifically a protuberance of the occipital bone, that links the skull and the vertebral column.⁷ The anatomical location of the jugular bulb puts it in close proximity with the occipital condyle. To the best of our knowledge, condylar jugular diverticulum has been reported only once, in the *Journal of Computer Assisted Tomography* in 2009, in which the author described 6 instances of a jugular bulb diverticulum extending into the occipital condyle.⁶ We present 3 cases of condylar jugular diverticulum extending medially and inferiorly into the occipital condyle.⁶ No apparent consensus exists in the literature regarding its development, and no reference describes this entity completely.

Fractures occurring near the occipital condyle can injure the area of the jugular bulb that extends into the occipital condyle, which can lead to hemorrhage in the vicinity of a diverticulum.⁴ Surgical skull base procedures, such as retrosigmoid craniectomy and the transcondylar-transtubular approach, are utilized to treat lesions in the middle and/or inner ear, as well as other lesions of the ventral foramen magnum and the craniovertebral junction. These surgical procedures cause extradural reduction of the occipital condyle and jugular tubercle, which can expose the hypoglossal canal and the posterior condyle and open up the posterior rim of the jugular foramen. The extension of the jugular bulb into the occipital condyle can expose or injure the jugular bulb during these surgical procedures.⁸

The jugular spine is a small, sharp ledge that separates the jugular foramen into the pars nervosa anteriorly and pars vascularis posteriorly. It is an important landmark, as space-occupying masses in the jugular foramen can erode the jugular spine, and asymmetry in the jugular bulb can be evaluated utilizing the jugular spine.⁹ The initial differential diagnosis of an asymmetrically enlarged jugular foramen may include a space-occupying mass in the jugular bulb. The presence of uniform cortication, maintenance of the jugular spine, and confluence with the jugular bulb are essential for recognition of condylar jugular diverticulum, which may be of potential significance in patients undergoing skull base surgery involving lesions in the region of the ventral medulla or foramen magnum.⁶

The awareness and use of CBCT in dentistry is steadily increasing.¹⁰ Given its utility in the imaging of complex

head and neck anatomy, thorough interpretation of the entire CBCT scan volume is essential. Practitioners must have adequate knowledge about CBCT to ensure that they can recognize all relevant findings - including incidental and rare findings such as condylar jugular diverticulum - that could otherwise go misdiagnosed.¹¹

In conclusion, the jugular bulb diverticulum is a well-known anatomical variant; however, its extension into the occipital condyle has only rarely been reported in the medical literature and, to the best of our knowledge, never in the dental literature. The maintenance of the jugular spine is an important landmark to help differentiate condylar jugular diverticulum from pathosis in CBCT when soft-tissue contrast is not available. Recognition of this condylar variant may help prevent misdiagnosis when utilizing CBCT. No treatment is required for condylar jugular diverticulum.¹² Exposure and injury to the jugular bulb, and possible associated complications, due to surgery in that region can be avoided through radiographic diagnosis.

References

1. Friedmann DR, Eubig J, McGill M, Babb JS, Pramanik BK, Lalwani AK. Development of the jugular bulb: a radiologic study. *Otol Neurotol* 2011; 32: 1389-95.
2. Friedmann DR, Eubig J, Winata LS, Pramanik BK, Merchant SN, Lalwani AK. Prevalence of jugular bulb abnormalities and resultant inner ear dehiscence: a histopathologic and radiologic study. *Otolaryngol Head Neck Surg* 2012; 147: 750-6.
3. Friedmann DR, Eubig J, Winata LS, Pramanik BK, Merchant SN, Lalwani AK. A clinical and histopathologic study of jugular bulb abnormalities. *Arch Otolaryngol Head Neck Surg* 2012; 138: 66-71.
4. Manjila S, Bazil T, Kay M, Udayasankar UK, Semaan M. Jugular bulb and skull base pathologies: proposal for a novel classification system for jugular bulb positions and microsurgical implications. *Neurosurg Focus* 2018; 45: E5.
5. Park JH, Son SB, Hong HP, Lee HS. A case of jugular bulb diverticulum invading the internal auditory canal. *Korean J Audiol* 2012; 16: 39-42.
6. Raghuram K, Curé JK, Harnsberger HR. Condylar jugular diverticulum. *J Comput Assist Tomogr* 2009; 33: 309-11.
7. Saluja S, Das SS, Vasudeva N. Morphometric analysis of the occipital condyle and its surgical importance. *J Clin Diagn Res* 2016; 10: AC01-04.
8. Liu JK, Gupta G, Christiano LD, Fukushima T. Surgical management of tumors of the jugular foramen. In: Quiñones-Hinojosa A, Schmidek HH, Schmidek & sweet operative neurosurgical techniques: indications, methods, and results. 6th ed. Philadelphia: Elsevier/Saunders; 2012. p. 529-45.
9. Griessenauer CJ, McGrew B, Matusz P, De Caro R, Loukas M, Tubbs RS. Surgical approaches to the jugular foramen: a comprehensive review. *J Neurol Surg B Skull Base* 2016; 77: 260-4.
10. Dölekoğlu S, Fişekçioğlu E, İlgiyü M, İlgiyü D. The usage of dig-

- ital radiography and cone beam computed tomography among Turkish dentists. *Dentomaxillofac Radiol* 2011; 40: 379-84.
11. Bornstein MM, Brügger OE, Janner SF, Kuchler U, Chappuis V, Jacobs R, et al. Indications and frequency for the use of cone beam computed tomography for implant treatment planning in a specialty clinic. *Int J Oral Maxillofac Implants* 2015; 30: 1076-83.
 12. Signorelli F, Mahla K, Turjman F. Endovascular treatment of two concomitant causes of pulsatile tinnitus: sigmoid sinus stenosis and ipsilateral jugular bulb diverticulum. Case report and literature review. *Acta Neurochir (Wien)* 2012; 154: 89-92.