Unilateral Failure in Microvascular Bilateral Breast **Reconstruction Salvaged** by Flap Transfer to the **Contralateral Breast**

Toshihiro Saito, Koichi Tomita, Daisuke Maeda, Ko Hosokawa, Kenji Yano

Department of Plastic and Reconstructive Surgery, Graduate School of Medicine, Osaka University, Osaka, Japan

Correspondence: Koichi Tomita

Department of Plastic and Reconstructive Surgery, Graduate School of Medicine, Osaka University 2-2 C11 Yamadaoka, Suita, Osaka 5650871, Japan Tel: +81-6-6879-6056, Fax: +81-6-6879-6059 E-mail: ktomita9@hotmail.co.jp

No potential conflict of interest relevant to this article was reported.

Received: 29 Nov 2016 • Revised: 5 Jan 2017 • Accepted: 20 Jan 2017 pISSN: 2234-6163 • eISSN: 2234-6171 https://doi.org/10.5999/aps.2017.44.2.173

Arch Plast Surg 2017;44:173-174

medium, provided the original work is properly cited.

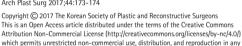

When flap failure occurs in bilateral breast reconstruction, surgeons need to deal with the situation effectively in order to optimize the prosthetic reconstruction and to make the bilateral reconstruction successful [1].

A 46-year-old woman underwent bilateral mastectomy for breast cancer. Axillary dissection, a skin graft from the abdomen, and postmastectomy radiotherapy were also performed on the right breast. We planned immediate secondary breast reconstruction with bilateral deep inferior epigastric artery perforator flaps. After elevating the flaps (Fig.

1), the vascular pedicle of the right flap was anastomosed to the left internal mammary vessels (IMVs) to reconstruct the left breast, and vice versa. However, after repeated arterial thrombosis, the flap on the right breast became unavailable due to intraflap thrombosis (Fig. 2A). Since engraftment of the flap was essential to accomplish the right breast reconstruction (due to skin insufficiency), and the ipsilateral thoracodorsal vessels were considered unreliable due to previous axillary node dissection, the flap anastomosed to the left IMVs was transferred to the right side through a subcutaneous tunnel (Fig. 2B). For reconstruction of the left breast, a tissue expander was placed under the pectoralis major muscle (Fig. 2C). Seven months later, the tissue expander was replaced with an implant (Fig. 3).

In the present case, we transferred a flap from the left breast to the right through a subcutaneous tunnel with the vascular pedicle connected to the left IMVs. The pedicle length (>10 cm) was enough to reach

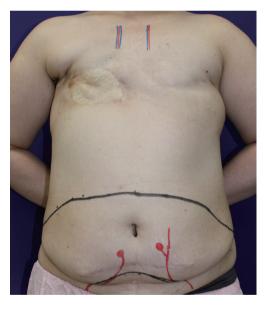

Preoperative view. The flap was designed slightly to the cranial side due to the presence of a donor site scar for the skin graft in the initial operation.

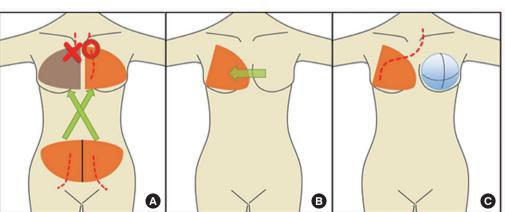

Schematic representation of the operative procedure. (A) The flap anastomosed to the right internal mammary vessels became unavailable due to repeated anastomotic thrombosis. (B) The flap anastomosed to the left internal mammary vessels was transferred to the right breast through a subcutaneous tunnel. (C) A tissue expander was placed under the pectoralis major muscle in the left breast.

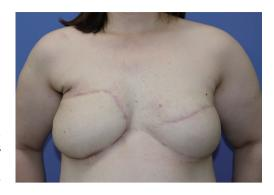

Fig. 3. Postoperative view. Six months following replacement, with an implant in the left breast.

the contralateral breast without tension. Therefore, the use of IMVs on the contralateral side can be considered as an alternative option when the ipsilateral recipient vessels are not available [2,3], and flap pedicles should be harvested with the greatest

length possible in preparation for such situations.

References

- Rao SS, Parikh PM, Goldstein JA, et al. Unilateral failures in bilateral microvascular breast reconstruction. Plast Reconstr Surg 2010;126:17-25.
- Bains RD, Riaz M, Stanley P. Bilateral free DIEP breast reconstruction using contralateral internal mammary and ipsilateral thoracodorsal vessels. Plast Reconstr Surg 2007;119:1385-6.
- Satake T, Muto M, Yasuoka Y, et al. Tertiary breast reconstruction using a free contralateral latissimus dorsi myocutaneous flap and contralateral internal mammary recipient vessel anastomosis. JPRAS Open 2016;7:44-9.