한국가축위생학회지 제38권 제2호 (2015) Korean J Vet Serv, 2015, 38(2), 137-140 ISSN 1225-6552, eISSN 2287-7630 http://dx.doi.org/10.7853/kjvs.2015.38.2.137

Korean Journal of Veterinary Service

Available online at http://kives.org

< Case Report>

Ear mite infestation in a lop-eared rabbit (Oryctolagus cuniculus) and successful treatment with ivermectin

Kyoo-Tae Kim¹, Seung-Hun Lee², Dongmi Kwak²*

¹Animal Health Center of Zoo Land, Daejeon O-World Theme Park, Daejeon 301-212, Korea ²College of Veterinary Medicine, Kyungpook National University, Daegu 702-701, Korea

(Received 8 February 2015; revised 23 April 2015; accepted 28 April 2015)

Abstract

A 2-year-old female lop-eared rabbit (*Oryctolagus cuniculus*) was presented to the veterinary clinic at a zoo with pruritus, alopecia, and crusting of the ear. Examination of skin scrapes revealed an infestation with the rabbit ear mite, *Psoroptes cuniculi*. Weekly subcutaneous ivermectin injection over a three-week period resulted in remission of the clinical signs and improvement of the overall conditions of the rabbit.

Key words: Acaricide, Ivermectin, Lop-eared rabbit, Oryctolagus cuniculus, Psoroptes cuniculi

INTRODUCTION

Mange caused by mite infestation is considered an important skin disease in rabbits (Gupta et al, 2014). The rabbit ear mite *Psoroptes* (*P*.) *cuniculi* is a common globally found ectoparasite of the rabbit. P. cuniculi causes mange, mainly in the ears, rarely in perineal regions (Ulutas et al, 2005; Bulliot et al, 2013). The non-burrowing mite P. cuniculi is primarily found inside the pinnae, where it creates crusting lesions. It is thought to feed on serous exudate, skin secretions, and blood (Gupta et al, 2014). The main clinical signs of psoroptic mange are pruritus, erythema, crusting of the external ear canal, and pain on palpation (Gupta et al, 2014). Ear mange in rabbits is an important animal health concern and hygiene issue. In addition, infestation with the ear mite can cause considerable economic losses because of weight loss, loss of balance, and meningitis, which is frequently fatal when complicated by secondary infections.

Diagnosis of psoroptic mange is made by identification

4:C - - 4: - ...

*Corresponding author: Dongmi Kwak, Tel. +82-53-950-7794,

Fax. +82-53-950-5955, E-mail. dmkwak@knu.ac.kr

of the mites or the eggs in superficial skin scrapes. Oral or injectable ivermectin has been reported to be effective in the treatment of acariasis (Eraslan et al, 2010). The present study describes the successful therapeutic management of psoroptic mange in a lop-eared rabbit, by subcutaneous injections of ivermectin.

CASE REPORT

A 2-year-old female lop-eared rabbit (*Oryctolagus cu-niculus*) was presented to the veterinary clinic at a zoo with a history of anorexia, pruritus, and alopecia. The pruritus presented as shaking of the head and continuous scratching of the ear. On physical examination, the rabbit was dull and depressed, and had a poor physical condition. Examination of the ear revealed crusting of the external ear canal and of the internal surface of the pinna (Fig. 1).

To identify the causative agent, skin scrapings were performed. Microscopic examination revealed the presence of *P. cuniculi* mites and eggs (Fig. 2). There was an abundance of mites and the mites were highly

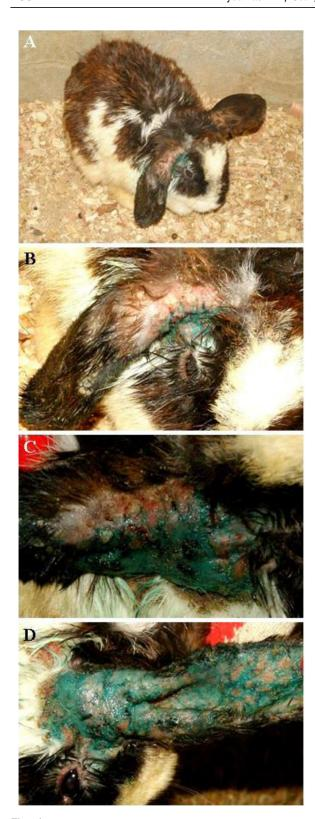

Fig. 1. Clinical signs of the lop-eared rabbit. Note the poor body condition and the dull and depressed appearance (A), the crusts on the external ear canal (B, C), and the crusts on the internal surface of the pinna (D).

mobile. No other causative agents were recognized. The mites were $500 \sim 700$ µm in length, oval in shape, and all four legs projected beyond the body margin (Fig. 2A). The characteristic pointed mouthparts and three-jointed long pedicels with funnel-shaped pulvilli (Fig. 2B) differentiate *P. cuniculi* from *Chorioptes* spp. In addition, the males had rounded tubercles in the posterior abdomen (Fig. 2C). The eggs that were detected were approximately $200 \sim 250$ µm in length and oval in shape (Fig. 2D) and their morphology was in consistent with the previous description on those of *P. cuniculi* (Taylor et al, 2007).

To treat the psoroptic otocariasis, the rabbit received four weekly injections with ivermectin (0.4 mg/kg, SC; Advantage DUO, Bayer, Germany) as well as prednisolone (2.0 mL, IM; Samu Prednisolone inj., Samu, Korea) to reduce inflammation. The skin lesions disappeared within three weeks, and follow-up skin scrapes were negative for *P. cuniculi*.

DISCUSSION

Rabbits have been traditionally bred for meat and fur, but they are now kept as companion pets worldwide (Rosen, 2011). In Korea, there has been a rising trend of raising rabbits as pets. The lop-eared rabbit, also known as the long-eared rabbit, is a small land mammal, with white fur and gray patches around the eyes. There are various rabbit breeds and there is a wide variety in appearance of the fur. The name "long-eared" comes from the ears that exceed the length of the body. The ears of the lop-eared rabbit are long and pendulus, and therefore provide a good environment for ectoparasites.

Multiple species of ectoparasites, including mites, ticks, lice, and fleas, affect rabbits. Mites are one of the most significant pathogens that infest the ears of the lop-eared rabbit. Various species of mites (*P. cuniculi*, *Cheyletiella parasitivorax*, *Sarcoptes* (*S.*) *scabiei*, and *Chorioptes bovis*) can affect rabbits and differential diagnosis is required to reach a final diagnosis. The mites can be identified based on the following morphological criteria (Taylor et al, 2007; Eo et al, 2008): *P. cuniculi* mites have legs that project beyond the body margin,

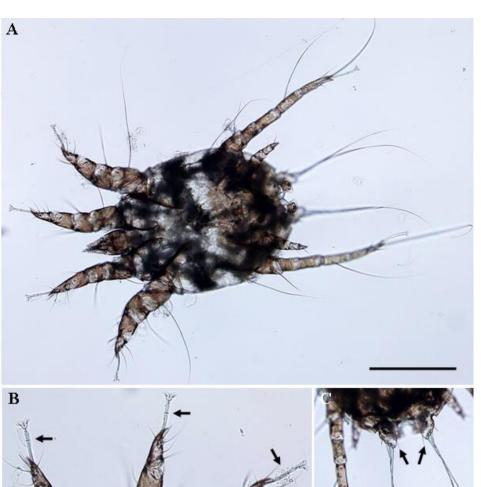

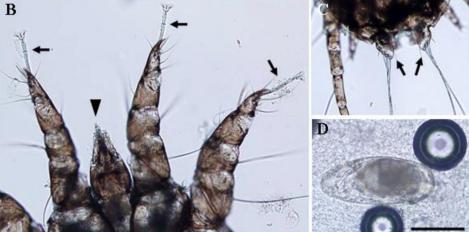

Fig. 2. Psoroptes cuniculi identified by microscopy. (A) P. cuniculi mite, $500 \sim 700 \mu m$ in length and oval in shape. All four legs project beyond the body margin. Bar=300 µm. (B) Magnification of A, the arrow-head indicates characteristic pointed mouthparts and the arrows indicate the three-jointed long pedicels with funnel-shaped pulvilli. (C) Magnification of A, the arrows indicate a male mite with rounded tubercles on the posterior abdomen. (D) P. cuniculi egg, approximately 200~250 µm in length and oval in shape. Bar=100 µm.

they have three-jointed long pedicels, and male mites have rounded tubercles on the posterior abdomen. *Cheyletiella parasitivorax* can be recognized by the distinctive blade-like chelicerae used to pierce the host. The burrowing mite *S. scabiei* has characteristic sucker-like pulvilli, borne on long unjointed pedicels, triangular scales, transverse ridges on the dorsum, and three epimeres that are chitinous extensions of the coxae of the legs. *Chorioptes bovis* has cup-shaped pulvilli, borne on short unjointed pedicels, rounded mouthparts, and male mites have truncate tubercles on the posterior abdomen. Based on these morphological criteria, the

mange in the lop-eared rabbit in the current study was diagnosed as caused by *P. cuniculi*. No other mites were detected by microscopy.

Previously, two studies on mite infestation in rabbits have been reported in Korea (Kim et al, 2008; Eo and Kwon, 2010). Eo and Kwon (2010) reported a case of psoroptic otocariasis in two male domestic rabbits. In that study, treatment with ivermectin and a streptomy-cin-penicillin combination allowed one animal to completely recover, but the other rabbit died with meningitis-like clinical signs. Differences between the cases were not described; however, the immunological status

between these two could have influenced the different outcome. Kim et al. (2008) reported a *Cheyletiella para-sitovorax* infestation prevalence of 57.1% (80/140) in pet rabbits in Korea. In these two studies, however, the breed of the affected rabbits was not described. In the present study, a lop-eared rabbit was infested by *P. cuniculi* and there were no other ectoparasites detected. The variation in mite infestation between our study and the previous studies could be caused by differences of target population between privately owned rabbits reared indoor and captive rabbits reared outdoor.

In conclusion, this study reports the outbreak of *P. cuniculi* infection in lop-eared rabbit and its successful treatment with ivermectin. Because ivermectin has been reported as an effective treatment for *P. cuniculi* in rabbits (Acar et al, 2007; Eo and Kwon, 2010; Bulliot et al, 2013; Gupta et al, 2014), ivermectin should be considered the first choice for treatment of rabbits infected by *P. cuniculi*.

REFERENCES

Acar A, Kurtdede A, Ural K, Cıngı C, Karakurum MÇ, Yağcı B, Sarı B. 2007. An ectopic case of *Psoroptes cuniculi* infestation in a pet rabbit. Turk J Vet Anim Sci 31:

- 423-425
- Bulliot C, Mentré V, Marignac G, Polack B, Chermette R. 2013.

 A case of atypical psoroptic mange in a domestic rabbit.

 J Exotic Pet Med 22: 400-404.
- Eo KY, Kwon OD. 2010. Psoroptic otocariasis associated with *Psoroptes cuniculi* in domestic rabbits in Korea. Pak Vet J 30: 251-252.
- Eo KY, Kwon OD, Shin NS, Shin T, Kwak D. 2008. Sarcoptic mange in wild raccoon dogs (*Nyctereutes procyonoides*) in Korea. J Zoo Wildl Med 39: 671-673.
- Eraslan G, Kanbur M, Liman BC, Çam Y, Karabacak M, Altınordulu Ş. 2010. Comparative pharmacokinetics of some injectable preparations containing ivermectin in dogs. Food Chem Toxicol 48: 2181-2185.
- Gupta AR, Sahoo S, Patra BK, Das S. 2014. Therapeutic management of *Psoroptes cuniculi* infestations in rabbit with ivermectin. Int J Livest Res 4: 161-163.
- Kim SH, Jun HK, Song KH, Gram D, Kim DH. 2008. Prevalence of fur mites in pet rabbits in south Korea. Vet Dermatol 19: 189-190.
- Perrucci S, Rossi G, Fichi G, O'Brien DJ. 2005. Relationship between *Psoroptes cuniculi* and the internal bacterium *Serratia marcescens*. Exp Appl Acarol 36: 199-206.
- Rosen LB. 2011. Dermatologic manifestations of zoonotic diseases in exotic animals. J Exotic Pet Med 20: 9-13.
- Taylor MA, Coop RL, Wall RL, 2007. Veterinary Parasitology. pp. 613-616. Blackwell publishing, Oxford, UK.
- Ulutas B, Voyvoda H, Bayramli G, Karagenc T. 2005. Efficacy of topical administration of eprinomectin for treatment of ear mite infestation in six rabbits. Vet Dermatol 16: 334-337.