A Case of Papillary Thyroid Cancer Presenting as Pleural Effusion

Divisions of ¹Respiratory and Critical Care Medicine, ²Endocrinology, Departments of Internal Medicine, ³Pathology, ⁴Thoracic and Cardiovascular Surgery, Korea University Ansan Hospital, Ansan, Korea

Ki Hwan Jung, M.D.¹, Ji A Seo, M.D.², Ju-Han Lee, M.D.³, Won Min Jo, M.D.⁴, Je Hyeong Kim, M.D.¹, Chol Shin, M.D.¹

흉수로 발현한 유두모양 갑상샘암

정기환¹, 서지아², 이주한³, 조원민⁴, 김제형¹, 신 철¹ 고려대학교 의과대학 안산병원 ¹호흡기내과, ²내분비내과, ³병리학교실, ⁴흉부외과학교실

47세 남자가 내원 3주 전부터 발생한 호흡곤란 및 흉막성 흉통으로 입원하였다. 단순흉부촬영 및 흉부 CT 상 흉수 소견을 보여 시행한 흉강천자 결과, 림프구 우세 삼출액 소견을 보였으나, adenosine deaminase (ADA) 16.4 U/L로 감소하였고 세포진 검사 음성 소견을 보였다. 흉강경 검사 관찰되는 흉막의 다발성 결절에서 조직 생검 결과 전이성 유두모양 (papillary) 암으로 진단하였고, 원발 병소로 갑상샘 우엽의 미세결절 발견하여 갑상샘절제술을 시행했다. 갑상샘암은 내분 비계의 악성 종양 중 가장 흔하며, 유두모양 갑상샘암이 가장 흔하다. 특징적으로 진행이 더디며 예후도 좋은 편으로, 원격 전이는 흔하지 않다. 전이성 악성 흉수는 드물게 보고되며, 대부분 원발 갑상샘암의 수술적 절제 등의 치료 후 경과 중에 재발하는 것으로 알려져 있다. 저자들은 특히 기존에 진단되지 않은 갑상샘암이, 흉수 형태로 처음 발현되는 경우를 경험하여 진단 및 치료하였기에 보고하는 바이다. *(Tuberc Respir Dis 2008;64:314-317)*

Key Words: Thyroid cancer, Malignant pleural effusion, Thoracoscopic surgical procedures

Introduction

Papillary thyroid cancer (PTC) is the most common kind of thyroid cancer and the clinical outcomes for patients with PTC are excellent because of an indolent clinical course and a favorable prognosis^{1,2}. It has been diagnosed increasingly in the subclincal phase as a result of frequent use of ultrasound imaging and surveillance². Since PTC is diagnosed in relatively early stage and usually tends to advance locally to regional lymph nodes, distant metastases are rare. The lungs and bone are common sites of metastases, but most of these metastases occur after initial treatment of thyroid cancer. Only approximately 4% of patients presented initially

Address for correspondence: **Je Hyeong Kim, M.D.** Division of Respiratory and Critical Care Medicine, Department of Internal Medicine, Korea University Ansan Hospital, 516, Gojan 1-dong, Danwon-gu, Ansan 425-707, Korea Phone: 82-31-412-5950, Fax: 81-31-413-5950 E-mail: chepraxis@korea.ac.kr Received: Jan. 10, 2008 Accepted: Apr. 7, 2008 with distant metastasis in well-differentiated thyroid cancer³. Moreover, metastatic pleural effusion by itself, as the initial manifestation of papillary thyroid cancer, is infrequent⁴.

We report here a 47-year-old male who presented with shortness of breath and pleuritic chest pain induced by left-sided pleural effusion, and diagnosed as metastatic papillary thyroid cancer to the pleura.

Case Report

A 47-year-old man presented with 3-week history of worsening shortness of breath and left-sided pleuritic chest pain. His medical history was unremarkable. He was a current smoker of total 15 pack-years. On review of symptoms, he denied fever, night sweating, or weight loss. On physical examination, he was afebrile and complained of shortness of breath. Examination of the neck demonstrated no palpable nodules and chest auscultation revealed diminished breathing sound over the left lower lung field. The others were unremarkable. Simple chest radiography showed a pleural effusion in the left hemithorax (Figure 1A).

Diagnostic thoracentesis revealed clear, amber-colored pleural fluid with protein concentration of 5.4 mg/dl and lactate dehydrogenase concentration of 69 IU/L. The serum total protein and lactate dehydrogenase measured on the same day were 7.8 mg/dl and 510 IU/L, respectively. The total leukocyte count of pleural fluid was 1,760/mm³, and this consisted of 80% lymphocytes and 20% polymorphonuclear leukocytes. The overall nature of the pleural effusion was lympho-

cyte-dominant exudate. The adenosine deaminase (ADA) level was 16.4 U/L and the polymerase chain reaction (PCR) was negative for *Mycobacterium tuberculosis*. The staining for acid-fast bacilli was also negative. The glucose concentration was 89 mg/dl and gram staining showed no bacteria. Repeated cytologic analyses of the pleural effusion revealed no evidence of malignancy. To evaluate the underlying cause such as malignancy, computed tomography (CT) of the chest (Figure 1B) and flexible fiberoptic bronchoscopy were

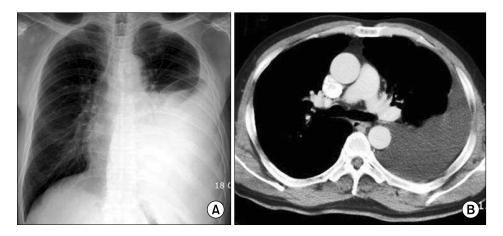

Figure 1. Chest radiograph on the day of admission showed a left pleural effusion (A). Contrast-enhanced chest computed tomography showed a left-sided, unilateral pleural effusion, and collapse of the left lung with no pathologic endobronchial mass or lymphadenopathy (B).

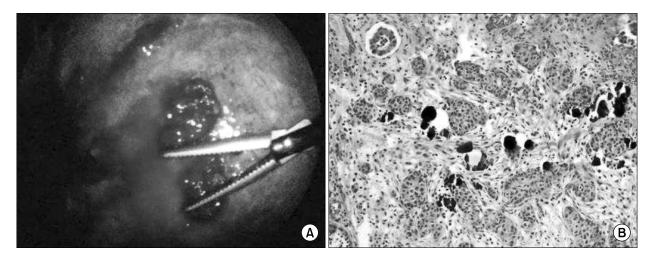

Figure 2. Thoracoscopic examination revealed small multiple patchy lesions on the diaphragmatic pleura (A). Histology of the pleural metastasis showed papillary proliferation of atypical cells and complex and branching papillae with a central fibrovascular core (B, hematoxylin and eosin stain, ×200).

performed. Low attenuated, round-shaped small nodule on the right lobe of the thyroid was suspected and a large amount of effusion was noted on chest CT.

Thoracoscopic examination showed multiple small nodular patchy lesions on the diaphragmatic, para-aortic, visceral, and parietal pleura (Figure 2A). The histopathology of these nodular lesions revealed metastatic carcinoma with psammoma bodies (Figure 2B). Immunohistochemical stains were positive for thyroid transcription-factor 1 (TTF-1) and cytokeratin 7, which strongly suggested thyroid cancer as the primary tumor¹. Then ultrasonography of the thyroid was performed, revealing a hyperechoic, 12-mm oval cystic nodule with peripheral solid components on the right side of the isthmus. Thyroid function test revealed TSH 1.88 mU/L (0.17~4.05 mU/L), free T4 1.51 ng/dl (0.79~1.86 ng/dl), thyroglobulin 157 ng/ml (0~30 ng/ml). Fine needle aspiration on cystic nodule of thyroid was performed with the result of possible papillary carcinoma. Consequently, he was diagnosed as PTC with metastatic pleural effusion. Total thyroidectomy and cervical lymph node dissection were performed and final pathology confirmed a papillary carcinoma measuring 0.7×0.6×0.8 cm. The tumor involved only the right lobe and did not extend to the surgical margins grossly and microscopically. 9 of 55 perithyroidal lymph nodes were positive for metastatic papillary thyroid cancer. Two months later, ¹³¹I radioablation therapy was followed.

Discussion

Pleural effusion is commonly encountered medical problem and manifestation of a wide range of diseases⁵. A structured approach to the investigation of the patient with a pleural effusion could allow an accurate diagnosis. Pleural fluid analysis is the most useful test in differentiating possible causes and directing further investigations⁶.

Tuberculous pleurisy was initially suspected in this patient as the cause of the unilateral pleural effusion showing the nature of lymphocyte-dominant exudates, considering the high incidence of tuberculous pleurisy in Korea⁷. However, the likelihood of tuberculous pleurisy as the cause of the pleural effusion decreased, because of the negative acid-fast bacilli smear, the lower level of ADA, and the negative PCR for M, tuberculosis of pleural fluid⁸.

Subsequently, a presumed diagnosis of malignant pleural effusion was made. Malignancy is one of the most common causes of an exudative pleural effusion in elderly patients. The common causes of malignant pleural effusion are metastases from a primary cancer of the lung, breast, or lymphoma⁶. However, there were no evidences of other pulmonary or systemic disease, even after chest CT and bronchoscopic examination.

Though low attenuated, round-shaped nodule on the right lobe of the thyroid was suspected on chest CT, it was considered as benign nodule. The possibility of thyroid cancer as a cause of malignant effusion was not initially suspected. After histopathology of nodular lesions on pleura verified the metastatic papillary carcinoma, thyroid gland was reexamined carefully by ultrasonography.

Papillary thyroid cancer is the most common type of thyroid cancer. Most papillary thyroid cancers present as an asymptomatic thyroid nodule, and are diagnosed in the early stages, with an excellent prognosis and expected survival. Distant metastases from papillary thyroid cancer are rare and are associated with a poor prognosis¹. 19 patients (2.3%) presented with distant metastases in 810 patients presenting with papillary thyroid cancer³. It is difficult to suspect papillary thyroid cancer as the primary tumor in the differential diagnosis of malignant pleural effusion. Malignant pleural effusion as a manifestation of distant metastasis is rare and diagnosis of papillary thyroid cancer often precedes the occurrence of malignant pleural effusion⁴. In retrospective report from the MD Anderson Cancer Center, 10 patients (0.6%) had malignant pleural effusion that developed during the course of papillary thyroid cancer among 1,772 patients. Moreover, all patients had radiologically apparent lung metastases at the time pleural effusion was found⁹.

Furthermore, papillary thyroid cancer, initially pre-

senting as a pleural effusion before diagnosis is made is very infrequent. In a reported case of pleural effusion resulting from metastatic thyroid cancer, the patient had already been diagnosed with papillary thyroid cancer a few years earlier⁴. The pleural effusion developed during the course of the disease and was merely a recurrent complication. By contrast, our patient presented with a pleural effusion before being diagnosed with papillary thyroid cancer.

In conclusion, malignant metastatic pleural effusion from papillary thyroid cancer is very rare. Nevertheless, the possibility of malignant metastatic pleural effusion from papillary thyroid cancer deserves consideration in the differential diagnosis of an exudative, lymphocyte-dominant pleural effusion.

Summary

We report the patient presented with a left-sided pleural effusion. Pleural fluid analysis revealed lymphocyte-dominant exudates with lower level of adenosine deaminase and negative cytologic malignancy. Thoracoscopic examination and histologic examination revealed metastatic nodules on pleurae, proven to be from the papillary thyroid cancer. There were no other sites of distant metastases. Though papillary thyroid cancer is characterized with slow progression and relatively good prognosis, metastatic pleural effusion as an initial manifestation of undiagnosed papillary thyroid cancer can be considered.

References

- Schlumberger MJ. Papillary and follicular thyroid carcinoma. N Engl J Med 1998;338:297-306.
- Sosa JA, Udelsman R. Papillary thyroid cancer. Surg Oncol Clin N Am 2006;15:585-601.
- Shaha AR, Shah JP, Loree TR. Differentiated thyroid cancer presenting initially with distant metastasis. Am J Surg 1997;174:474-6.
- Vernon AN, Sheeler LR, Biscotti CV, Stoller JK. Pleural effusion resulting from metastatic papillary carcinoma of the thyroid. Chest 1992;101:1448-50.
- Medford A, Maskell N. Pleural effusion. Postgrad Med J 2005;81:702-10.
- Rahman NM, Chapman SJ, Davies RJ. Pleural effusion: a structured approach to care. Br Med Bull 2004;72: 31-47.
- Kim NJ, Hong SC, Kim JO, Suhr JW, Kim SY, Ro HK. Etiologic considerations of nonspecific pleuritis. Korean J Intern Med 1991;6:58-63.
- Laniado-Laborin R. Adenosine deaminase in the diagnosis of tuberculous pleural effusion: is it really an ideal test? A word of caution. Chest 2005;127:417-8.
- Vassilopoulou-Sellin R, Sneige N. Pleural effusion in patients with differentiated papillary thyroid cancer. South Med J 1994;87:1111-6.