A Case of Probable Community Acquired Acinetobacter baumannii Pneumonia

¹Division of Pulmonary Medicine, ²Infectious Medicine, Department of Internal Medicine, Eulji University School of Medicine; ³Department of Internal Medicine, Sun General Hospital, Daejeon, Korea

Sang Hoon Han, M.D.³, Dong Jib Na, M.D.¹, Young Wook Yoo, M.D.¹, Dong Gyu Kim, M.D.¹, You Ri Moon, M.D.¹, Kyoung Min Moon, M.D.¹, Yang Deok Lee, M.D.¹, Yong Seon Cho, M.D.¹, Min Soo Han, M.D.¹, Hee Jung Yoon, M.D.²

Acinetobacter baumannii 원인균이 의심되는 지역 사회 획득성 폐렴

한상훈³, 나동집¹, 유영욱¹, 김동규¹, 문유리¹, 문경민¹, 이양덕¹, 조용선¹, 한민수¹, 윤희정² ¹을지의과대학교 호흡기 내과. ²감염 내과. ³대전 선병원 내과

70세 남자가 내원 7일전 발생한 우측 흉부 통증, 고열 및 가래를 동반한 기침으로 입원하였다. 백혈구와 CRP(C reactive protein)의 상승, 흉부 방사선 소견상 우하엽에 폐렴을 시사하는 소견이 관찰되어 지역 사회 획득성 폐렴에 준한 경험적 항생제를 투여하였다. 처음 두 번의 연속적인 가래 배양 검사에서 항생제 감수성이 있는 Acinetobacter baumannii균이 동정 되었으며 항생제 치료 후 임상 증상 및 방사선 소견이 점차 호전되었다. Acinetobacter baumannii는 중환자실에서 주로 발생하는 병원 획득성 폐렴의 주요 균으로 알려져 있으며 지역 사회 획득성 폐렴의 흔한 원인균은 아니다.

(Tuberc Respir Dis 2007; 63: 273-277)

Key Words: Acinetobacter baumannii, Community-acquired pneumonia.

INTRODUCTION

Acinetobacter baumannii, an aerobic Gramnegative coccobacillus, is ubiquitous in fresh water and soil. As a frequent skin and oropharyngeal commensal, it is also a well-recognized as nosocomial pathogen, particularly in pneumonia following endotracheal intubation, prolonged mechanical ventilation, underlying lung diseases, prior broadspectrum antibiotic treatment, enteric feeding, or who are being treated in an intensive care unit^{1,2}.

Community acquired pneumonia (CAP) due to A. baumannii is uncommon. Alcoholism, cigarette smoking, chronic obstructive plmonary disease (COPD), and diabetes have been reported as major risk factors for community acquired Acinetobacter

Address for correspondence: Dong Jib Na. M.D. Division of Pulmonary Medicine, Department of Medicine, Eulji University School of Medicine, 1036 Dunsan 2(i)-dong, Seo-gu, Daejeon, 302-799, Korea Phone: 82-42-611-3154, Fax: 82-42-611-3853

E-mail: djna13@gmail.com Received: Jul. 25, 2007 Accepted: Aug. 23. 2007

pneumonia^{3,4}.

There have been some studies of A. baumannii as nosocomial pathogens in Korea^{5,6}. However, community acquired A. baumannii pneumonia has not been previously described. We report the first case of probable CAP due to A. baumannii in Korea, to our knowledge.

CASE REPORT

A 70 year-old-man was admitted to the hospital because of right-sided chest pain, fever, and cough productive of yellow sputum for 7 days. He denied weight loss, night sweats, or hemoptysis. He had a history of hypertension and 13-pack-year history of cigarette smoking. He was a retired man and drank moderate amounts of alcohol. There was no history of diabetes, aspiration, and recent travel.

Clinical examination revealed a slightly tachypneic patient with blood pressure of 140/80 mm Hg, temperature of 37.8°C, heart rate of 83 beats/min, and respiratory rate of 27 breaths/min. The lung examination revealed scattered rhonchi and reduced

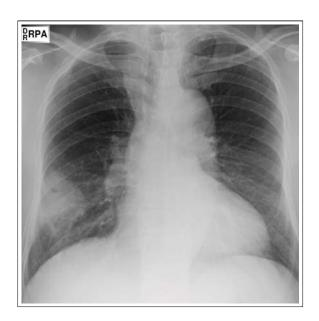

Figure 1. A chest radiograph obtained at presentation shows air space opacity at the right lower lobe.

breath sounds over the right lung base. The findings of the remainder of the examination were unremarkable. Pulmonary function tests showed FVC of 2.72 L (69% of predicted); FEV₁ of 1.75 L (66% of predicted); FEV₁/FVC ratio of 64%, suggesting moderate airway obstruction due to COPD. Arterial blood gas analysis showed pH of 7.44; PaCO₂, 35.7 mm Hg; PaO₂, 70.1 mm Hg; and oxygen saturation, 94.5% while he was breathing ambient air.

The initial results of laboratory tests, liver function tests, renal function test, and urinalysis were all within normal limits. WBC count was 10,400/mm³ with 79% neutrophils, 12% lymphocytes, and 7% monocytes. The serum C-reactive protein level was 7.87 mg/dl, and the erythrocyte sedimentation rate was 79 mm/h. The hemoglobin level was 12.6 g/dl, and the platelet count was 225,000/mm³. A chest radiograph obtained at presentation showed air space opacity at the right lower lobe (Figure 1). A presumed diagnosis of community acquired pneumonia was made.

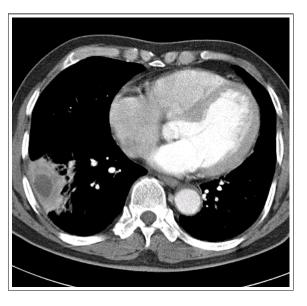

Figure 2. Chest CT shows air–space consolidation that contains low-attenuation area with peripheral enhancement.

Appropriate blood and sputum cultures were obtained, and antibiotic therapy was started on cefotaxime 2.0 g IV q8 hr plus amikacin 250 mg IV q12 hr and roxithromycin 150 mg bid. Gram staining of a sputum specimen revealed many polymorphonuclear leukocytes, few epithelial cells, and many gram negative cocci. Chest CT scan revealed air space consolidation with internal low-attenuation area, and surrounding infiltrates in the right lower lung, a finding consistent with necrotizing pneumonia (Figure 2).

Fever disappeared during the following 48 hours but chest radiography revealed sustained consolidation. On the 6th day, amikacin was discontinued and clindamycin begun to cover for possible anaerobe. On the 7th day, the first sputum cultures yielded a growth of *A. baumannii*; the organism was sensitive to all tested multiple antibiotics, including amikacin, ceftriaxone, ceftazidime, gentamicin, levofloxacin, and ciprofloxacin. Cefotaxime was not included in the susceptibility test. However, our patient continued to receive cefotaxime based

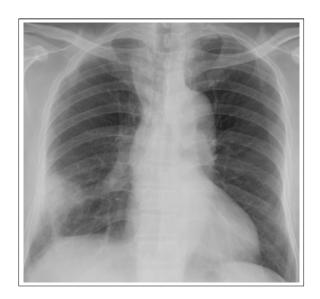

Figure 3. A chest radiograph obtained 18 days after treatment shows mild improvement in air space consolidation.

on patient's clinical response. Blood cultures were negative for *A. baumannii*. Sputum acid-fast bacilli smears were also negative and culture results were pending. Laboratory evaluation for *Legionella* and *Mycoplasma* were negative. On the 10th days, Second sputum culture also yielded a growth of *A. baumannii* to which all tested antibiotics were susceptible.

On the 11th hospital day, needle aspiration biopsy for a sustained lesion on chest radiography was performed. Aspirates Gram stain and subsequent cultures were negative. The histology of biopsy specimen showed the replacement of lung parenchyma by chronic inflammation and fibrosis. Bronchoscopy was not performed. After treatment with antibiotics, chest pain and productive cough diminished and the patient's condition was improved. Chest X-ray also showed some improvement (Figure 3).

On the 19th hospital day, he was discharged while taking amoxicillin/clavulanate for 5 weeks, and then switched to moxifloxacin for an additional 4 weeks. At the 12-week follow-up, the patient

reported complete resolution of symptoms. A repeat chest radiograph showed near-complete resolution of the right lower lobe infiltrate.

DISCUSSION

Although *A. baumannii* is not a well-recognized pathogen causing community acquired pneumonia, its importance increases in tropical and humid countries, as shown by its identification in 10% of all community-acquired bacteremic pneumonia and 21% of Gram-negative pneumonia in northern Australia³.

Community-acquired *Acinetobacter* pneumonia generally occurs in patients with diminished host defenses such as alcoholics (50%), cigarette smoking (48%), COPD (34%), and diabetes (16%)⁴. The incidence of pneumonia in alcoholics was reported to be 31%⁷ to 46%⁴. Cigarette smoking, COPD, and alcoholics among recognized risk factors were present in our patient.

Due to the wide distribution in nature and the ability to colonize healthy or damaged tissue, interpreting the significance of isolates from clinical specimens of *Acinetobacter* species is often difficult. Additionally, *Acinetobacter* species is often misinterpreted as Gram-positive cocci owing to its tendency to retain crystal violet on Gram's staining⁸.

The isolation of A. baumannii from sputum may occur in 69% of patients⁷. A good sputum smear, defined as a Gram stain smear of an adequate sputum specimen that comes from the lower respiratory tract and contains > 25 leukocytes per high-power field (100 x) on microscopic examination, may help the initial diagnosis. Blood cultures were positive in 28 of 34 cases³.

Patients with community-acquired *Acinetobacter* pneumonia often present with the acute onset of

severe respiratory distress, tachypnea, fever, productive cough, and pleuritic pain⁷. Shock often develops within 24 hours of hospital admission. The chest radiography may reveal either lobar consolidation or bronchopneumonia, but progression to diffuse and bilateral involvement often occurs rapidly⁹. Rarely, an empyema or an abscess and multiple cavities may complicate the initial infection. Our case had an extensive necrotizing pneumonia but resolved slowly after therapy.

Current antibiotic guidelines are not targeted toward treating A. baumannii because of uncommon pathogen in CAP^{10,11}. Therefore, it is very important that we have increased awareness of A. baumannii as a cause of severe CAP. The major problem related to these microorganisms is multiple drug resistance that may lead to therapeutic problems¹³. But strains of A. baumannii causing communityacquired infections are usually susceptible to aminoglycosides, extended-spectrum penicillins, ceftazidime, quinolone, and imipenem^{3,4}. Treatment with a combination of an aminoglycoside and antipseudomonal penicillin or a carbapenem is usually recommended for pneumonia caused by Acinetobacter species³. Presented case responded well to early treatment with antibiotics to which A. baumannii is susceptible.

Mortality rate is high (40–64%)^{4,6} and comparable to those reported for patients with severe CAP due to *S. pneumoniae* (40 to 75%), *Legionella pneumophilia* (33 to 56%), *Staphylococcus aureus* (72 to 100%) in the Nottingham¹⁴. High risk factors for higher mortality were bacteremia, low platelet count (<120 x 10⁹ cells/L), pH <7.35 on presentation, and disseminated intravascular coagulation (DIC)¹².

This case doesn't provide a definite evidence of *A. baumannii* recovered from blood or tissue but suggestive of *A. baumannii* community acquired pneumonia. Isolation of *A. baumannii* from sputum

in otherwise healthy person is unusual. Throat carriage of A. baumannii by community subjects was not found in Hong Kong¹⁵. In our case, in which we initially diagnosed as community acquired pneumonia with favorable response to the empirical antibiotics, the result that A. baumannii was recovered from sputum without isolation from blood or tissue can't be considered simple colonization or contamination of A. baumannii. Initiation of prompt and appropriate antibiotic treatment subsequently found to have negative culture. Alcohol consumption as in our case is the major risk factor for community acquired A. baumannii pneumonia³, and microaspiration of pharyngeal organisms is postulated to precede community acquired A. baumannii pneumonia in those with alcoholism.

CONCLUSION

Acinetobacter baumanii is an uncommon but important cause of CAP. We describe the first case of probable community acquired A. baumannii pneumonia in Korea.

REFERENCES

- Kaul R, Burt JA, Cork L, Dedier H, Garcia M, Kennedy C, et al. Investigation of a multiyear multiple critical care unit outbreak due to relative drug-sensitive Acinetobacter baumannii: risk factors and attributable mortality. J Infect Dis 1996;174: 1279-89.
- Forster DH, Daschner FD. Acinetobacter species as nosocomial pathogens. Eur J Clin Microbiol Infect Dis 1998:17:73-7.
- Anstey NM, Currie BJ, Withnall KM. Community-acquired Acinetobacter pneumonia in the northern territory of Australia. Clin Infect Dis 1992;14:83-91.
- Bick JA, Semel JD. Fulminant community-acquired Acinetobacter pneumonia in a healthy woman. Clin Infect Dis 1993;17:820-1.
- 5. Park II, Kim IK, Koo HC, Han JP, Kim YM, Lee MG,

- et al. Clinical characteristics and prognosis of Acinetobacter nosocomial pneumonia between MDR and non-MDR. Tuberc Respir Dis 2006;61:13-9.
- Lee MS, Lee SO, Kim YS, Hong SS, Choi SY, Park SJ, et al. A prospective study of nosocomial acquisition of *Acinetobacter baumannii* in a medical intensive care unit. Korean J Infect Dis 2000;32:8-20.
- 7. Chen MZ, Hsueh PR, Lee LN, Yu CJ, Yang PC, Luh KT. Severe community-acquired pneumonia due to *Acinetobacter baumannii*. Chest 2001;120:1072-7.
- 8. Goodhart GL, Abrutyn E, Watson R, Root RK, Egert J. Community acquired *Acinetobacter calcoaceticus* var anitratus pneumonia. JAMA 1977;238:1516-8.
- Achar KN, Johny M, Achar MN, Menon NK. Community-acquired bacteraemic Acinetobacter pneumonia with survival. Postgrad Med J 1993;69:934-7.
- Mandell LA, Bartlett JG, Dowell SF, File TM Jr, Musher DM, Whitney CG, et al. Update of practice guidelines for the management of community-acquired pneumonia in immunocompetent adults. Clin Infect Dis 2003;37:1405-33.

- Niederman MS, Mandell LA, Anzueto A, Bass JB, Broughton WA, Campbell GD, et al. Guidelines for the management of adults with community-acquired pneumonia: diagnosis, assessment of severity, antimicrobial therapy, and prevention. Am J Respir Crit Care Med 2001;163:1730-54.
- Leung WS, Chu CM, Tsang KY, Lo FH, Lo KF, Ho PL. Fulminant community-acquired Acinetobacter baumannii pneumonia as a distinct clinical syndrome. Chest 2006;129:102-9.
- Graser Y, Klare I, Halle E, Graser Y, Gantenberg R, Buchholz P, et al. Epidemiological study of an Acinetobacter baumannii outbreak by using polymerase chain reaction fingerprinting. J Clin Microbiol 1993;31:2417-20.
- 14. Hirani NA, Macfarlane JT. Impact of management guidelines on the outcome of severe community acquired pneumonia. Thorax 1997;52:17-21.
- Chu YW, Leung CM, Houang ET, Ng KC, Leung CB, Leung HY, et al. Skin carriage of Acinetobacters in Hong Kong. J Clin Microbiol 1999;37:2962-7.