특발성 발목터널 증후군에서 내측 발바닥 신경의 전기 생리학적 검사

가톨릭대학교 의과대학 신경과학교실, 성균관대학교 의과대학 삼성서울병원 신경과*

안재영 · 김병준*

Electrophysiological Study of Medial Plantar Nerve in Idiopathic Tarsal Tunnel Syndrome

Jae Young An, M.D., Byoung Joon Kim, M.D.*

Department of Neurology, College of Medicine, The Catholic University of Korea Department of Neurology, Sungkyunkwan University School of Medicine, Samsung Medical Center*

Background: Tarsal tunnel syndrome (TTS) is an entrapment neuropathy of the tibial nerve within fibrous tunnel on the medial side of the ankle. The most common cause of TTS is idiopathic. This is a retrospective study to define the electrophysiological characteristics of idiopathic TTS. **Methods:** We reviewed the medical and electrophysiological records of consecutive patients with foot sensory symptoms referred to electromyography laboratory. Inclusion of patients was based on clinical findings suggestive of TTS. Among them, patients with any other possible causes of sensory symptoms or signs. Routine motor and sensory nerve conduction study (NCS) including medial plantar nerve (MPN) using surface electrodes were performed. **Result:** Twenty one patients (13 women, 8 men, 9 unilateral, 12 bilateral) were enrolled to have idiopathic TTS (total 31 feet). Tinel's sign was positive in 16 feet (51.6%) of TTS and four feet (10.5%) in control group. The statistically significant electrophysiological parameter was difference of sensory conduction velocity (SCV) between sural nerve and MPN. Amplitude of sensory nerve action potential and SCV of MPN were not different significantly between idiopathic TTS feet and controls. **Conclusion:** Bilateral development in idiopathic TTS was more common. Tinel's sign and difference of SCV between sural nerve and MPN may be helpful for the diagnosis of idiopathic TTS.

Key Words: Tarsal tunnel syndrome, Medial plantar nerve, Tinel's sign, Sural nerve, Sensory conduction velocity

Intreduction

The tarsal tunnel syndrome (TTS) is the most common form of entrapment neuropathy of the

Address for correspondence

Byoung Joon Kim, M.D. Department of Neurology, Samsung Medical Center, Sungkyunkwan University School of Medicine, Ilwon-Dong 50, Gangnam-Gu, Seoul, Korea, 135-710 Tel: +82-2-3410-3594 FAX: +82-2-3410-0052 E-mail : bjkim@smc.samsung.co.kr tibial nerve, and compression neuropathy of the posterior tibial nerve and its branches (medial or lateral plantar nerve) under the flexor retinaculum behind and below the medial malleolus of the ankle. No population-based study exists to determine the incidence or prevalence of TTS. The most common cause of TTS is idiopathic. The common symptoms of TTS are burning pain, numbness and paresthesia in the sole of the foot. The pain may worsen, or occur only after prolonged standing, walking, jogging, or running. The clinical features of TTS have been described in detail.¹⁻⁴ The electrophysiological methods used to measure distal motor latency and sensory conduction velocities in the plantar nerves and the results of surgical release in TTS vary considerably throughout the literature. In this study, we retrospectively reviewed clinical and electrophysiological features in clinically suspected idiopathic TTS patients.

Metheds

Patients

We retrospectively reviewed the medical and electrophysiological records of patients who had referred to electromyography laboratory due to foot sensory symptoms between 1995 and 2004. We selected 21 patients with clinically suggestive of idiopathic TTS. Case inclusion criteria were based on clinical history and symptoms suggesting TTS. They included any kind of paresthesia or pain in all or part of the foot supplied by the plantar nerves. These symptoms may be triggered or increased by prolonged walking and standing or at night, and rarely radiated to the calf. Symptoms may be relieved by rest and removal of shoes. Possible physical signs included Tinel's sign (elicited by percussion just proximal to upper edge of tarsal tunnel behind medial malleolus). sensory loss over plantar nerve territory and weakness, hypotrophy or contractures of the plantar foot muscles. Patients with any possible causes of sensory symptoms on the foot, such as diabetes, rheumatoid arthritis, gout, hypothyroidism, back pain and lower lumbosacral herniated intervertebral disc, history of ankle or foot trauma, were excluded based on medical history, physical examination, routine blood test and electromyography (EMG). Also, patients were excluded if the nerve conduction study showed peripheral neuropathy inconsistent with TTS. Body mass index (BMI), which is a good general indicator of body fat content, was calculated as weight/height² (kg/m²). Control data were obtained from 19 age-matched people with no sensory symptoms or signs.

Electrophysiological method

Motor conduction velocity (MCV) of tibial nerve was performed, stimulating the nerve supramaximally at the popliteal fossa and above the flexor retinaculum. Recording surface electrodes (Ag/AgCl) were placed on the motor point of the abductor hallucis muscle for the medial plantar nerve (MPN). Distal motor latency (DML) was determined at a distance of 10 cm between stimulating (above the flexor retinaculum) and recording points. Amplitude of compound muscle action potential (CMAPs) was calculated peak to peak. Maximum MCV was measured from the popliteal fossa to the medial malleolus. Orthodromic sensory conduction velocity (SCV) was obtained stimulating the big toe with ring electrodes for MPN (Fig. 1). Recording surface electrodes were placed above the flexor retinaculum. Latency was calculated from the start of the electrical artifact to the first positive peak of the nerve potential. Amplitude of sensory nerve action potential (SNAP) was measured peak to peak. SNAP was considered absent when no constant potential was averaged and distinguished from noise after 80~100 stimuli in two successive trials. The SCV of sural nerve was measured antidromically from calf to lateral malleolus. The foot skin temperature was measured at the start of the assessment. and if lower than 30°C was warmed using warm water.

The electrophysiological values of each subject

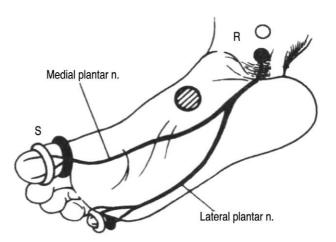

Figure 1. Position of the stimulating and recording electrode for sensory nerve conduction of the plantar nerve.

were considered abnormal if they were 2 SD below or above the mean of age-matched controls. And it was considered abnormal if it was 8 m/sec slower than the asymptomatic MPN and/or the distal SCV of the sural nerve of the same side.⁵

Statistical analysis for differences in clinical and electrophysiological data between TTS patients and the control group was performed with Chi-square test or Mann-Whitney U test.

Needle EMG of the intrinsic foot muscles innervated by the plantar nerves was not performed.

Results

Twenty one patients, 13 women and 8 men, were enrolled to have idiopathic TTS. Nine unilateral and 12 bilateral idiopathic TTS (total 31 feet) were included. Two feet were excluded due to incomplete nerve conduction study. Mean age of patients with bilateral idiopathic TTS (52 ± 11.1) years) was significantly older than unilateral (44 ± 8.8 years)(p=0.012). Among idiopathic TTS feet, Tinel's sign was positive in 16 feet (51.6%). Four feet in control group were positive for Tinel's sign (10.5%). BMI and low-density lipoprotein (LDL) were not significantly different between idiopathic TTS and control group. Control group was consisted of 19 patients (9 men, 10 women; mean age, 50 ± 9 years, total 38 feet). Demo graphic and clinical features were showed in Table 1.

Electrophysiological findings

SNAP of MPN was absent in 4 feet (12.9%). All control group provoked sensory action potential of MPN. The NCS findings of MPN and difference of SCV between sural nerve and MPN are shown in Fig. 2. SCV of MPN was reduced in 5 feet (16.1%) and amplitude of SNAP of MPN was reduced in 4 feet (12.9%). Amplitude of CMAP of MPN was reduced in 8 feet (25.8%), while DML was delayed in 1 foot (3.2%) and MCV was reduced in 2 feet (6.5%). Among clinically idiopathic TTS. the number of foot showing difference of SCV of more than 8 m/s between MPN and sural nerve was 11 (35.5%) and between symptomatic MPN and asymptomatic MPN was 1 (12.5%). In comparison between idiopathic TTS and control group, findings showing statistical significance were difference of SCV between sural nerve and MPN (p=0.04)(Table 2).

Discussion

The incidence of TTS in the EMG laboratories is 0.4~0.5% of all EMG examinations.^{5,6} Idiopathic cases are the most frequent and women are more often affected than man, although the gender difference is not as marked as in CTS. Generally, unilateral idiopathic TTS is more common than bilateral. TTS may be determined by the direct or indirect consequences of ankle trauma, intraneural ganglion, synovial sarcoma, benign and malignant tibial nerve neoplasm, retinaculum

Table 1. Demographic and clinica	l findings of patients v	with idiopathic tarsal	tunnel syndrome and	control group
----------------------------------	--------------------------	------------------------	---------------------	---------------

	Idiopathic TTS feet (n=31 feet)	Control group (n=38 feet)
Age (year)	50 ± 11.0	50 ± 9.0
BMI (kg/m ²)*	22.6±2.06 (n=18)	22.5±2.67 (n=22)
LDL (mg/dL)	124 ±48.9 (n=10)	117 ±15.5 (n=8)
Tinel's sign (p<0.001) [†]	16 (51.6%)	4 (10.5%)
	Idiopathic TTS patients (n=21)	
Site of symptoms	Unilateral (n=9)	Bilateral (n=12)
Age (year)(p=0.021)*	44 ± 8.8	52 ± 11.1
Duration of symptoms (months)	16±27.3	25 ± 30.2

* BMI, body mass index = weight/height² (kg/m²)

[†] Chi square test

* Mann-Whitney U test

특발성 발목터널 증후군에서 내측 발바닥 신경의 전기 생리학적 검사

fibrosis, muscle anomalies, tendon sheath or synovial cyst, external compression by a cast, skiboots or high-heeled shoes and by foot abnormalities (pes planus, cavus or rectus). TTS has also been reported in rheumatoid arthritis, diabetes, hypothyroidism, acromegaly, progressive systemic sclerosis, hyperlipidemia, chronic thrombophlebitis, chronic venous stasis and some sports.^{1,7-9} In our study, idiopathic TTS is more common in women, but, bilateral idiopathic TTS

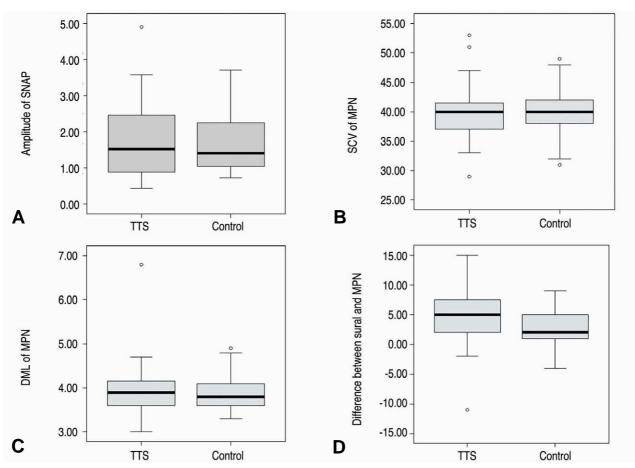

Figure 2. Amplitude of sensory nerve action potential (A), sensory conduction velocity (B) and distal motor latency (C) of medial plantar nerve and difference of conduction velocity between sural nerve and medial plantar nerve (D) in TTS feet and control group.

Table 2. Electrophysiological	findings in feet v	with idiopathic TTS :	and in a control group

	TTS (n=31 feet)	Control (n=38 feet)	p-value
Medial plantar nerve			
SCV (m/sec)	39.8 ± 5.2	39.8 <u>+</u> 3.8	NS
Amplitude of SNAP (μN)	1.7 ± 1.1	1.7 ± 0.8	NS
DML (ms)	3.9 ± 0.6	3.9 <u>+</u> 0.4	NS
MCV (m/sec)	48.2 ± 3.7	49.4 <u>+</u> 3.3	NS
Sural nerve			
SCV (m/sec)	44.2 ± 3.0	42.7 ± 1.8	NS
Amplitude of SNAP (μN)	20.9 ± 9.0	21.4 ± 7.0	NS
Difference of SCV between sural and MPN (m/sec) [†]	4.6 ± 4.9	2.9 <u>+</u> 3.3	0.04
Difference of SCV between symptomatic and asymptomatic MPN (m/sec)	3.16±4.87 (n=8)	0.94 ±0.911 (n=19)	NS

SCV, sensory conduction velocity: SNAP, sensory nerve action potential; DML, distal motor latency; MCV, motor conduction velocity; MPN, medial plantar nerve; NS, non significant

[†] Mann-Whitney U test

is more common than unilateral. Bilateral idiopathic TTS patient is significantly older than unilateral idiopathic TTS patients. We thought that idiopathic TTS may be associated with aging process. And so, unilateral idiopathic TTS may be developed to bilateral TTS over time. Hyperc holesterolemia and BMI were associated to other entrapment neuropathy, such as idiopathic carpal tunnel syndrome.^{10,11} But in idiopathic TTS. BMI and LDL were not risk factor. The report in the literature about the sensitivity of Tinel's sign was variable. However, Tinel's sign is not pathognomic of nerve entrapment syndromes, and can also be elicited in the normal population and in patients with polyneuropathy.^{12,13} Our study showed that Tinel's sign was more predominant in TTS patients than in control group. This signs may be helpful to diagnosis of TTS.

No international guidelines for clinical and electrophysiological diagnosis criteria have yet been published.¹⁴ The pathophysiology of TTS may be similar to that of CTS and indeed a relationship has been demonstrated between idiopathic CTS and idiopathic TTS.¹⁵ Like CTS, in which a recent review of the literature showed that comparative tests of the median/ulnar nerves following stimulation of the ring finger had the highest sensitivity and the second highest specificity,¹⁶ comparative tests (digit-malleolus tibial and distal sural SCVs) emerge as the most sensitive electrophysiological tests in TTS. Mondeli et al.⁵ found to be able to increase the diagnostic sensitivity to 91% by comparing the NCV from the unaffected side MPN or distal sural nerve: more than 8 m/sec difference was considered abnormal. EMG of the intrinsic muscles of the foot sole may be useless in TTS. In fact, electromyographic signs of denervation activity at rest have been observed in normal feet.¹⁷ Great diagnostic caution is needed if tibial SAP is found to be absent in subjects over 65 years and SAP of the contralateral unaffected nerve has not been checked. because SAP of the plantar nerves may be undetectable in healthy, clinically normal, elderly subjects.^{18,19} A possible explanation of widely debated incidence of TTS is that electrophysiological evaluation of suspected TTS is not simple due to various technical difficulties. In this research, differences of SCV and amplitude between symptomatic and asymptomatic MPN is not helpful for the diagnosis of idiopathic TTS. But differences of SCV between sural and MPN was statistically significant, and so may helpful for the electrophysiological diagnosis of idiopathic TTS. The reason for non-significant difference of SCV of MPN between idiopathic TTS and control group may be due that asymptomatic foot may be subclinical TTS or aging effect to MPN. Response of MPN is reduced in older age than in younger age.²⁰⁻²²

Due to retrospective character of our study, there were several limitations. First, only medial plantar nerve was included because lateral plantar nerve conduction study was not performed. Second, imaging studies of foot to identify cause of TTS were not performed, and so other possible cause for TTS was not completely excluded. Third, previous report of plantar nerve conduction study showed variable range of normal for each age decade.²² But our study included control group of a relatively wide age range. Fourth, while pervious study used SCV of distal sural nerve in comparing NCV, our study used SCV, was measured from calf to lateral malleolus.

In conclusion, some observations drawn from our study using surface electrode are as follows. First, idiopathic TTS may be associated to aging process. Second, Tinel's sign is helpful for diagnosis of idiopathic TTS. Third, in the electrophysiological evaluation of idiopathic TTS, difference of SCV between sural nerve and MPN must be included.

REFERENCES

- Mahn KT, Rock JJ, Hillstrom HJ. Tarsal tunnel syndrome. A retrospective study. J Am Podiatr Med Assoc 1996; 86:81-91.
- Goodgold J, Kopell HP, Spielholz NI. The tarsal tunnel syndrome: objective diagnostic criteria. N Eng J Med 1965;273:742-745.
- Edwards WG, Lincoln CR, Bassett FH, Goldner JL. The tarsal tunnel syndrome: diagnosis and treatment. J Am Med Assoc 1969;207:716-720.
- Mann RA. Tarsal tunnel syndrome. Othop Clin North Am 1974;5:109-115.

특발성 발목터널 증후군에서 내측 발바닥 신경의 전기 생리학적 검사

- Mondelli M, Giannini F, Reale F. Clinical and electrophysiological findings and follow-up in tarsal tunnel syndrome. *Electroencephalogr Clin Neurophysiol* 1998; 109:418-425.
- Oh SJ, Sarala PK, Kuba T, Elmore RS. Tarsal tunnel syndrome: electrophysiological study. *Ann Neurol* 1979; 5:327-330.
- Ferraresi S, Leidi P, Leidi M, Ubiali E, Bortolotti G, Cassinari V. Tarsal tunnel syndrome. Report of a case and review of clinical and surgical aspects. *Ital J Neurol Sci* 1992;13:47-51.
- Jackson DL, Haglund B. Tarsal tunnel in athletes. Case reports and literature review. Am J Sports Med 1991; 19:61-65.
- Lorei MP, Hershman EB. Peripheral nerve injuries in athletes. *Sports Med* 1993;16:130-147.
- Nakamichi K, Tachibana S. Hypercholesterolemia as a risk factor for idiopathic carpal tunnel syndrome. *Muscle Nerve* 2005;32:364-367.
- 11. Moghtaderi A, Izadi S, Sharafadinzadeh N. An evaluation of gender, body mass index, wrist circumference and wrist ratio as independent risk factors for carpal tunnel syndrome. *Acta Neurol Scand* 2005;112:375-379.
- de Kroma MCTF, Knipschild PG, Kester ADM, Spaans F. Efficacy of provocative tests for diagnosis of carpal tunnel syndrome. *Lancet* 1990;335:393-395.
- Jabre J, Dillard JW, Salzsieder BT, Guidos AR, Guidos PT. The use of multiple Tinel's sign in the identification of patients with peripheral neuropathy. *Electromyogr Clin Neurophysiol* 1995;35:131-136.
- 14. Bilbao A, Wilcox MS. Tarsal tunnel revisited. Muscle

Nerve 1995;18:791.

- Mondelli M, Cioni R. Electrophysiological evidence of a relationship between idiopathic carpal and tarsal tunnel syndromes. *Neurophysiol Clin* 1998;28:391-397.
- 16. American Association of Electrodiagnostic Medicine, American Academy of Neurology, and American Academy of Physical Medicine and Rehabilitation. Practice parameters for electrodiagnostic studies in carpal tunnel syndrome: summary statement. *Muscle Nerve* 2002;25:918-922.
- Fack B, Alaranta H. Short report: fibrillation potentials, positive sharp waves and fasciculation in the intrinsic muscles of the foot in healthy subjects. *J Neurol Neursug Psychiatry* 1983;45:681-683.
- Guiloff RJ, Sherratt RM. Sensory conduction in medial plantar nerve. J Neurol Neurosurg Psychiatry 1977; 40:1168-1181.
- Ponsford SN. Sensory nerve conduction in the medial and lateral plantar nerves. J Neurol Neurosurg Psychiatry 1988;51:188-191.
- 20. Antunes AC, Nobrega JA, Manzano GM. Nerve conduction study of the medial and lateral plantar nerves. *Electromyogr Clin Neurophysio* 2000;40:135-138.
- 21. Guiloff RJ, Sherratt RM. Sensory conduction in medical plantar nerve: normal values, clinical applications, and a comparison with the sural and upper limb sensory nerve action potentials in peripheral neuropathy. *J Neurol Neurosurg Psychiatry* 1977;40:1168-1181.
- 22. Ponsford SN. Sensory conduction in medial and lateral plantar nerves. *J Neurol Neurosurg Psychiatry* 1988; 51:188-191.